

العمر(تاريخ الميلاد) : 17-11-1961 المهنة : ربه منزل

رئيس
المجلس الطبي المتخصص

--

Name: صباح محمد محمد بدوي National ID: 26111172102004	

--	---

تقرير طبي

السيد
تحية طبية وبعد,,

إيماء للطلب المقدم من	بشأن تقرير طبي للمريض
بقسم:	رقم طبي:

نتشرف بان نوضح فيما يلي تقريراً عن حالته
--

تاريخ وساعة الدخول : -- --:-- yyyy-mm-dd	تاريخ وساعة الخروج : PM 01:17 05-07-2026
---	---

وبعد الكشف والفحوصات والمتابعة وجد انه
--

المریضة تعاني من ورم غير حميد بالثدي و تحتاج الي Zoledronic acid for bone protection during hormonal therapy
--

التاريخ : 05-07-2026	الوقت : -- --:--
	الطبيب المعالج : د/شيماء لاشين

جمهورية مصر العربية
بطاقة تحقيق الشخصية

صباح
محمد محمد بدوي
منشأة البكاري
الهرم - الجيزة

٢٠٠٤/١١/٢٦ ٢٦١١١٧٢١٠٢٠٠٤
HY7566531

٢٠٠٤/١١/٢٦ ٢٦١١١٧٢١٠٢٠٠٤

ربة منزل
أنش
مسلمة
متزوجة
حجاج ابراهيم جوهري
البطاقة سارية حتى ٢٠٢٥/٠٢/٢٦

٢٠١٩/٠٣

Patient Name : الأستاذ / صباح محمد محمد بدوي
Patient No. : 26111172102004
Path No. : 932/24
Sex : Female
Age : 62 Y
Referring Doc :
Request No. : 13002382
Request Date : 06/03/2024
Verification Date : 18/03/2024
Financial Category : أورام دار السلام - نفقة الدولة
Department : Out Patient
Registered by : Mrs. Mayada Hegazy

Pathology Report

Clinical Data:

Left breast cancer post NACT.

Nature of the specimen:

Left MRM specimen collected at 6/3/2024.

Gross Examination:

Left MRM measured 20x20x4 cm with covering skin ellipse measured 19x14 cm.

- Tumor extent : A greyish white firm mass .
- Size: 1x1x0.7 cm .
- Skin involvement: Nipple & areola were unremarkable grossly .
- Distance from margins: 5 cm away from deep margin.
- Lymph nodes number and size: 10 L.Ns up to 1.5x1.5 cm .

Microscopic examination:

- Histological type: Invasive duct carcinoma.
- Grade (differentiation+ nuclear pleomorphism + mitosis): G II(3+2+1).
- Acutal tumor cellularity : 15%.
- Ductal carcinoma in situ: Not detected.
- Skin involvement: Free nipple and areola.
- Lymph node involvement: Positive (5/10) .
- Resection Margins: Free deep margin .
- Histologic response to therapy: Pathologic partial response.

Diagnosis:

Left breast cancer post NACT , MRM specimen :

Invasive duct carcinoma grade II

-Acutal tumor cellularity :15%.

Verified by :

dr.esraa magdy

Printing Date : 24/03/2024 12:08:38

Page 1 of 2

Printing By : marwa mohamed youss

رنا فathy

Patient Name	: الأستاذ / صباح محمد محمد بدوي	Request No.	: 13002382
Patient No.	: 26111172102004	Request Date	: 06/03/2024
Path No.	: 932/24	Verification Date	: 18/03/2024
Sex	: Female	Financial Category	: اورام دار السلام - نفقة الدولة
Age	: 62 Y	Department	: Out Patient
Referring Doc :		Registered by	: Mrs.Mayada Hegazy

Pathology Report

- Free nipple and areola.
- Free deep margin .
- Lymph nodes:Positive (5/10) .
- Pathologic partial response .
- Stage : ypT1b , ypN2.
- RCB :3.288, RCB class III.

Dr.Rana Fathy
Dr.Esraa Magdy

Verified by :
dr.esraa magdy

Printing Date : 24/03/2024 12:08:38

Page 2 of 2

Printing By : ..marwa mohamed youss

CAP
Accredited

شرفة رقم (4) - الدور الأول - مبنى رقم (987) - كورنيش النيل - مصر القديمة - القاهرة - مصر
Room No. (4) - First Floor-Building No. 987- Nile Corniche - Misr El Qadema - Cairo, Egypt



Patient Name: Sabah Mohamed Mohamed Badawy	Date : 27/08/2023
Exam : C.T CHEST	Age : 61 Year(s)
Medical ID: 3241/2023	Pat. ID: 41341

**NON-CONTRAST MULTI-SLICE CT SCAN OF THE CHEST,
ABDOMEN & PELVIS REVEALED: -**

1. Chest:

- left breast retro areolar irregular soft tissue density mass lesion measuring 3 x 5.7 cm. associated with mild diffuse skin thickening.
- left axillary level I and II pathologically enlarged lymph nodes the largest measures 1.8 x 2.8 cm.
- Few bilateral scattered pulmonary nodules, the largest is noted at lateral segment of middle lung lobe measuring 5 mm.
- No pathological hilar or mediastinal lymph nodes.
- No evidence of pleural effusion, pleural thickening or masses seen.
- Average cardiac size. No pericardial effusion detected.
- Normal non-enhanced CT appearance of the thoracic aorta and the great vessels.
- Left thyroid lobe nodule measuring about 1.7 x 2 cm.

2. Abdomen and pelvis:

- The liver is average in size with homogenous CT texture. No definite focal lesions or biliary radicles dilatation on non-contrast basis.
- Normal size & parenchymal texture of the spleen with no focal lesions seen.
- No pathological abdominal or pelvic lymph nodes.
- Normal size, parenchymal thickness & density of both kidneys with no stones or back-pressure changes.
- Normal appearance of the pancreas and both supra-renals.
- Smooth filling of the urinary bladder with no filling defects or diverticular outpouching.
- Normal appearance of the other pelvic organs.
- No abdominal or pelvic masses or collections.

3. The scanned skeleton:

18/04/2024, 13:55

code:42 -- Name_A MDT form Harmal -- Name_E MDT form Harmal

ا ف ر كنه

Presidential Program for Women's Health
Ministry of Health and Populationالبرنامج الرئاسي لصحة المرأة
وزارة الصحة والسكان

MDT form

A-Patient ID:

1- Name : صباح محمد بدوي

Sex:

3- Medical number:

Female

83160004

Old Med :

Old Med :

3241-2023

2-ID number: 26111172102004

Patient Age : 62 Y



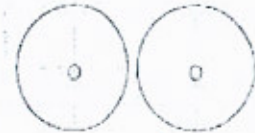

Family history	Family history -VE	Phone	Phone 01113553018	BMI	BMI	REASON OF MDT	REASON OF MDT First operative
marital status	Marital status	NRS Score	NRS Score	GROUP	GROUP B	Date of MDT	Date of MDT 16/04/2024
Co morbidity	Co morbidity DM	Menopausal status	Menopausal status	Initial STAGE	Initial STAGE		

Clinical data

Breast Imaging :
left retro areolar mass
another : axillary tail 21*14mmMets Workup :
CAP CT : free
bone scan free

BX IDC	ER 8/8	PR 8/8	Her 2 Neu 0	SISH	Ki67 15
BX COMMENT	ER COMMENT	PR COMMENT	Her 2 Neu COMMENT	SISH COMMENT	

T 4D	N 2	M 0
---------	--------	--------

Sonomammography
left retro areolar mass
another : axillary tail 21*14mm

PATIENT HISTORY

pt finished NACT AC+taxotere 11/2/2024
MRM:IDC GII
free nipple , areola , deep margins
LN +ve 5/10
partial pathological response

MDT OUTCOME & PLAN

MDT OUTCOME & PLAN

for 7 years AI,, Base line DEXA scan ,, PORT

SIGNATURE

MEDICAL ONCOLOGY	MEDICAL ONCOLOGY Dr. Shereen El-Sherpieny	RADIOLOGY	RADIOLOGY Dr. Shereen El-Sherpieny
SURGERY	SURGERY Dr. Shereen El-Sherpieny	PATHOLOGY	PATHOLOGY Dr. Shereen El-Sherpieny
Psychiatric	Psychiatric Dr. Shereen El-Sherpieny	Nutrition	Nutrition Dr. Shereen El-Sherpieny

MDT Form

[[DOCTYPE:MDT_FORM]]