



جوستاف روسي انترناشيونال - مصر (EPE) * طلب علاج أول مرة / متردد

إسم المريض ربيعاً : سحر محمد عبدالفتاح فضالي

العنوان : 32 مكررش

المحافظة : القاهرة

تاريخ تسجيل الإستمارة : 26-09-2026

رقم البطاقة : 26510310101784 رقم التليفون : 01554865738

العمر (تاريخ الميلاد) : 31-10-1965 المهنة : ربه منزل

الإقرار

أقر أنا الموقع أدناه أنني لا اتمتع بأي نظام علاج مثل:- التأمين الصحي-القوات المسلحة-الشرطة-الهيئات-المؤسسات أو أي نظام يتعارض مع نظام العلاج علي نفقة الدولة- وسوف اتحمل كافة نفقات العلاج في حالة ثبوت غير ذلك

الإحصائي الاجتماعي (.....) التوقيع: (.....)

المقرر بما فيه (.....) التوقيع: (.....)

التشخيص الإكلينيكي : سرطان بالثدي (مبادرة)

نتائج الأبحاث : (مرفق)

التشخيص النهائي : سرطان بالثدي (مبادرة)

خطة العلاج : أبحاث أورام مزيد من الأبحاث و الاشعات [7954] قسم العلاج : الاورام

التعليق على التشخيص :

تقرير اللجنة الثلاثية المتخصصة

الاسم : د/محمد كيلاني الوظيفة : التوقيع :
الاسم : د/ندى حسن الوظيفة : التوقيع :
الاسم : د/نرمين رمضان الوظيفة : التوقيع :

أطلعت اللجنة علي لائحة العلاج الخاصة بالمجالس وتلتزم جهة العلاج بلائحة المجالس الطبية. كما تقرر اللجنة بأن البيانات المدونة في هذا النموذج صحيحة.

تعتمد صحة البيانات المرفقة رئيس اللجنة ومدير المستشفى.

تعهد المستشفى أن لا يتم تنفيذ القرار إلا بعد مراجعة الملف الطبي للمريض وإعادة مناظرة المريض بالمستشفى قبل الصرف.

أعضاء اللجنة

..... /د. /..... /د. /..... /د.

قرار اللجنة

التشخيص النهائي :
خطة العلاج :
المستشفى : قسم :
جهة العلاج : نفقات :
ملاحظات :

ختم
شعار الجمهورية

مدير عام
مديرية الشؤون الصحية

رئيس
المجلس الطبي المتخصص

--

Name: سحر محمد عبدالفتاح فضال National ID: 26510310101784	

--	---

تقرير طبي

السيد
تحية طبية وبعد,,

إيماء للطلب المقدم من	بشأن تقرير طبي للمريض
بقسم:	رقم طبي:

نتشرف بان نوضح فيما يلي تقريرنا عن حالته
--

تاريخ وساعة الدخول : -- --:-- yyyy-mm-dd	تاريخ وساعة الخروج : PM 01:17 05-07-2026
---	---

وبعد الكشف والفحوصات والمتابعة وجد انه
--

المریضة تعاني من ورم غير حميد بالثدى و تحتاج الي Further investigations and imaging

التاريخ : 05-07-2026	الوقت : -- --:--
	الطبيب المعالج : د/شيماء لاشين

جمهورية مصر العربية
بطاقة تحقيق الشخصية

سبحر
محمد عبدالفتاح فضالى

٣٢ مكرش ١٦٢ - مشروع امريكى - بلوك ٢٨
حلوان - القاهرة

١٩٩٥/١

٢٦٥١٠٣١٠١٠١٧٨٤

IH0664425

د.م.م
مفكوك
مأمور



٢٠١٩/١٢ ٢٦٥١.٣١.١.١٧٨٤

ربة منزل



أنثى مسلمة متزوجة
مصطفى ابراهيم محمد شريف

البطاقة سارية حتى ٢٠٢٦/١٢/٢٥

١





Presidential Program for Women's Health
Ministry of Health and Population

البرنامج الرئاسي لصحة المرأة
وزارة الصحة والسكان



MDT form

A-Patient ID:

1- Name : سحر محمد عبدالقناح فضلي

Sex:

3- Medical number:

Female

83261641

Old Med :

Old Med :

539-2025

2-ID number: 26510310101784

Patient Age : 59 Y



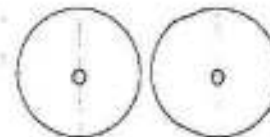

Family history

Family History
+ve

Phone

Phone

01554865738

BMI

BMI

REASON OF MDT

REASON OF MDT
POST OPERATIVE

marital status

Marital Status
married

NRS Score

NRS Score

GROUP

GROUP
A

Date of MDT

DATE OF MDT

2025-05-15

Co morbidity

Co Morbidity
dm,htn

Menopausal
status

Menopausal Status
menopausal

Initial STAGE

Initial STAGE

Clinical data

Breast Imaging :

lt-uoq 31x20 mm

Mets Workup :

cap:bulky uterus

BX IDC BX COMMENT: IDC GII	ER 8/8 ER COMMENT:	PR 8/8 PR COMMENT:	Her 2 Neu 1 Her 2 Neu COMMENT:	SISH SISH COMMENT:	Ki67 5
-------------------------------------	--------------------------	--------------------------	--------------------------------------	-----------------------	-----------

T 2	N 0	M 0
--------	--------	--------

Sonomammography

PATIENT HISTORY

cesm:lt breast BIRASD 6 pathologically proven malignant UOQ malignant mass lesion
LT BCS+SLNB: PT2 (3CM)free surgical margin
LN 0/7

MDT OUTCOME & PLAN

MDT OUTCOME & PLAN

ADJUVANT AI

PORT

ZOMETA/6MONTHS

SIGNATURE

MEDICAL ONCOLOGY	MEDICAL ONCOLOGY Signature: [Signature]	RADIOLOGY	RADIOLOGY Signature: [Signature]
SURGERY	SURGERY	PATHOLOGY	PATHOLOGY
Psychiatric	Psychiatric	Nutrition	Nutrition



Patient Name: Sahar Mohamed Abd Al Fattah Fadali	Date : 02/03/2025
Exam : C.T. ABDOMEN & PELVIS WITH CONTRAST	Age : 59 Year(s)
Medical ID: 539/2025	Pat. ID: 98129

POST CONTRAST MULTI-SLICE CT SCAN OF THE CHEST, ABDOMEN, AND PELVIS: -

Findings:

I Chest:-

- Left breast UOQ irregular enhancing lesion measuring about 5 X 3.1 cm.
- Few prominent left axillary lymph nodes largest measuring 1.6 x 0.9 cm.
- Clear both lung fields. No sizable pulmonary nodules, masses, areas of consolidation or cavitory lesions.
- No hilar or mediastinal lymph nodes.
- No evidence of pleural effusion, pleural thickening or masses seen.
- Normal cardiac size and shape with no gross abnormality of the cardiac chambers. No pericardial effusion detected.
- Normal CT appearance of the thoracic aorta and the great vessels.

II Abdomen & pelvis:

- The liver is enlarged with homogenous CT texture. No definite enhancing focal lesions or contour irregularities.
- No intra-hepatic or extra-hepatic biliary radicles dilatation.
- Patent homogeneously enhancing portal vein and its main branches as well as its main tributaries
- Normal size & parenchymal texture of the spleen with no focal lesions seen. Upper pole calcific focus likely old granuloma.
- Normal size, parenchymal thickness & density of both kidneys with no stones or back-pressure changes. Left renal simple cortical cyst.
- Normal appearance of the pancreas, aorta, I.V.C and both suprarenals.
- Smooth filling of the urinary bladder with no filling defects or diverticular outpouching.



Patient Name: Sahar Mohamed Abd Al Fattah Fadali	Date : 02/03/2025
Exam : C.T. ABDOMEN & PELVIS WITH CONTRAST	Age : 59 Year(s)
Medical ID: 539/2025	Pat. ID: 98129

- Bulky uterus with with retained endometrial secretions for local US assessment.
- Normal appearance of the other pelvic organs.
- No abdominal or pelvic masses or collections.

***Scanned skeleton:** no definite worrisome lytic or sclerotic focal lesions.

Opinion:

- Left breast UOQ irregular enhancing lesion with few prominent left axillary lymph nodes.
- Bulky uterus for sonographic assessment.
- No evidence of pulmonary or hepatic metastatic deposits.

Dr. Ali Saber, MSc.

Dr. Mohamed Mohsen, M.D.



nt Name : الأستاذ / سحر محمد عبد الفتاح فضالي	Request No. : 13007908
nt No. : 26510310101784	Request Date : 29/01/2025
No. : 392/25	Verification Date : 15/02/2025
: Female	Financial Category : مبادره - اورام دار السلام
: 60 Y	Department : Out Patient
reing Doc :	Registered by : Mrs.Mayada Hegazy

Pathology Report

cal Data:
breast mass.

ire of Specimen:
cut biopsy, collected at 28/1/2025.

ss Examination:
r grey white tissue cores measured up to 2 cm, totally submitted.
hnique:
ctions were prepared from the paraffin block, processed in Bench Mark ULTRA machine
ntana) and stained by rabbit monoclonal antibodies using ultra view HRP DAB as
mogen and hematoxylin as counter stain. The sections treated against:
clone (1E2), PR clone (SP1), Her2 clone (4B5), & Ki67 clone (30-9).

roscopic examination:
stological type: Invasive duct carcinoma.
ade (differentiation+ nuclear pleomorphism + mitosis): G II (3+2+1).
ngioinvasion: Positive.
uctal carcinoma in situ: Minimal, low grade .
icrocalcifications: Positive.
T (Positive control showed appropriate reactivity):
R: Strong nuclear reaction in 95% of tumor cells (score 8/8).
R: Strong nuclear reaction in 98% of tumor cells (score 8/8).
er2: Weak incomplete membrane reaction in >10% tumor cells (score 1+).
67: 5% nuclear reaction of tumor cells.

gnosis:
t breast mass, tru-cut biopsy:

Verified by :
dr.esraa magdy





Name : الاسم / اسم المريض	Request No. : 13007908
Ident No. : 26510310101784	Request Date : 29/01/2025
Path No. : 392/25	Verification Date : 15/02/2025
Sex : Female	Financial Category : المرام ذاتي التمويل - مريض
Age : 60 Y	Department : Out Patient
Referring Doc :	Registered by : Mrs. Mayada Hegazy

Pathology Report

Invasive duct carcinoma, Grade II.

IPT:

- ER: Positive (score 8/8).
- PR: Positive (score 8/8).
- Her2: Negative (score 1+).
- Ki67: Positive in 5% of tumor cells.

* Scoring system: "ER, PR"
 ASCO-CAP ER/PR Test Guideline Recommendations: proportion of cells staining (0, no staining; 1, >1%; 2, between 1% and 10%; 3, between 11% and 33%; 4, between 34% and 66% and 5, between 67%-100% of the cells staining). Intensity of positive tumor cells (0, none; 1, weak; 2, intermediate; and 3, strong). Total score from 0 to 8.

* Scoring system: "Her2"

Reference: ASCO-CAP Her2 Test Guideline Recommendations, 2013. IHC 0; as defined by no staining observed or membrane staining that is incomplete and is faint/barely perceptible and within < 10% of the invasive tumor cells. IHC 1+: as defined by incomplete membrane staining that is faint/barely perceptible and within < 10% of the invasive tumor cells. IHC 2+: based on circumferential membrane staining that is incomplete and/or weak/moderate and within < 10% of the invasive tumor cells or complete and circumferential membrane staining that is intense and within < 10% of the invasive tumor cells. IHC 3+: based on circumferential membrane staining that is incomplete, intense < 10% of tumor cells.

Patient Name : الأبتاده / سحر محمد عبد الفتاح فضالى	Request No. : 13009090
Patient No. : 26510310101784	Request Date : 23/04/2025
Path No. : 1447/25	Verification Date : 07/05/2025
Sex : Female	Financial Category : أورام نادر السلام - مبادره
Age : 60 Y	Department : Out Patient
Referring Doc :	Registered by : marwa mohamed youss

Pathology Report

Clinical Data: Left breast cancer, Up-Front.

Nature Specimen: Left breast conservative surgery and sentinel lymph node biopsy.

Gross Examination:

* Procedure: Left BCS

Fibrofatty tissue piece measured 12x6x5 cm with covering skin ellipse measured 5x3 cm.

* Tumor extent: A firm greyish white mass.

* Size: 3x2x1.5 cm.

* Distance from margins: 1.5 cm away from lateral, medial and inferior margins, 2 cm from superior margin and 2.5 deep margin.

* Sentinel lymph nodes: Fibrofatty tissue piece measured 4x3 cm, entangling 7 nodules, up to 1x1 cm.

* Retro areolar disc: Fibrofatty tissue piece measured 3x2 cm, with rubbery grey white cut section.

* Frozen sections results:

- Free surgical resection margins.

- Free retro areolar disc.

- Free sentinel lymph nodes (0/7).

* Designation:

1: Medial margin.

2: Lateral margin.

3: Superior margin.

4: Inferior margin.

5: Deep margin.

6: Retro areolar disc.

7: Sentinel lymph nodes.

8-10: Mass.

Dissected by: Dr. Heba Hassan.

Verified by :

Dr.Toka Medhat





Patient Name	: الأستاذ / ماهر محمد عبد الفتاح فضالي	Request No.	: 13009090
Patient No.	: 26510310101784	Request Date	: 23/04/2025
Path No.	: 1447/25	Verification Date	: 07/05/2025
Sex	: Female	Financial Category	: أورام دار السلام - ميلد
Age	: 60 Y	Department	: Out Patient
Referring Doc :		Registered by	: marwa mohamed youss

Pathology Report

Microscopic Examination:

- * Histological type: Invasive duct carcinoma.
- * Grade (differentiation+ nuclear pleomorphism+ mitosis): Grade II (3+2+1).
- * Ductal carcinoma in situ: High grade DCIS (comedo and solid pattern).
- * Perineural invasion: Positive.
- * Angioinvasion: Not detected.
- * Retro areolar disc: Free retro areolar disc.
- * Resection margins: Free surgical resection margins.
- * Microcalcifications: Not detected.
- * Sentinel lymph nodes: Free sentinel lymph nodes in (0/7).

Diagnosis:

Left BCS and SLNs biopsy, Up-front:

Invasive duct carcinoma, grade II, with high grade DCIS (comedo and solid pattern) and perineural invasion.

- Free surgical resection margins.
- Free retro areolar disc.
- Free sentinel lymph nodes in (0/7).
- Stage: pT2, pN0.

Signature

Dr. Walaa Ghoniem

Dr. Yasmine Essam

Verified by :

Dr.Toka Medhat



Patient ID: 79833	Patient Name English: Sahar Mohamed Abd Alfattah Fadali
Age: ٥٩ سنة, ٢ شهر	2025/03/26 12:05:18 PM : Report Date

Women's Health Outreach Program

Contrast Enhanced Digital Mammography

Clinical summary: A 59 –year- old lady with left pathologically proven IDC, Grade II.

Technique

- MLO and CC views (low energy & recombined post contrast)
- Targeted High resolution ultrasound

Detailed Findings:

- **Density:** ACR B
- **Background Uptake:** Minimal

Left breast

- **Low energy (non-contrast images) show:** UOQ, middle third, irregular speculated high density mass lesion with marked surrounding distortion with no suspicious calcifications.
- **Recombined (post contrast) images show:**
 - UOQ corresponding heterogeneous mass enhancement measuring 3.3 x 2.7 x 3.3 cm seen 5.4 cm from nipple, 5 mm deep to the skin.
 - Associated faint linear posterior non-mass enhancement is noted measuring 3.2 cm in maximum dimension. By **targeted US** it is seen corresponding to a posterior large spicule. The overall pathological area measured 6.5 cm seen 5 cm from nipple.
- Normal skin/subcutaneous tissue.
- Non-specific axillary LNs.

Right breast

- **Low energy (non-contrast images) show:** UOQ non-specific intramammary LN. No asymmetry, distortion or suspicious calcifications.
- **Recombined (post contrast) images show:** no pathological mass or non-mass enhancement.
- Normal skin/subcutaneous tissue and nipple/areolar complex.
- Non-specific axillary LNs.

Impression:

- Left breast (BIRADS 6): Pathologically proven malignant UOQ malignant mass lesion as described.
- Right breast (BIRADS 2: benign findings): Non-specific UOQ intra-mammary lymph node.

*Much Obligated,
Dr. Amal Hegazi, M.Sc.
Dr. Sherihan Fekrey, MD.*