www.tntextbooks.in

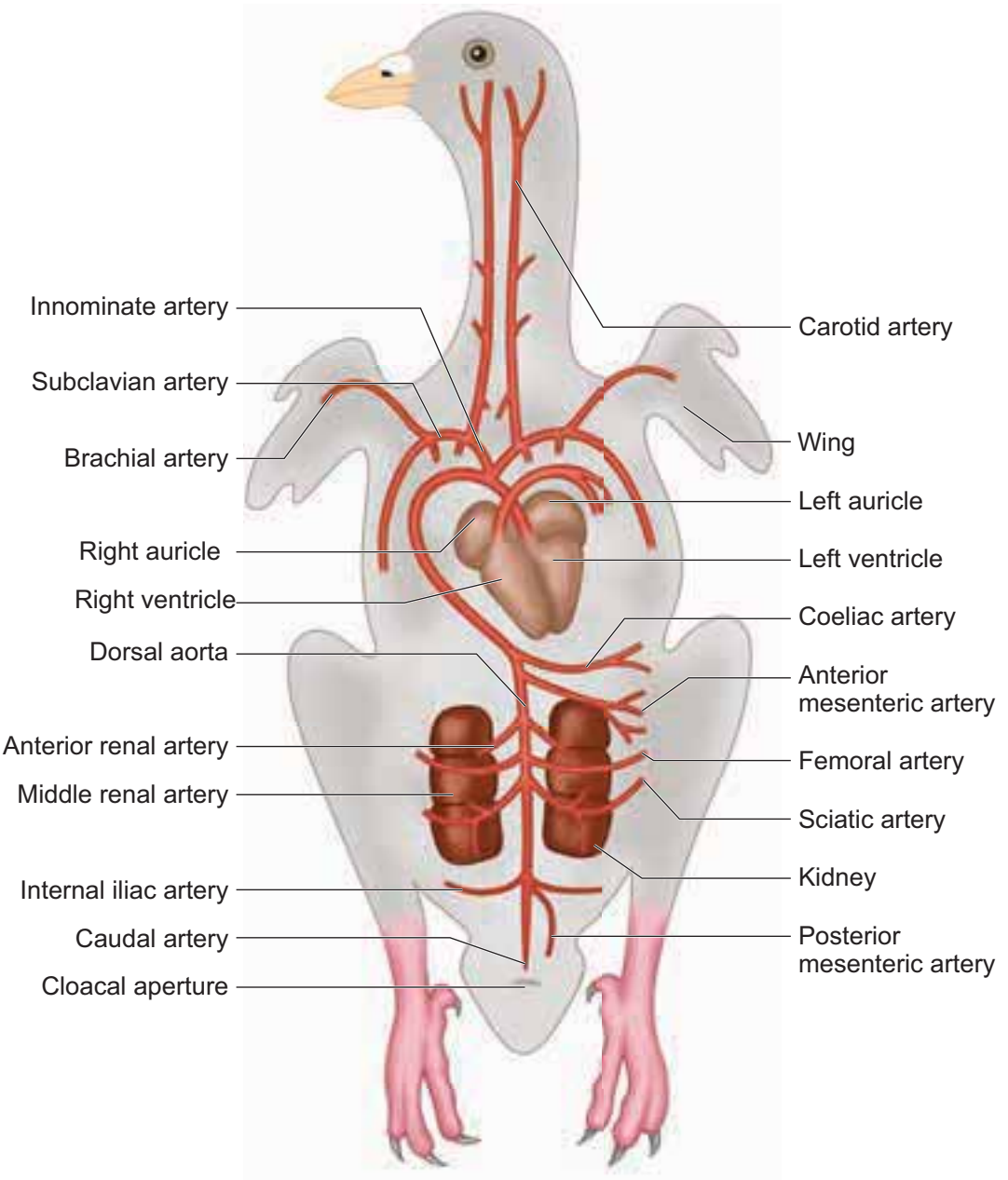


Figure 4.32 Pigeon. Arterial System

renal artery to the middle lobe of the kidney and a **posterior renal artery** to the posterior lobe; the unpaired posterior **mesenteric artery** supplies blood to the rectum and the cloaca; the paired **internal iliac arteries** to the pelvis and the **caudal artery** which is the terminal portion of the dorsal aorta extends to the tail (Figure 4.31).

The venous system

The **precaval vein** of each side is formed by the union of the **jugular vein** from the head, the **brachial vein** from the arm, and the **pectoral vein** from the pectoral muscles. The jugular vein of the two sides are connected in front by a transverse vessel. The **postcaval vein** is formed by the union of the two **iliac veins** in front of the kidney. Each iliac vein is in turn formed by the union of the **femoral vein** from the leg, an **efferent renal vein** from the kidney, and the renal-portal vein from the posterior regions. The hepatic-portal circulation is present and the blood from