<vqa> What imaging modality was used to take this image?



Ct with gi and iv contrast.



<vqa> What does the peripheral zone show?



Mild fatty change of liver cells.



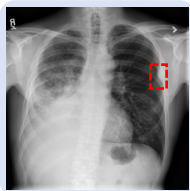

<identify> The disease in {80, 30,87,41} is:



Nodule.



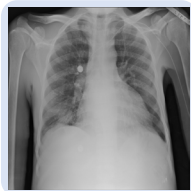

<refer> Help me find the location of disease Pneumonia.



{26,55,36,64}



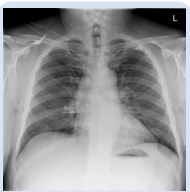

<report> Give me a report.



Heart size is normal. Tortuous aorta including mildly ectatic appearing ascending aorta. No pneumothorax.



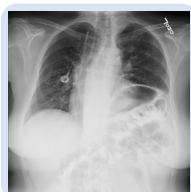

<discover> Is there any disease in the medical image?



Atelectasis.