



<vqa> What are positively charged, thus allowing the compaction of the negatively charged DNA?



The histone subunits.

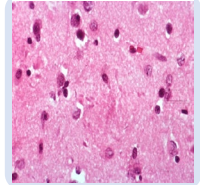

<vqa> Does astrocytoma show neural tangle?



No.

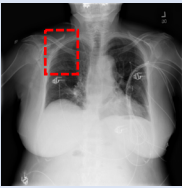

<identify> What disease is in {24,17,42,38}?



Effusion.

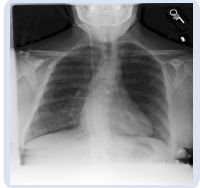

<refer> Give me the location of the disease Lung Opacity.



{7,6,50,54}

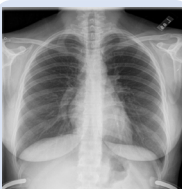

<report> Generate a report.



The heart size is normal. The mediastinum is unremarkable. The lungs are clear. No acute disease.

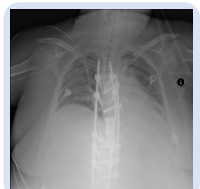

<discover> Make a clinical diagnosis based on the image.



Infiltration.