

In vivo

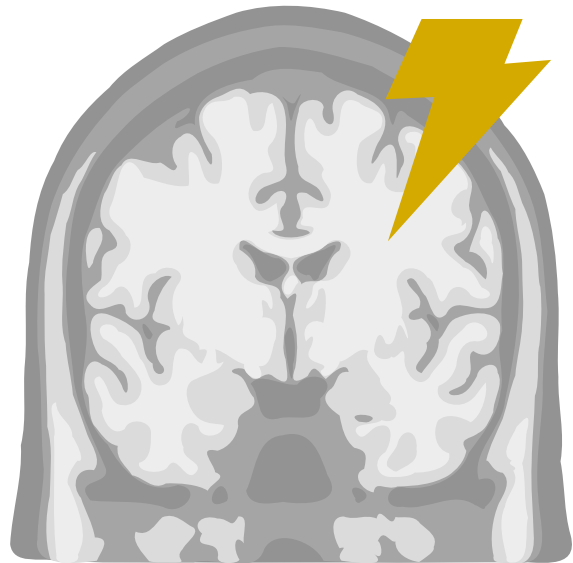

Induced lesion,
ischemic stroke

In vivo

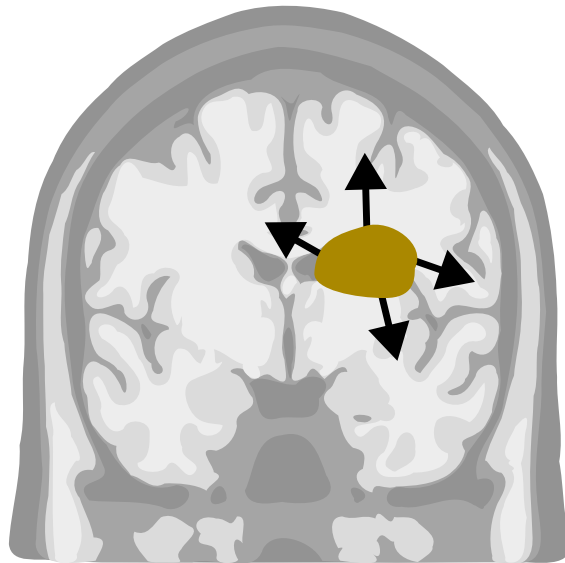

Damaged region
grows over time

Post-mortem

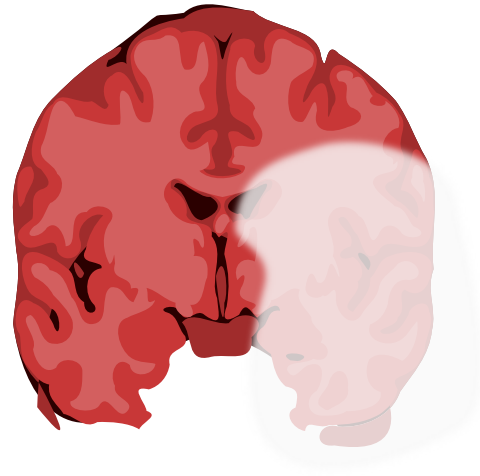

TTC stain
(Symptoms)

Retrospective

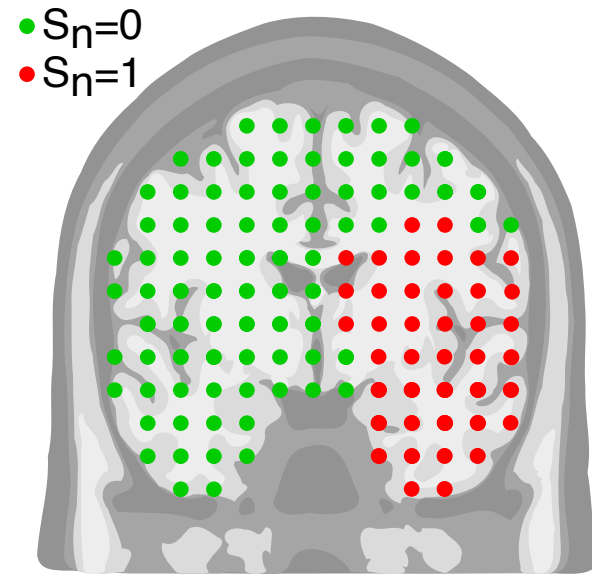

Dipole labeling based
on observed symptoms