

Apollo Multispeciality Hospital

Department of Dermatology & Pathology

LABORATORY REPORT

Patient Name:	Ramesh Yadav	Patient ID:	PT459575
Age/Gender:	35 / Female	Report Date:	21-01-2026
Referring Doctor:	Dr. Sanjay Mehta	Sample Date:	17-01-2026
Diagnosis:	Atopic Dermatitis (Eczema)	ICD Code:	L20.9

CLINICAL IMAGE



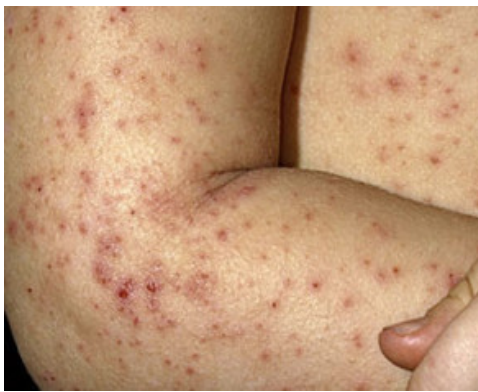

TESTS PERFORMED

- Clinical examination: **Findings noted**
- Patch testing: **Abnormal**
- Skin prick test: **Findings noted**
- Blood IgE levels: **Consistent with diagnosis**

HISTOPATHOLOGY OBSERVATIONS

Clinical examination reveals characteristics consistent with Atopic Dermatitis (Eczema).

Observed Symptoms: Dry, scaly skin, Intense itching, Red to brownish patches, Small raised bumps

CONCLUSION

Based on clinical presentation and laboratory findings, the patient is diagnosed with **Atopic Dermatitis (Eczema) (L20.9)**. Severity assessment: **Mild to Moderate**.

Pathologist's Signature

Report generated on: 21-01-2026 17:23