

AIIMS Regional Center

Department of Dermatology & Pathology

LABORATORY REPORT

Patient Name:	Vikram Singh	Patient ID:	PT800305
Age/Gender:	46 / Male	Report Date:	21-01-2026
Referring Doctor:	Dr. Kavitha Krishnan	Sample Date:	16-01-2026
Diagnosis:	Seborrheic Dermatitis	ICD Code:	L21.9

CLINICAL IMAGE



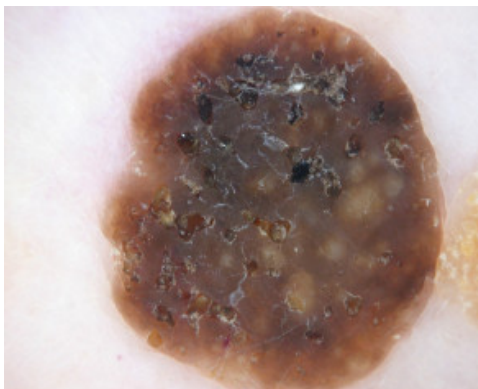

TESTS PERFORMED

- Clinical examination: **Abnormal**
- Skin scraping for fungal culture: **Positive**
- Biopsy if unclear: **Abnormal**

HISTOPATHOLOGY OBSERVATIONS

Clinical examination reveals characteristics consistent with Seborrheic Dermatitis.

Observed Symptoms: Flaky white or yellow scales, Red skin, Itching, Greasy or oily areas

CONCLUSION

Based on clinical presentation and laboratory findings, the patient is diagnosed with **Seborrheic Dermatitis (L21.9)**. Severity assessment: **Mild**.

Pathologist's Signature

Report generated on: 21-01-2026 17:23