

Fortis Healthcare Center

Department of Dermatology & Pathology

LABORATORY REPORT

Patient Name:	Rajesh Kumar	Patient ID:	PT391582
Age/Gender:	54 / Female	Report Date:	21-01-2026
Referring Doctor:	Dr. Sanjay Mehta	Sample Date:	16-01-2026
Diagnosis:	Malignant Melanoma	ICD Code:	C43.9

CLINICAL IMAGE



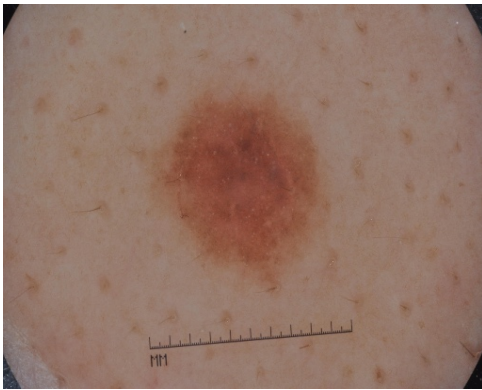

TESTS PERFORMED

- Skin biopsy: **Abnormal**
- Sentinel lymph node biopsy: **Findings noted**
- CT scan: **Consistent with diagnosis**
- PET scan: **Consistent with diagnosis**
- Blood LDH: **Positive**

HISTOPATHOLOGY OBSERVATIONS

Clinical examination reveals characteristics consistent with Malignant Melanoma.

Observed Symptoms: Asymmetric mole, Irregular borders, Color variation, Diameter > 6mm, Evolving shape

CONCLUSION

Based on clinical presentation and laboratory findings, the patient is diagnosed with **Malignant Melanoma (C43.9)**. Severity assessment: **High - URGENT**.

Pathologist's Signature

Report generated on: 21-01-2026 17:23