

Fortis Healthcare Center

Department of Dermatology & Pathology

LABORATORY REPORT

Patient Name:	Prakash Rao	Patient ID:	PT293764
Age/Gender:	40 / Female	Report Date:	21-01-2026
Referring Doctor:	Dr. Kavitha Krishnan	Sample Date:	16-01-2026
Diagnosis:	Basal Cell Carcinoma	ICD Code:	C44.91

CLINICAL IMAGE



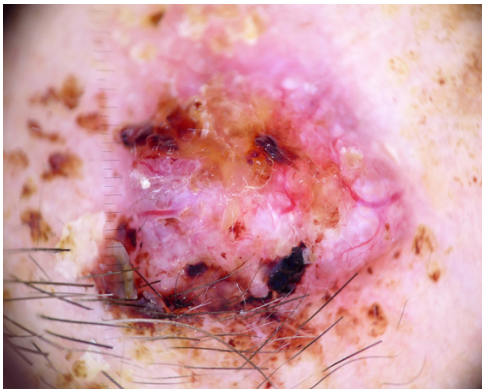

TESTS PERFORMED

1. Skin biopsy: **Consistent with diagnosis**
2. Dermoscopy: **Positive**
3. Histopathological examination: **Findings noted**

HISTOPATHOLOGY OBSERVATIONS

Clinical examination reveals characteristics consistent with Basal Cell Carcinoma.

Observed Symptoms: Pearly or waxy bump, Flat, flesh-colored lesion, Bleeding or scabbing sore

CONCLUSION

Based on clinical presentation and laboratory findings, the patient is diagnosed with **Basal Cell Carcinoma (C44.91)**. Severity assessment: **Moderate**.

Pathologist's Signature

Report generated on: 21-01-2026 17:23