



Please review the chest X-ray image and create a report that assesses any abnormalities, including potential signs of old empyema, fractures, or other abnormalities in the thoracic cavity.

Ground truth

Large right-sided pleural effusion ✓ with associated atelectasis. ✓ Cardiomegaly with pulmonary edema. ✓



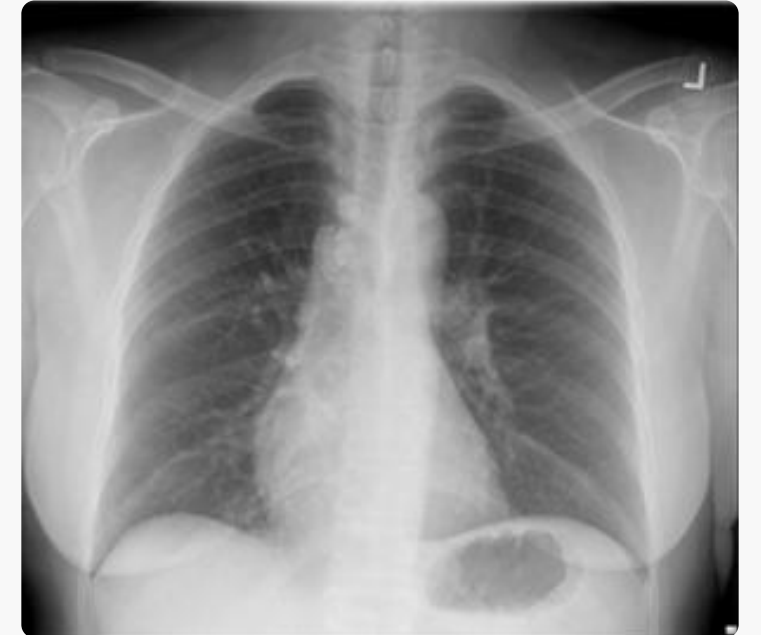

Llava-Med 🦙

Normal chest X-ray. Clear lungs. Heart size normal. 👎

MMedPO 🐳

Right pleural effusion identified. ✓ Some pulmonary vascular congestion. ✓

CaMedPO 🩺

Large right-sided pleural effusion ✓ with associated atelectasis ✓ Cardiomegaly with pulmonary edema. ✓

