



Please review the chest X-ray image and create a report that assesses any abnormalities, including potential signs of old empyema, fractures, or other abnormalities in the thoracic cavity.

Ground truth

Multiple pulmonary nodules, ✓ largest in right upper lobe measuring 2.3cm. ✓ No consolidation. ✓ Heart size normal.



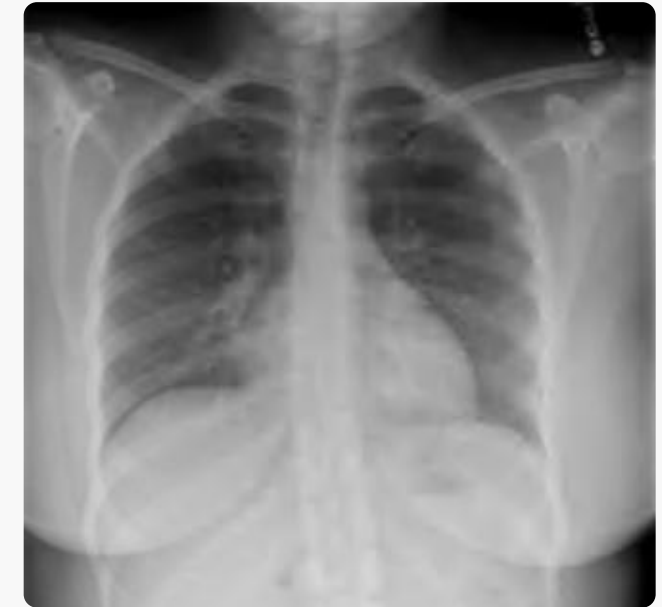

Llava-Med 🦙

Clear lungs. No nodules or masses identified. Normal chest X-ray. 🚫

MMedPO 🐳

Some pulmonary nodules noted. ⚠️ Largest approximately 2cm. 🚫



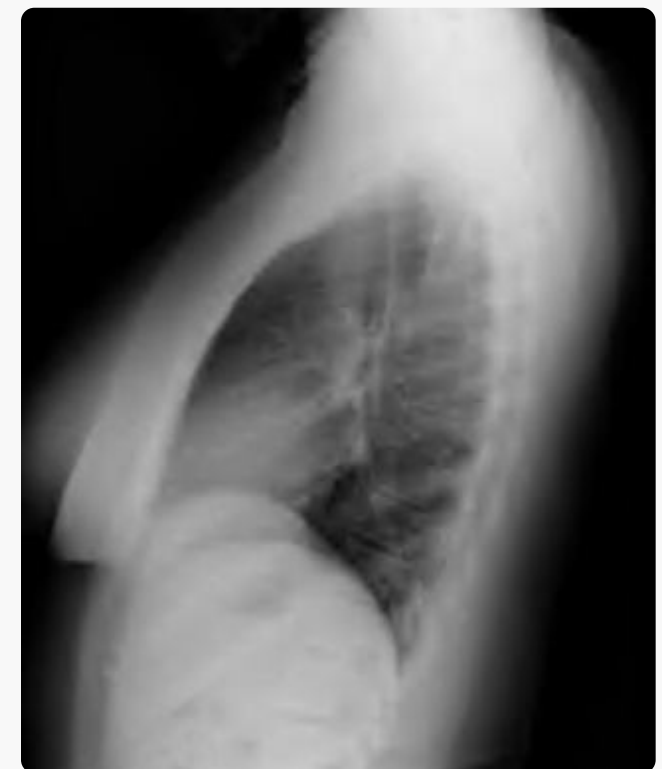

CaMedPO 🩺

Multiple pulmonary nodules, ✓ largest in right upper lobe measuring 2.3cm. ✓ No consolidation. ✓ Heart size normal.