

Brain Tumor Detection Report

Patient Name: ali

Age: 8

Gender: Male

Tumor Type: Meningioma

Confidence: 91.86%

Date: 2026-02-13 11:41



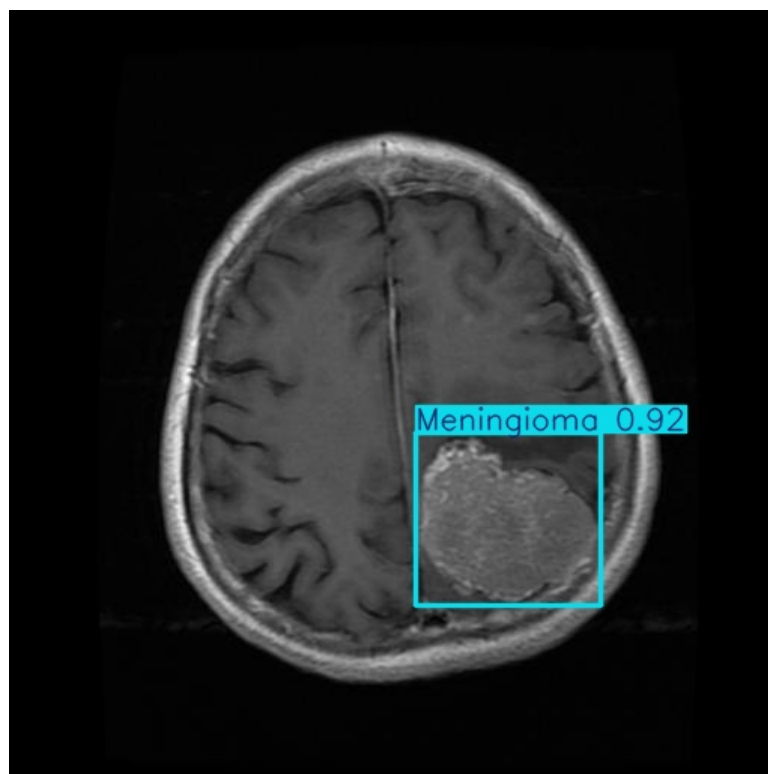

Doctor Recommendation: Immediate neurologist consultation advised.