Consulta (texto):

"CT scan of chest. (B) The mediastinal window showing an enlarged mediastinum (red arrow), some pleural effusion (blue arrow), and pericardial effusion (yellow arrow)."

#1 $\cos=0.54$ ✓



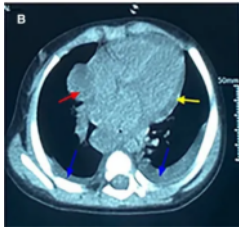

#2 $\cos=0.47$



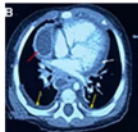

#3 $\cos=0.44$



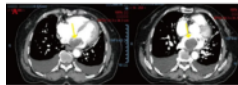

→ recuperar imágenes