

# Report

Serial no. : 11834075

Patient : j

Age : 45

Gender : male

Examination of : Left Knee

View : AP

**Grade : 3**

29/10/2020 0:34:44

## Findings

1. Moderate Osteoarthritis with moderate multiple osteophytes
2. definite narrowing of joint space and some sclerosis
3. Possible deformity of bone ends is seen

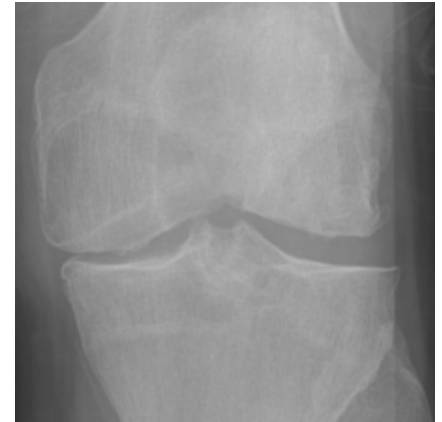

## Comments

1. "Moderate" stage of condition is present
2. Coricosteroids may be recommended
3. Do consult Doctor