

Image Analysis Report

Patient name: Jyoti Mundhra

Date of birth: 12/11/1991
Patient ID: TOPO 1

Exam date: 10/28/2015 11:12:51 AM

Rx: Sphere: 0.0
Cylinder: 0.0
Axis: 0.0
Fixation Angle: 0.0
Polarization: 35.0
Orientation: 90.0



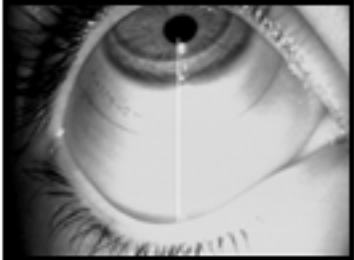

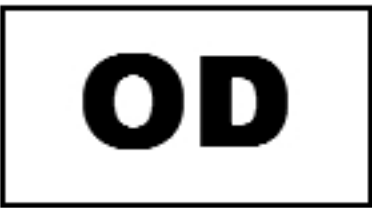

Visante™ OCT
ANTERIOR SEGMENT IMAGING

Protocol: All Scans
Scan: Anterior Segment Single



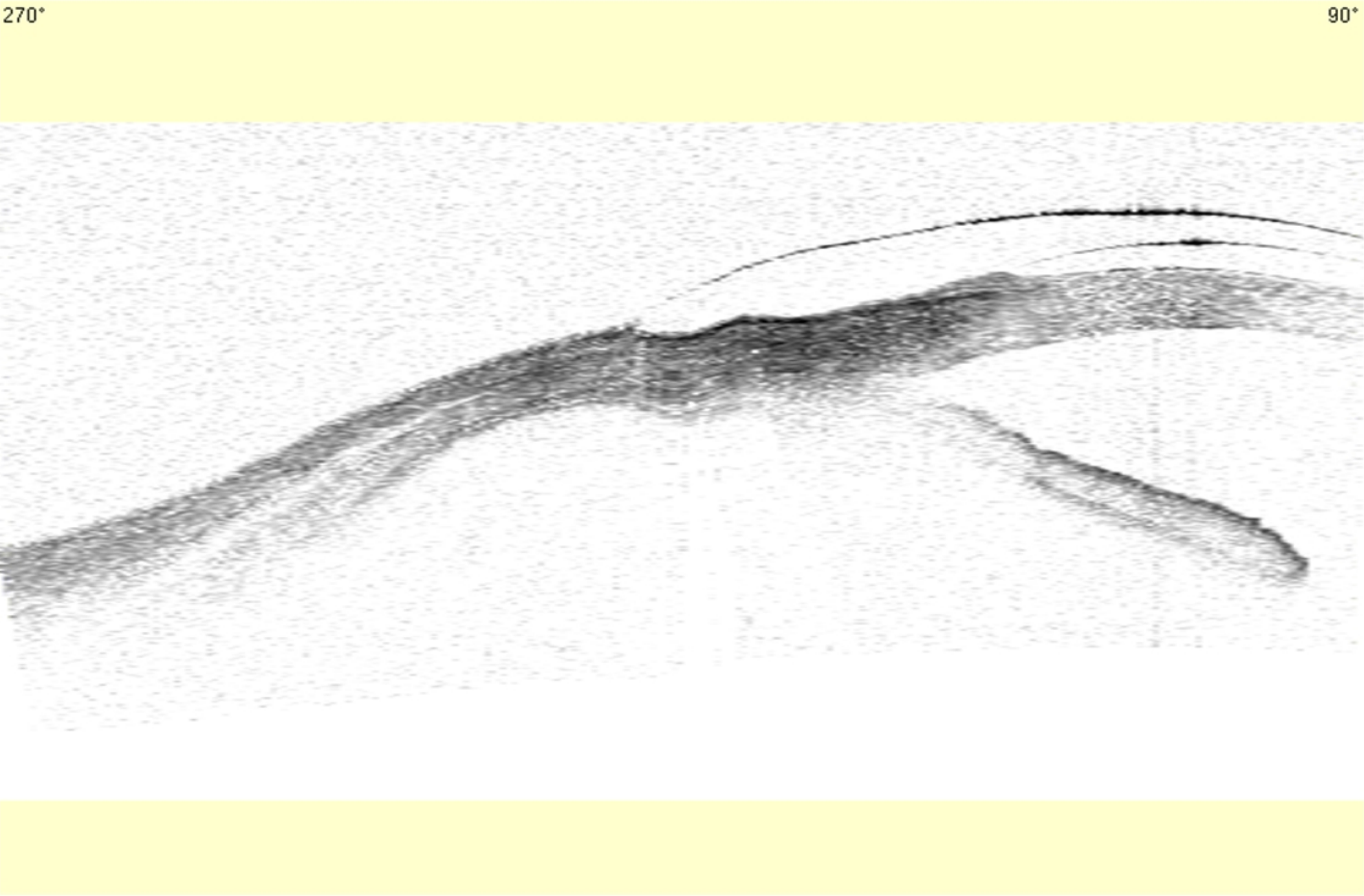

Planning

Institution:	Date: 11/3/2015 8:01:45 AM	Serial Number: -
Planner:	Station:	Software Ver:

Acquisition

Institution: LV Prasad Eye Institute	Serial Number: 1000-1698
Operator: Operator	Station: HYDERABAD
	Software Ver: 3.0.1.8