COHFACE failure cases: residual activation and OF bridge limitation

Residual-heavy PARH case



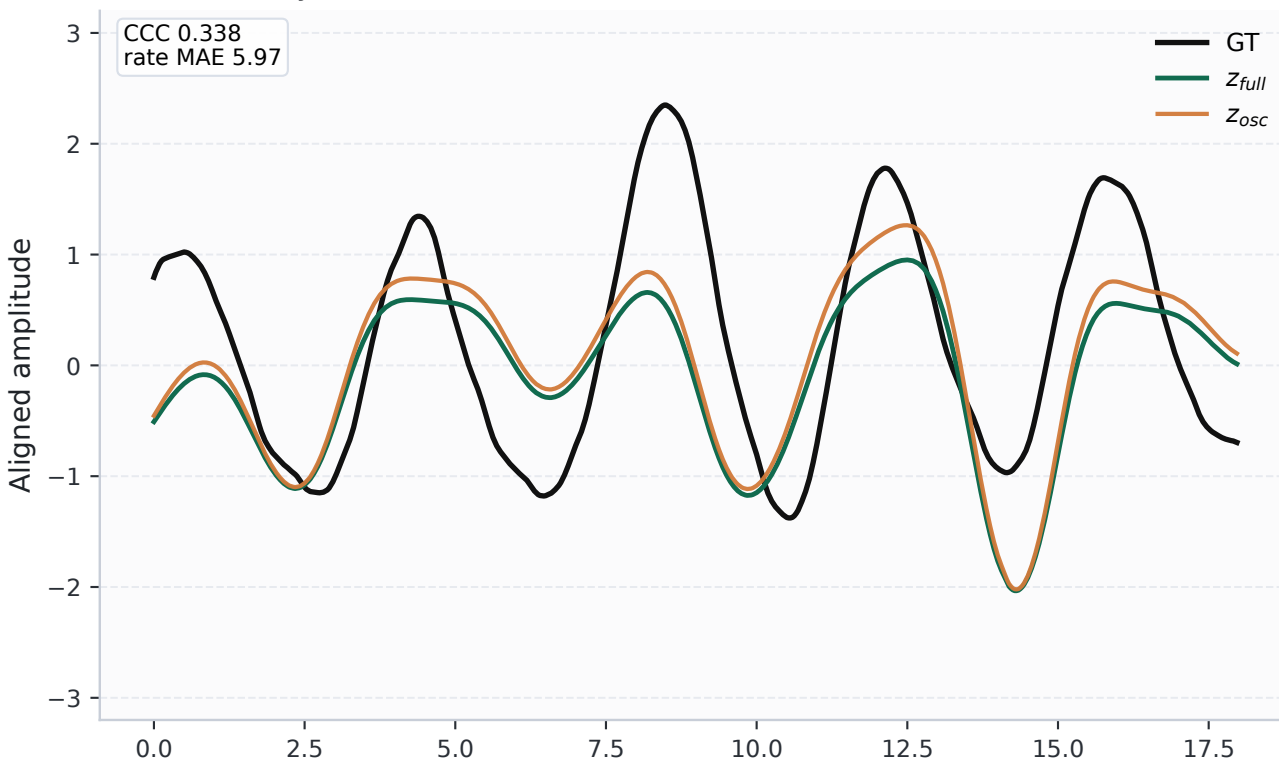

Residual diagnostics



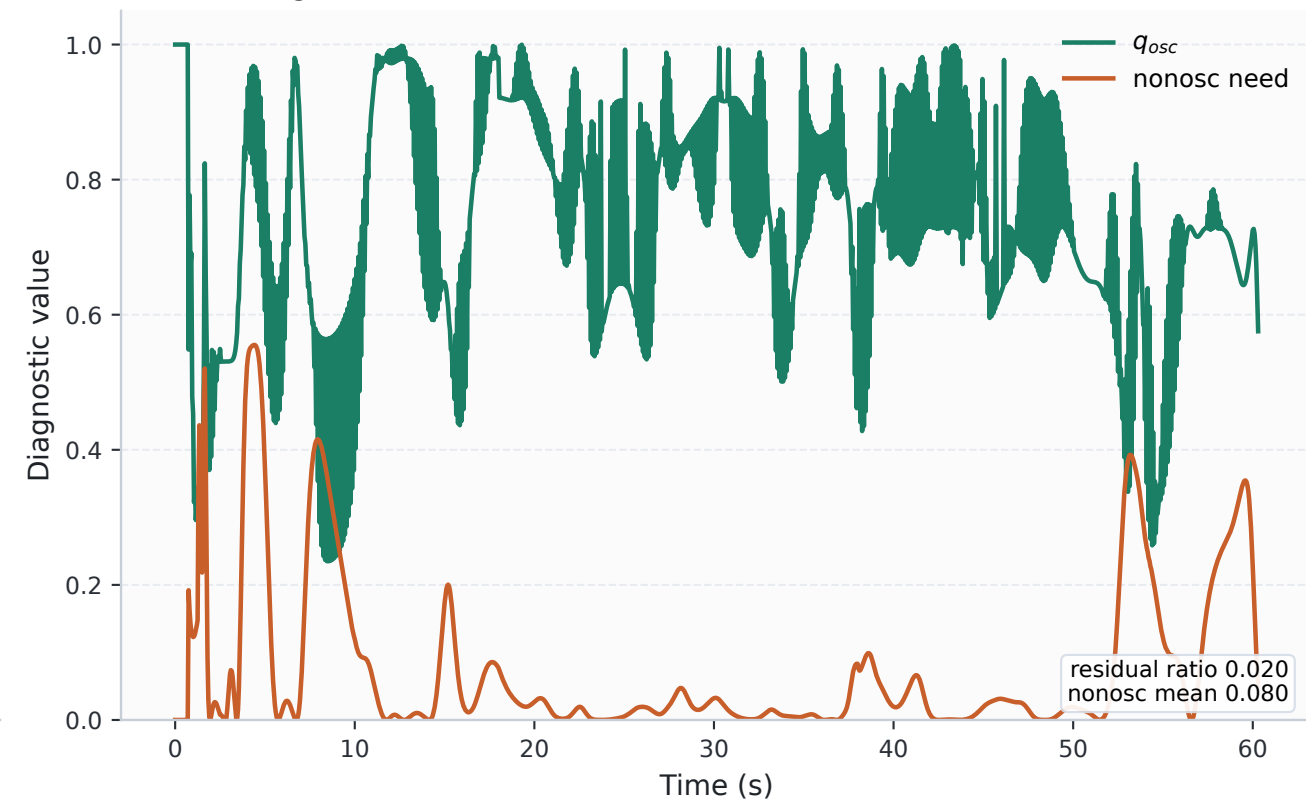

Worst OF bridge case



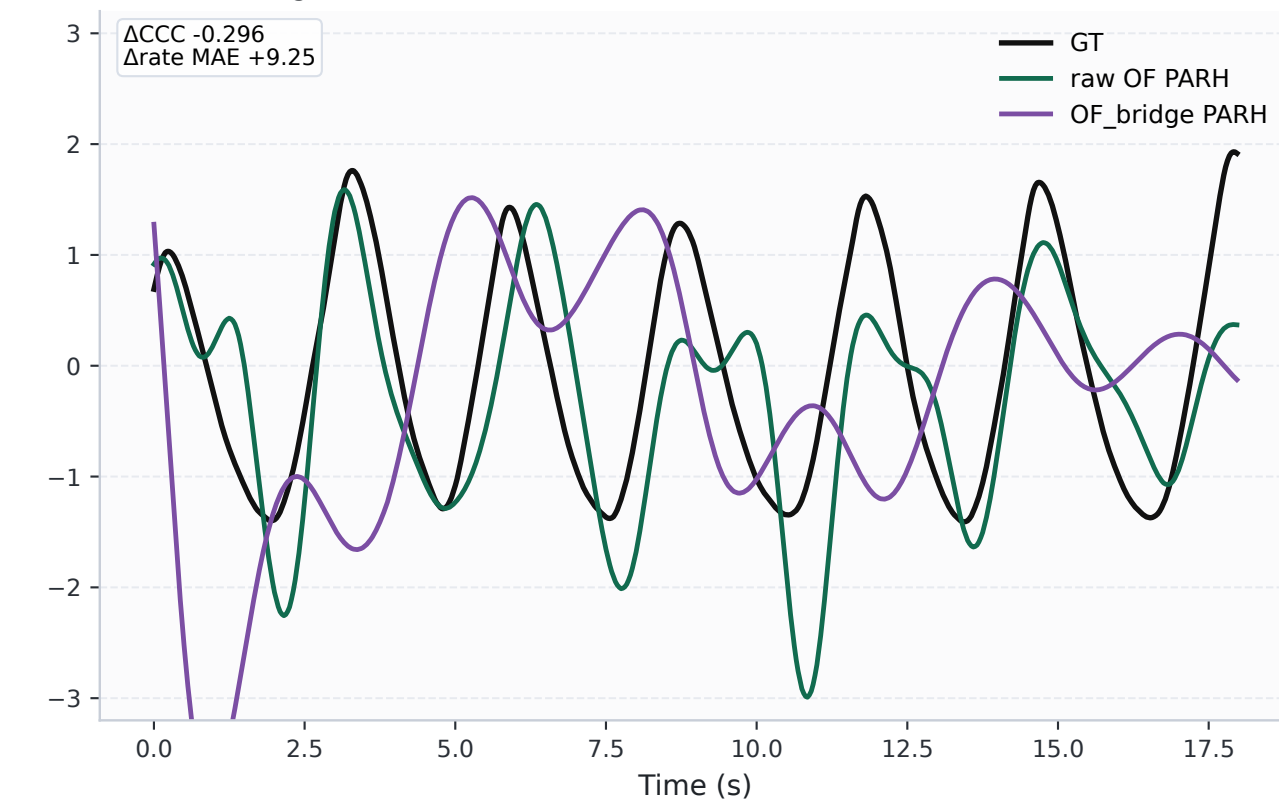

Per-trial metric comparison

