

Heart Disease Diagnostic Report

Patient Name: John Doe
Age / Gender: 55 / Male
Report Date: 30-Oct-2025
Hospital: ABC Cardiac Clinic
Consultant Cardiologist: Dr. A. Kumar, MD, DM (Cardiology)

Clinical Summary

Patient presented with intermittent chest pain, shortness of breath, mild fatigue, family history of coronary artery disease, and high cholesterol levels.

Vitals

Parameter	Value	Comments
Blood Pressure	145/90 mmHg	Elevated
Heart Rate	92 bpm	Mildly increased
Oxygen Saturation	97%	Normal
BMI	28.5	Overweight

Cardiac Scan Image (Placeholder)

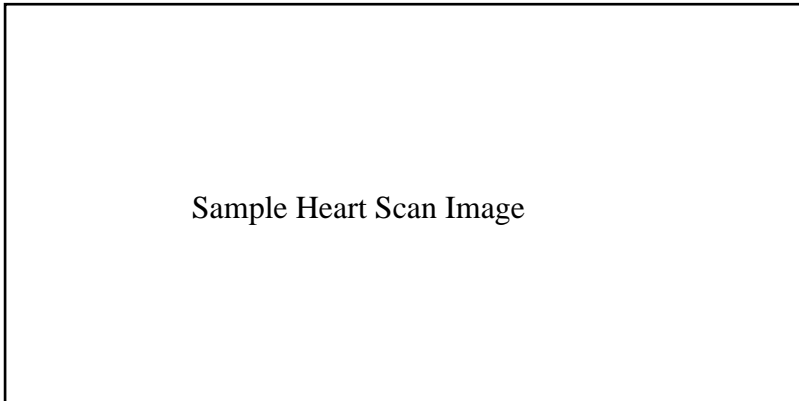

Diagnosis

Findings suggest moderate risk of Coronary Artery Disease (CAD) with mild left ventricular dysfunction.

Treatment Plan

- Ecospirin 75 mg daily - Atorvastatin 20 mg daily - Beta-blocker for BP & heart rate control - Lifestyle, diet & exercise modifications

