(a) Pelvic incidence



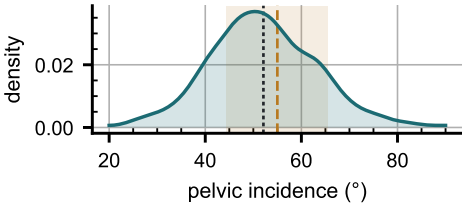

(b) Sacral slope



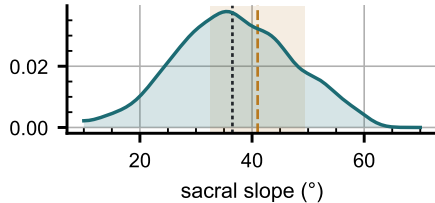

(c) Pelvic tilt



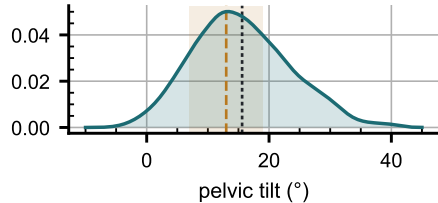

--- standing radiograph published CT