(a) Pelvic incidence



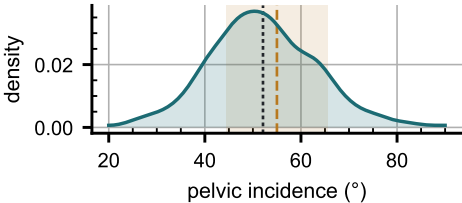

(b) Sacral slope



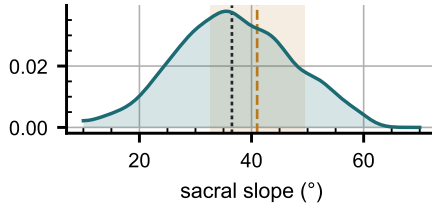

(c) Pelvic tilt



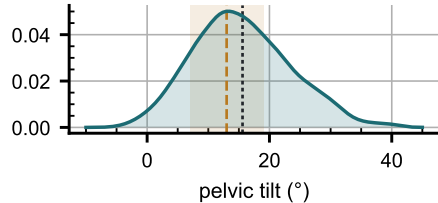

— standing radiograph      ---- published CT