Grad-CAM out-of-fold sobre la configuración desplegada — ¿mira el modelo la fosa posterior?

Los aciertos Normal adultos (última fila) son los que MÁS activan el tercio inferior: si esa activación indicara descenso amigdalal, el orden estaría invertido.

normal_15a.jpeg
p=0.91 · 2a · inf=0.49



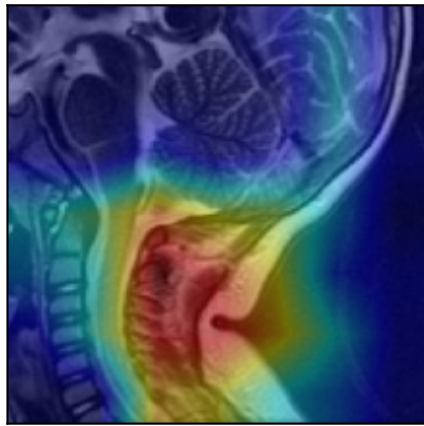

normal_16a.png
p=0.21 · 2a · inf=0.52



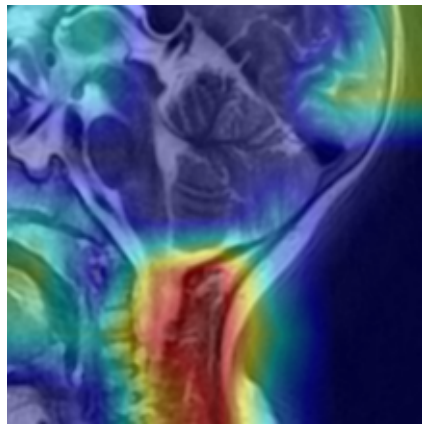

normal_20a.jpg
p=0.62 · 0a · inf=0.44

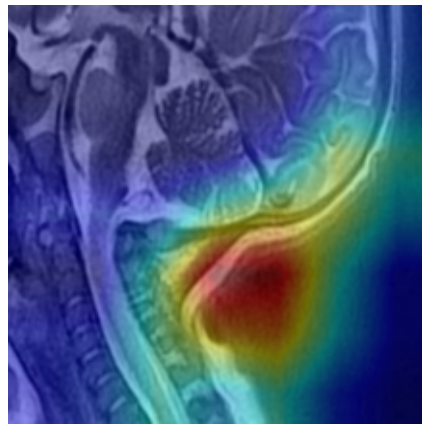

normal_41a.jpeg
p=0.89 · 8a · inf=0.24

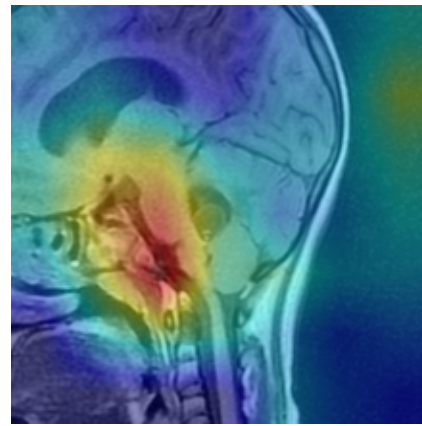

Falso positivo
pediátrico

chiari_1a.jpeg
p=0.97 · 5a · inf=0.36



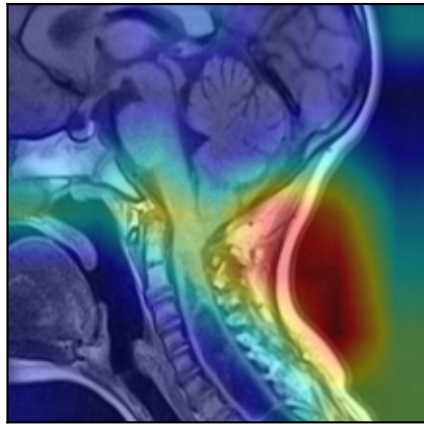

chiari_1b.jpeg
p=0.66 · 5a · inf=0.38



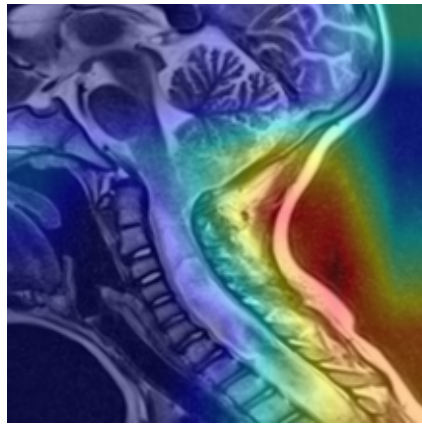

chiari_7a.jpg
p=0.88 · 11a · inf=0.46



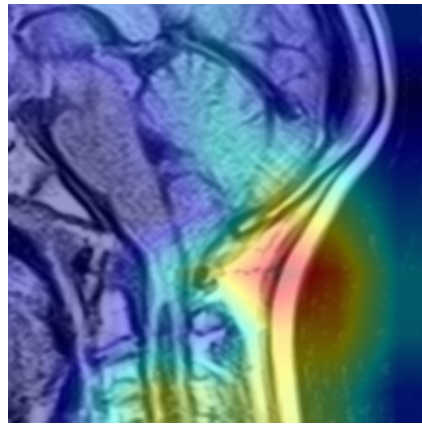

chiari_34a.jpg
p=0.95 · 15a · inf=0.49



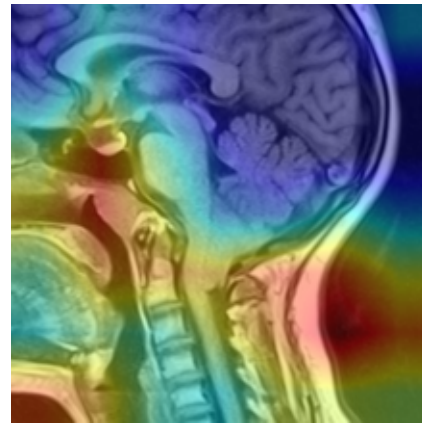

chiari_34b.jpg
p=1.00 · 15a · inf=0.37

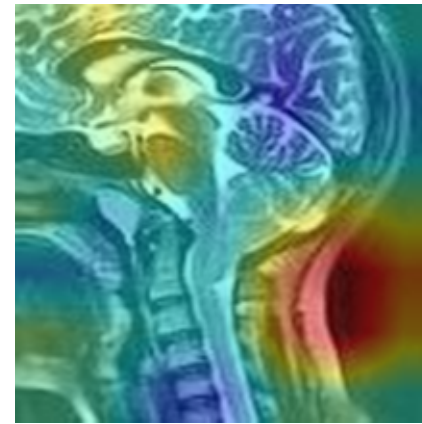

chiari_35a.jpg
p=1.00 · 4a · inf=0.26

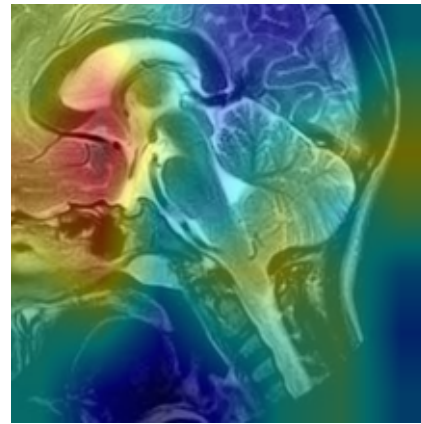

Acierto Chiari
pediátrico

chiari_3a.jpg
p=1.00 · 50a · inf=0.46



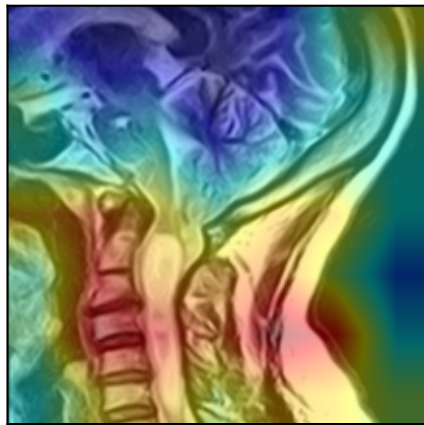

chiari_3b.jpg
p=1.00 · 50a · inf=0.46



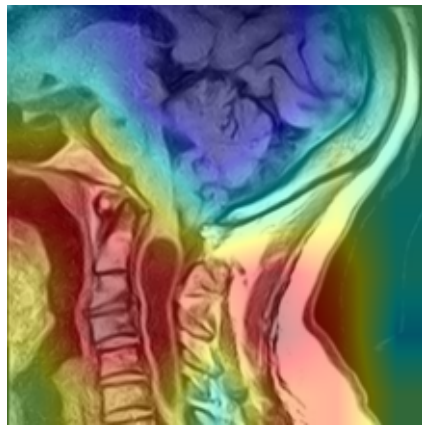

chiari_3c.jpg
p=0.89 · 50a · inf=0.35



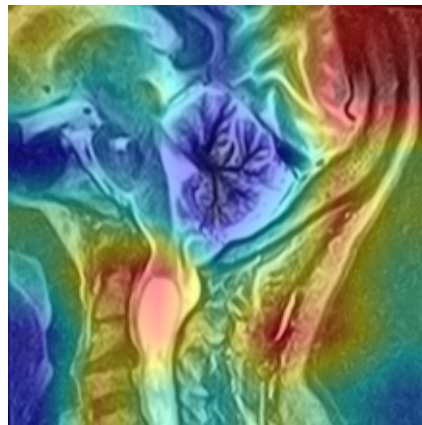

chiari_4a.jpeg
p=0.81 · 30a · inf=0.75



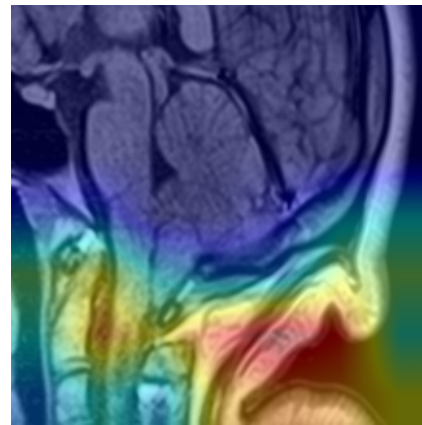

chiari_4b.jpg
p=0.65 · 30a · inf=0.25

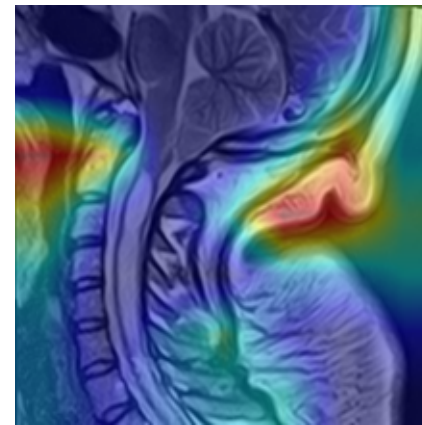

chiari_6a.jpg
p=0.38 · 45a · inf=0.34

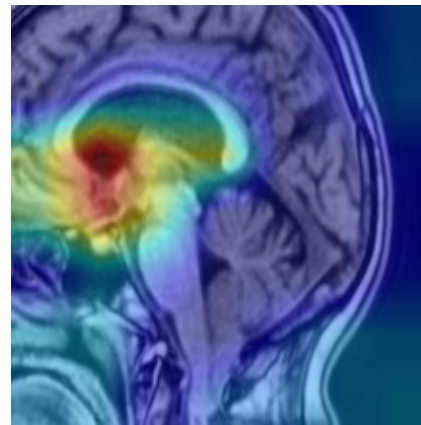

Acierto Chiari
adulto

normal_2a.png
p=0.00 · 30a · inf=0.61



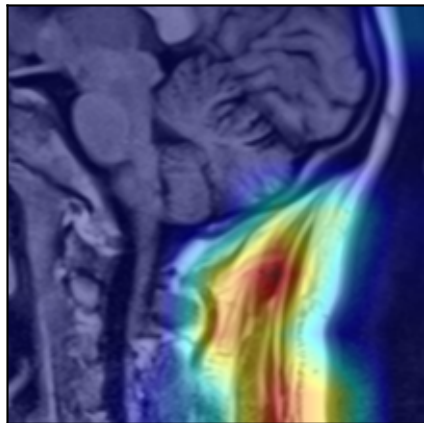

normal_4a.png
p=0.00 · 20a · inf=0.75



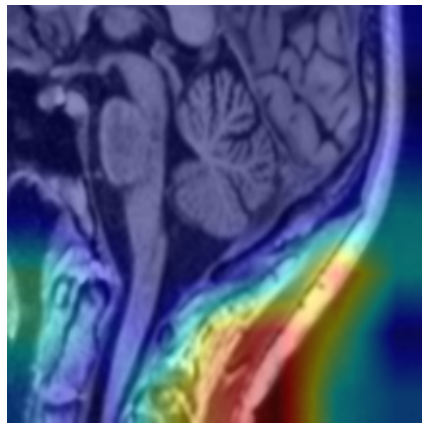

normal_5a.png
p=0.01 · 30a · inf=0.57



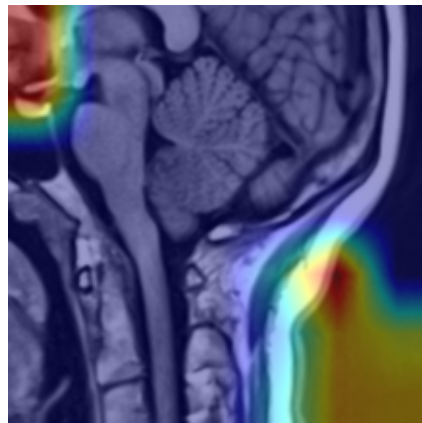

normal_6a.png
p=0.03 · 20a · inf=0.66



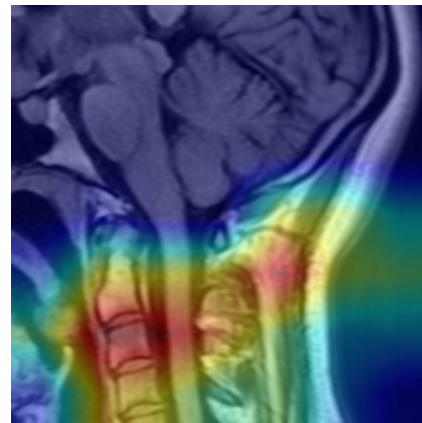

normal_9a.png
p=0.00 · 50a · inf=0.80



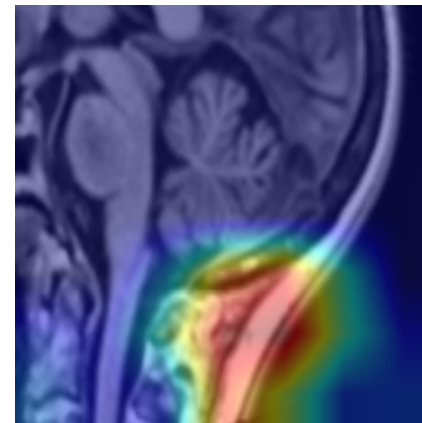

normal_9b.png
p=0.02 · 50a · inf=0.77



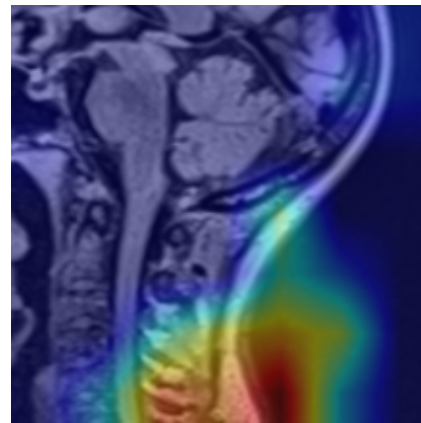

Acierto Normal
adulto