

NeuroSegment AI — Segmentation Report

Patient: Dobrutskiy, Dmytro

Date of Birth: 2005-03-15

Scan ID: 10

Upload Date: 2026-05-08 16:54

Status: COMPLETED

Tumor Volume: 179.08 cm³



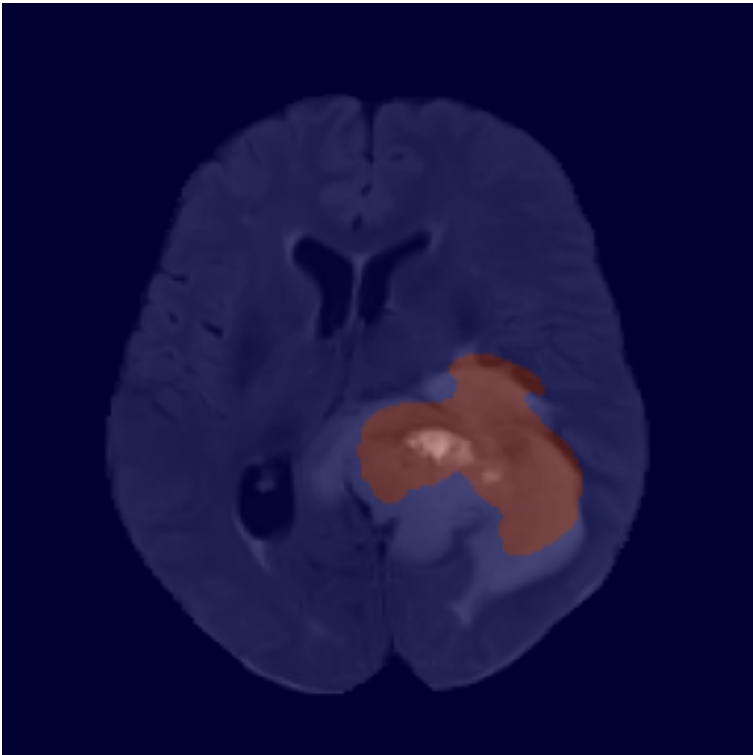

Conclusion:

Conclusion: Detected a large lesion with volume 179.08 cm³.

Recommendation: Urgent consultation with a neurosurgeon.