



# KRL HOSPITAL ISLAMABAD

Diagnostic Imaging Center  
Tel: 051-1234567

Case ID: CASE\_2025\_02dd281c

## Patient Details

Name: Syeda hafsah  
MR No: 232843  
Age: 19  
Gender: Female

## Scan Information

Scan Name: Brain MRI  
Scan Date: 12/12/2025  
Uploaded By: Dr. Dr. John Smith

## AI Analysis Result

| Scan Name | Result | Score  | Date       |
|-----------|--------|--------|------------|
| Brain MRI | Stroke | 68.44% | 12/12/2025 |

## MRI Scan Image



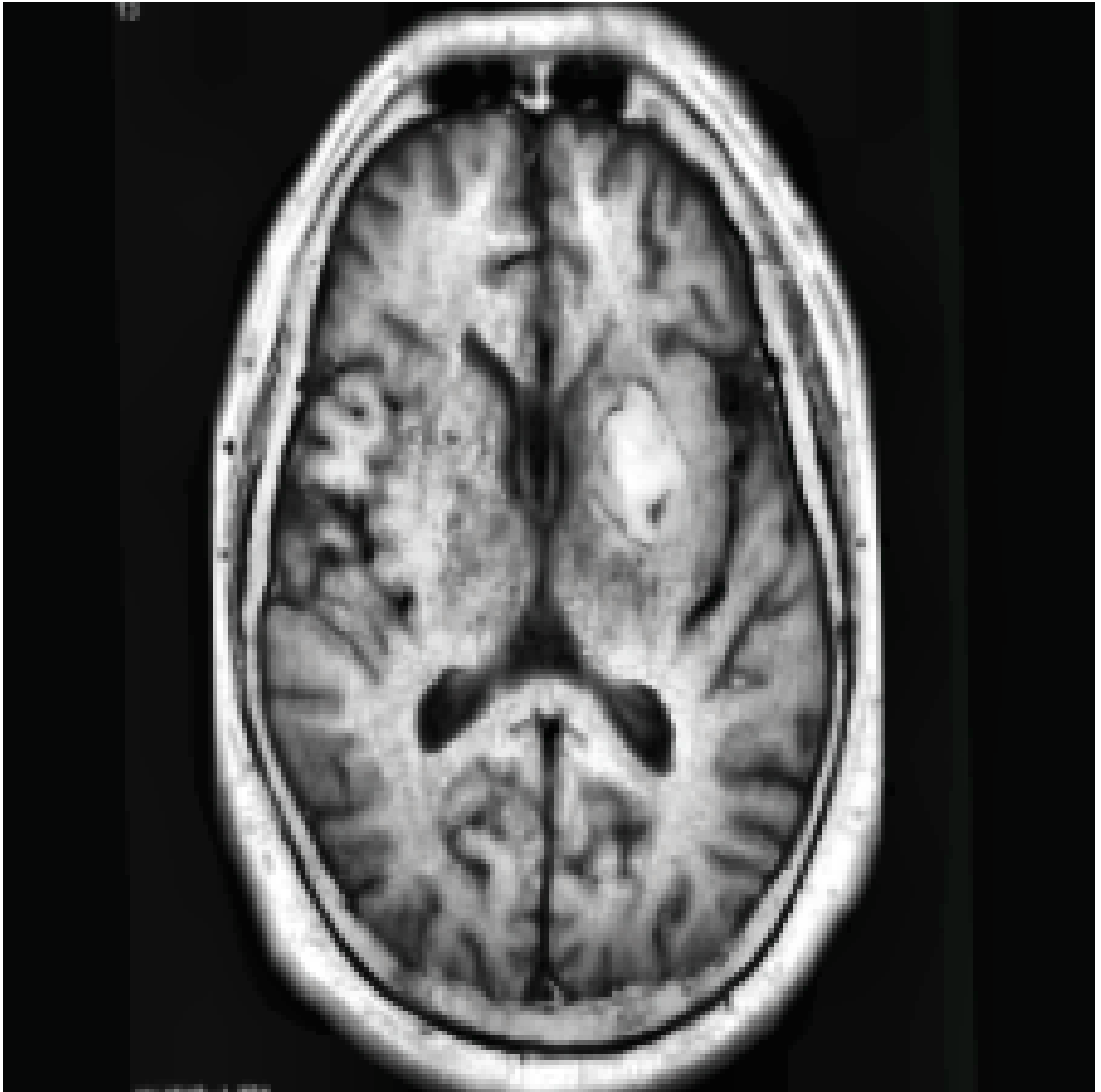

This report was generated by the StrokeAI Detection System.  
It supports clinical decisions but is not a final diagnosis.