patient101 | True Diagnosis: DCM | Segmentation Overlay Comparison

MRI Input



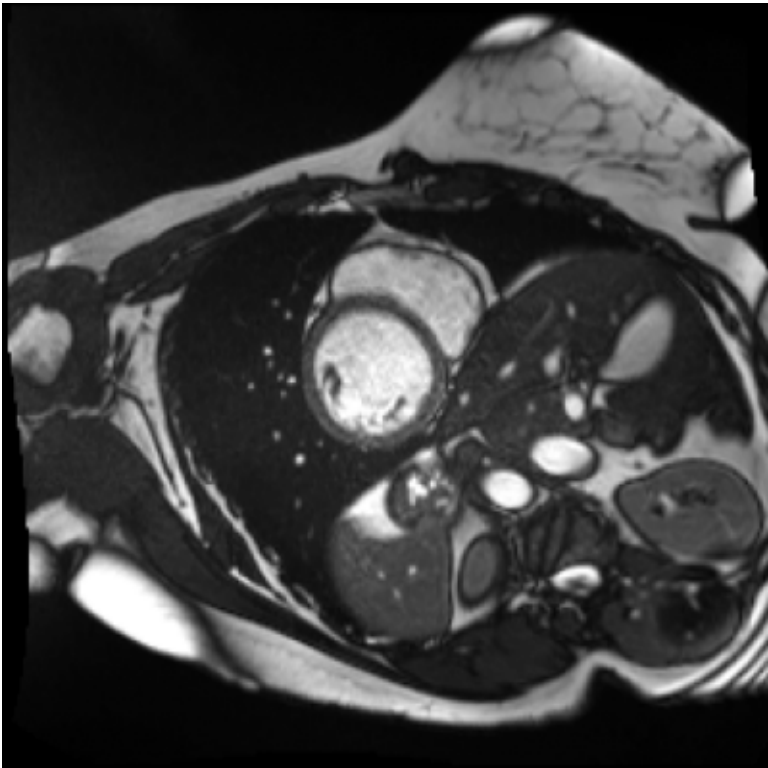

Ground Truth (overlay)



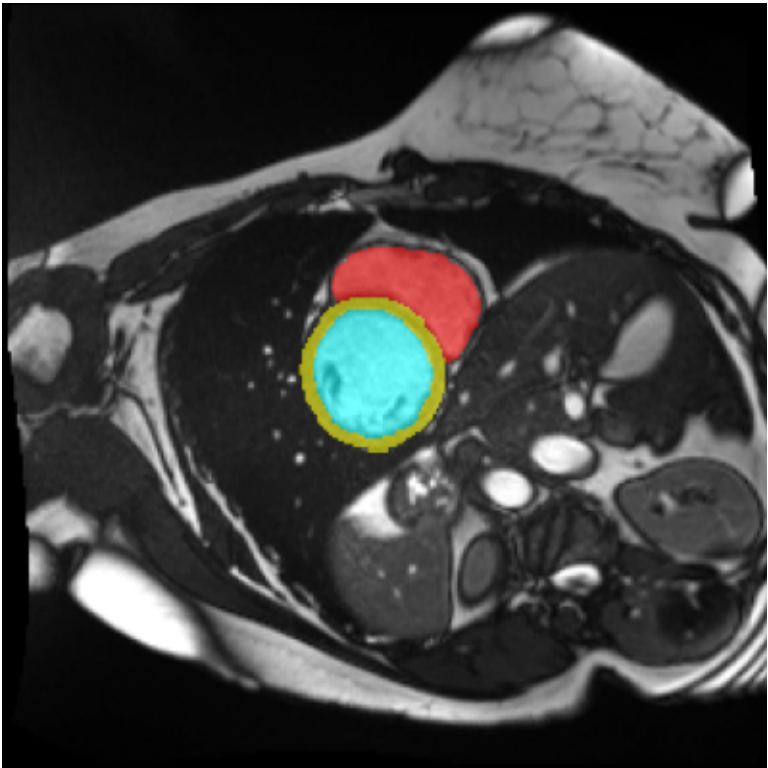

U-Net (CE)



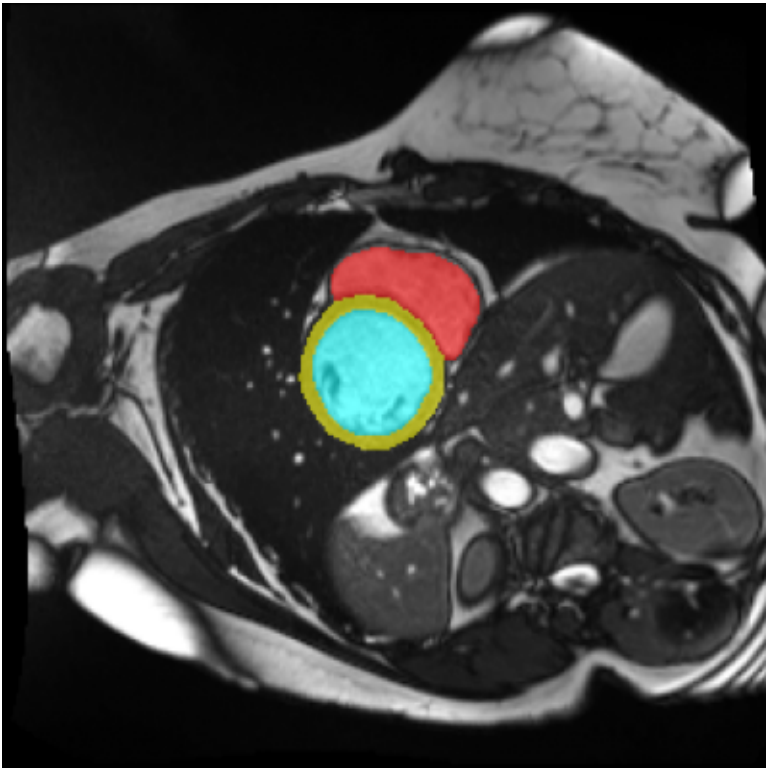

U-Net (DACL)



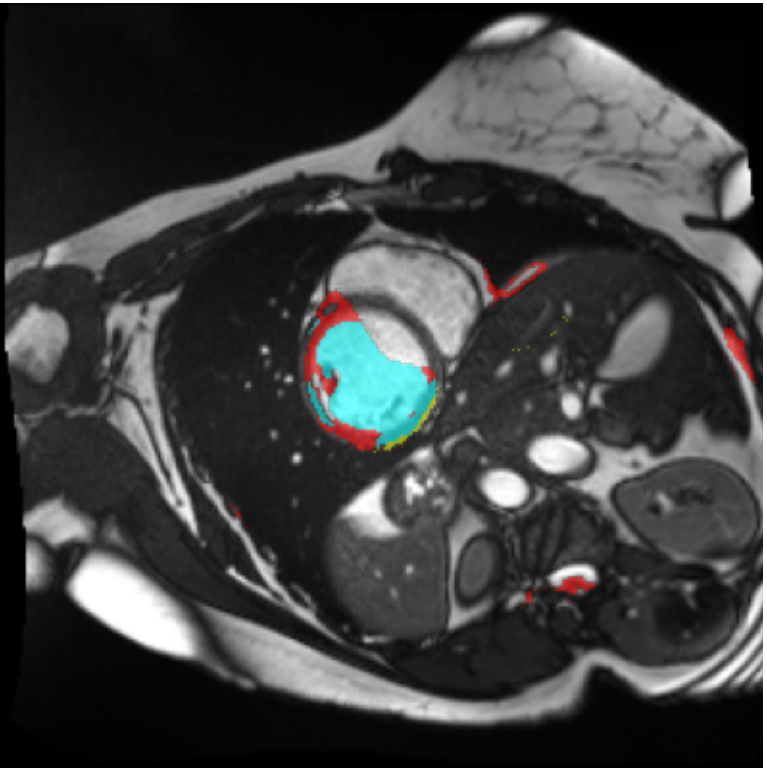

Attention U-Net (CE)



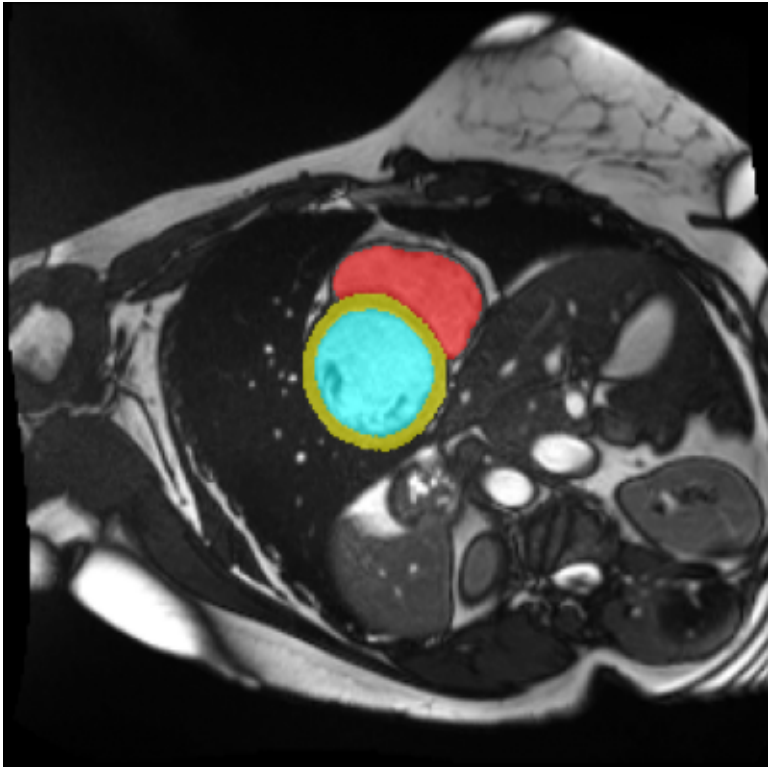

Attention U-Net (DACL)



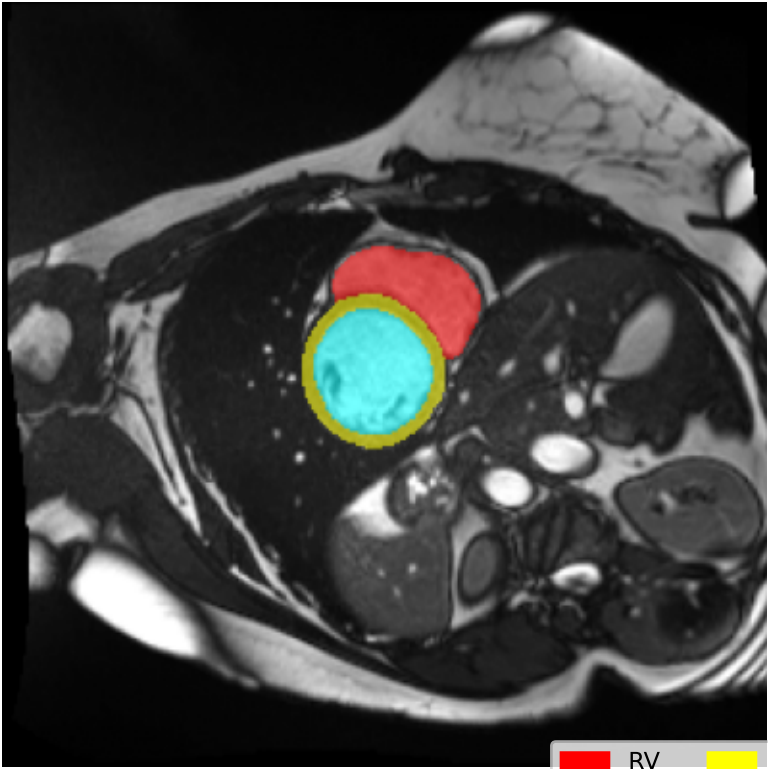

TransUNet (CE)



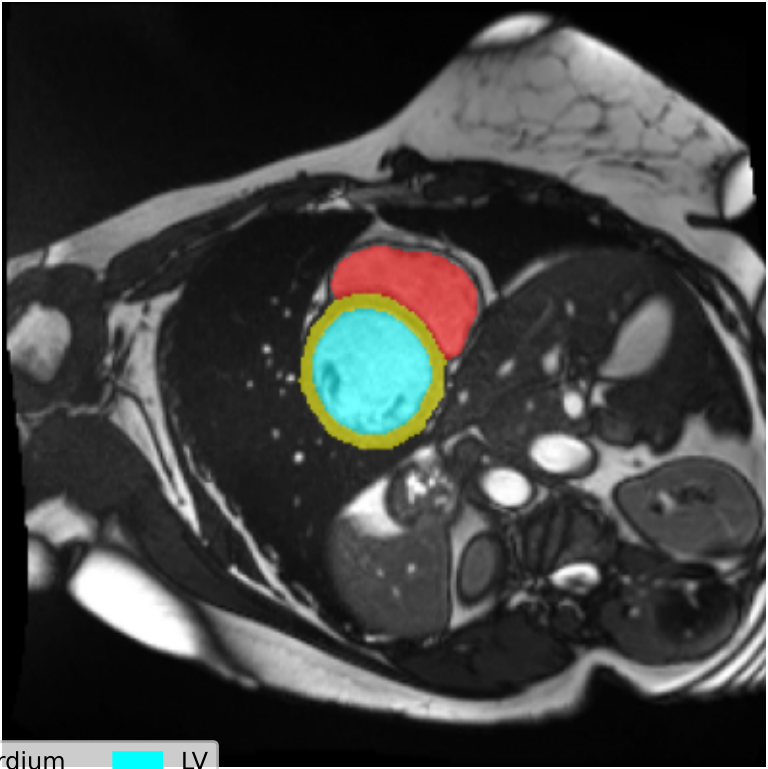

TransUNet (DACL)



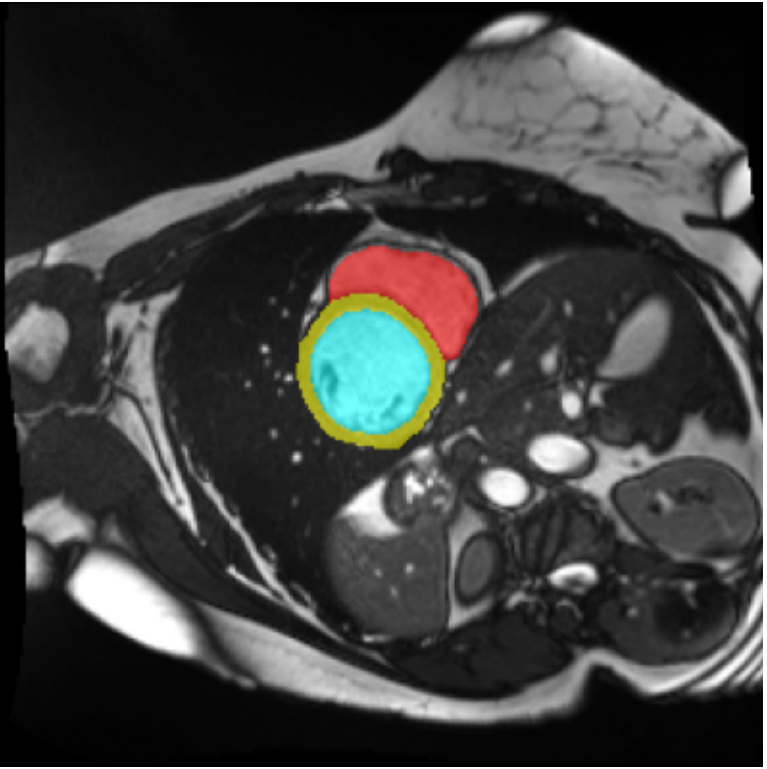

RV Myocardium LV