

DIABETIC RETINOPATHY SCREENING

Patient ID: sample_undus | Date: September 09, 2026 | SIH 26038

AI DIAGNOSIS

Moderate NPDR

Confidence: 92.8% | Severity Level: 2/4

IMAGE QUALITY ASSESSMENT

Status: BORDERLINE (Score: 2/3)

Sharpness: 19.3 (Min 50)

Brightness: 51.3 (30-210) | Contrast: 31.3

Original Image



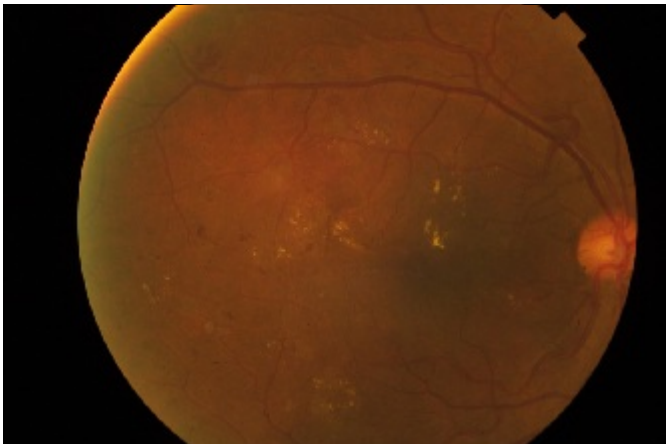

CLAHE Enhanced & Normalized



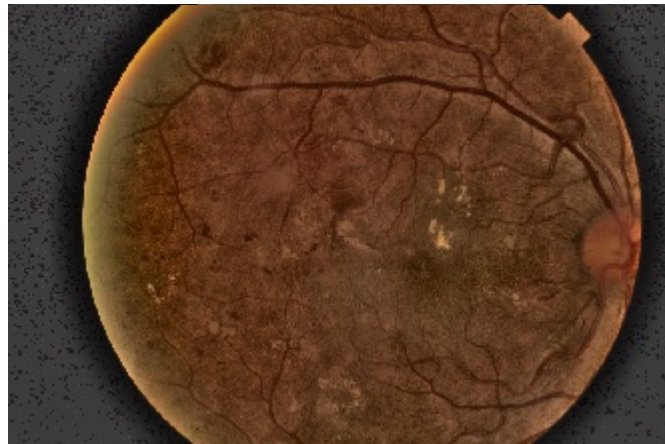

URGENT REFERRAL: Tele-consult ophthalmologist within 7 days

CLINICAL DETAILS & EXPLAINABILITY

Anatomical Landmarks (OD=Y, Fovea=C)



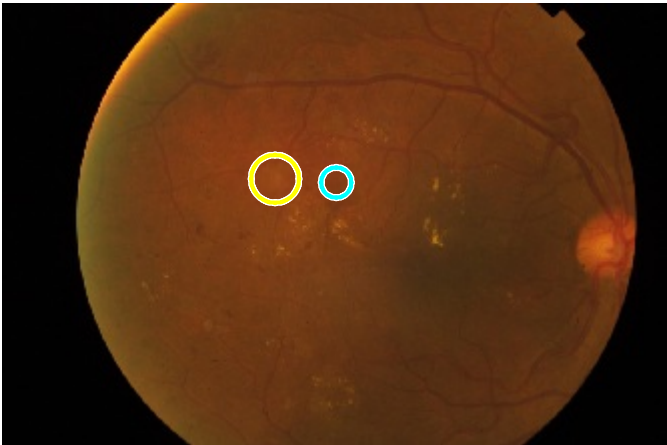

Vessel Network (Top-Hat Segmented)



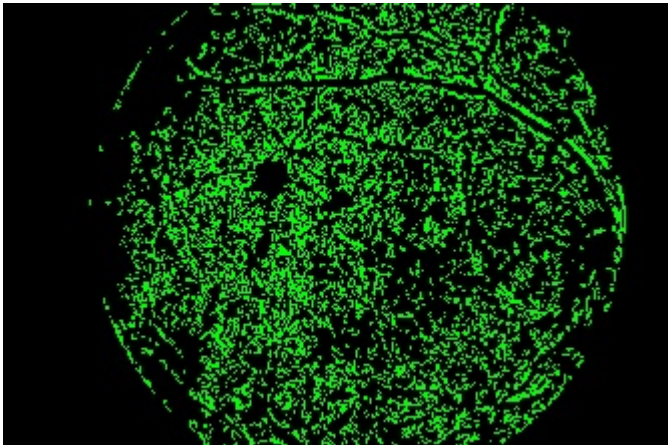

Lesion Maps (MA:24, EX:1, HE:0)



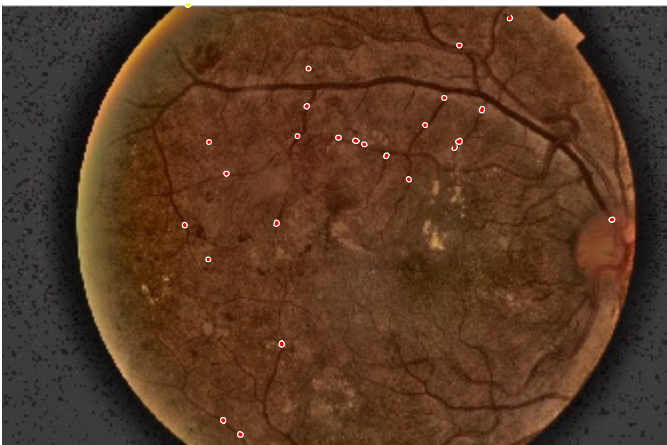

Grad-CAM Map (Moderate NPDR)

