Patient Name:	harshitha	Scanner Resolution:	224 x 224 px (Resized)
Patient Email:	harshitha@gmail.com	Inference Engine:	EfficientNetB0 (ImageNet)
Clinical System:	MedVision AI v1.0.0	Processing Speed:	11618.02 ms

SCAN ANALYSIS & COMPUTER-AIDED DETECTION (CAD)



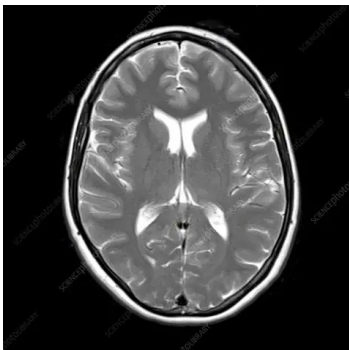

CLASSIFICATION RESULT:	NO TUMOR
MODEL CONFIDENCE:	99.38%
PROBABILITIES BREAKDOWN:	Glioma: 0.6% Meningioma: 0.02% No Tumor: 99.38% Pituitary: 0.0%

CLINICAL INTERPRETATION & EXPLANATION (EDUCATIONAL)

The neural network model detected no structural indicators of glioma, meningioma, or pituitary tumors in the uploaded magnetic resonance imaging (MRI) scan. Brain parenchymal structures, ventricular spaces, and extra-axial margins show patterns consistent with normal radiological appearances. While this AI prediction is highly confident, it is critical to recognize that this analysis is designed solely for educational screening support and preliminary triage. A comprehensive diagnostic review by a board-certified radiologist or neuroradiologist remains the standard of care to rule out subtle pathology, micro-lesions, or other neurological conditions.

CRITICAL CLINICAL DISCLAIMER:

This report is automatically compiled by an artificial intelligence image processing system using Deep Learning (EfficientNetB0 Architecture). The diagnostic screening is meant strictly for research, educational support, and preliminary triage. It does NOT constitute formal medical advice, diagnostic confirmation, or treatment recommendation. All findings MUST be correlated with patient history, physical examination, and reviewed formally by a qualified neuro-radiologist or neurosurgeon before initiating clinical decisions.

AI System Signature:

MedVision AI Core Engine V1

Clinical Verification Signature:

Dr. / MD Neuroradiologist