

# NETRA

Diabetic Retinopathy Screening Report

Patient: PT-20260925-0004

Eye: OD

Date: 2026-09-25\_10-47

Image quality: gradable

## REFER TO SPECIALIST

Arrange an ophthalmology review for this patient

## DR Grade 2

Moderate

Calibrated confidence: 93%



Grading method: classical computer-vision baseline

Explainability: Attention: occlusion sensitivity · attention-lesion agreement partial · confidence calibrated (ECE 10%, n=28)



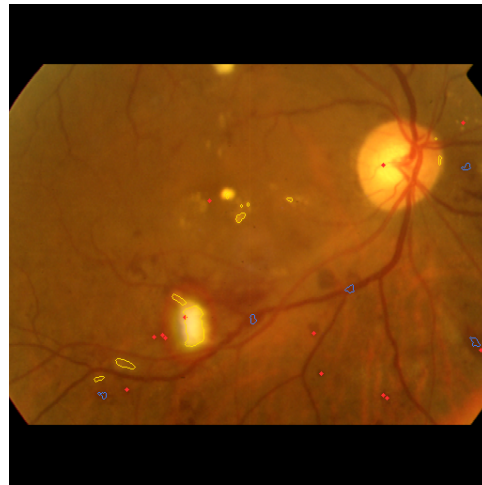

Evidence view - attention heatmap with lesion outlines

### LESION FINDINGS

| Indicator          | Normal | Detected | Threshold | Status   |
|--------------------|--------|----------|-----------|----------|
| Microaneurysms     | 0 - 5  | 13       | > 15      | Elevated |
| Hemorrhages        | 0      | 5        | 1 or more | Elevated |
| Exudate area       | 0%     | 0.66%    | > 0.6%    | High     |
| Neovascularization | Absent | Absent   | Present   | Normal   |

### WHY THIS GRADE

More than microaneurysms alone: exudates (0.66% area) -> Moderate

### WHAT THIS MEANS

Moderate diabetic retinopathy: more than microaneurysms alone, with some bleeding or deposits.

### RECOMMENDED NEXT STEP

Refer to an ophthalmologist. Keep blood sugar and blood pressure well controlled in the meantime.

*This report is produced by a hackathon prototype (SIH 2026, PS 26038) and is NOT a certified medical device. All findings must be reviewed and confirmed by a qualified ophthalmologist before any clinical decision.*