

NETRA

Diabetic Retinopathy Screening Report

Patient: PT-20260925-0007  
Eye: OD  
Date: 2026-09-25\_10-47  
Image quality: borderline

REFER TO SPECIALIST

Arrange an ophthalmology review for this patient

DR Grade 3

Severe

Calibrated confidence: 98%



Grading method: classical computer-vision baseline  
Explainability: Attention: occlusion sensitivity · attention-lesion agree  
ment aligned · confidence calibrated (ECE 10%, n=28)



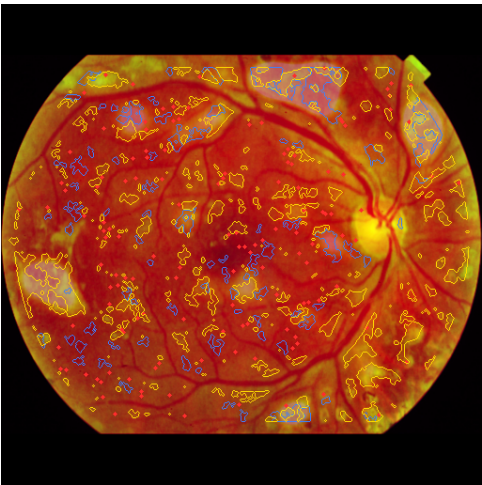

Evidence view - attention heatmap with lesion outlines

LESION FINDINGS

| Indicator          | Normal | Detected | Threshold | Status |
|--------------------|--------|----------|-----------|--------|
| Microaneurysms     | 0 - 5  | 135      | > 15      | High   |
| Hemorrhages        | 0      | 84       | 1 or more | High   |
| Exudate area       | 0%     | 11.69%   | > 0.6%    | High   |
| Neovascularization | Absent | Absent   | Present   | Normal |

WHY THIS GRADE

Heavy lesion load (MA=135, HE=84 across 4 quadrants) -> Severe

WHAT THIS MEANS

Severe (non-proliferative) diabetic retinopathy - a high risk of progression to sight-threatening disease.

RECOMMENDED NEXT STEP

Refer to an ophthalmologist. Keep blood sugar and blood pressure well controlled in the meantime.

This report is produced by a hackathon prototype (SIH 2026, PS 26038) and is NOT a certified medical device. All findings must be reviewed and confirmed by a qualified ophthalmologist before any clinical decision.