

Patient Details

First Name: Smith

Middle Name: Edward

Last Name: Wilson

Address: 321 Pine St, Anycity, SriLanka

Gender: Male

Process Details

Process ID: 3

Asymmetry: Asymmetric

Border: irregular border

Colour: brown reddish, brown, maroon, orange brown

Diameter: Approximately 8.79mm

Image:



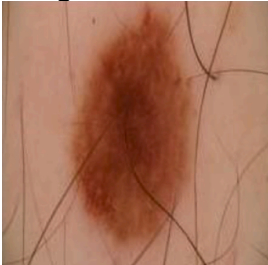

Enhanced Image:



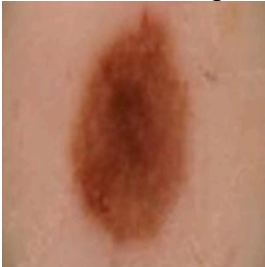

Segmented Image:



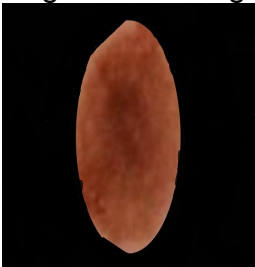

Diagnosis Details

Cancer Type: melanoma

Risk Factor: Based on the results from our AI analysis, it appears that this is a Malignant tumor.