

# AI-Assisted Pancreatic Cancer Analysis Report

PancreasAI Research Lab

|              |                       |       |            |
|--------------|-----------------------|-------|------------|
| Patient ID:  | 4E6F3683-624          | Date: | 2026-07-14 |
| Analysis ID: | 4e6f3683              | Time: | 20:13:39   |
| Report Type: | AI-Assisted Screening | Mode: | Demo       |

## PREDICTION RESULT

### Pancreatic Cancer

| Metric             | Value     |
|--------------------|-----------|
| Cancer Probability | 96.43%    |
| Confidence         | 98.1%     |
| Risk Level         | Very High |

## TUMOR ANALYSIS

| Parameter        | Value                                          |
|------------------|------------------------------------------------|
| Tumor Area       | 10.7 cm <sup>2</sup>                           |
| Estimated Volume | 2.68 cc                                        |
| Location         | Pancreatic Body                                |
| Stage Suggestion | Possible Stage II-III (T2-T3) — Moderate tumor |
| Inference Time   | 0.439 seconds                                  |
| GPU Status       | CPU Only                                       |

## EVALUATION METRICS

| Metric                        | Score  |
|-------------------------------|--------|
| Dice Coefficient (DSC)        | 0.9910 |
| Intersection over Union (IoU) | 0.9821 |
| Hausdorff Distance 95% (HD95) | 1.0000 |
| Precision                     | 0.9821 |
| Recall                        | 1.0000 |
| F1 Score                      | 0.9910 |
| Sensitivity                   | 1.0000 |

|                             |        |
|-----------------------------|--------|
| Specificity                 | 0.9998 |
| Accuracy                    | 0.9999 |
| Avg. Surface Distance (ASD) | 0.1327 |
| Volume Similarity (VS)      | 0.9910 |

# VISUALIZATION

Grad-CAM Heatmap



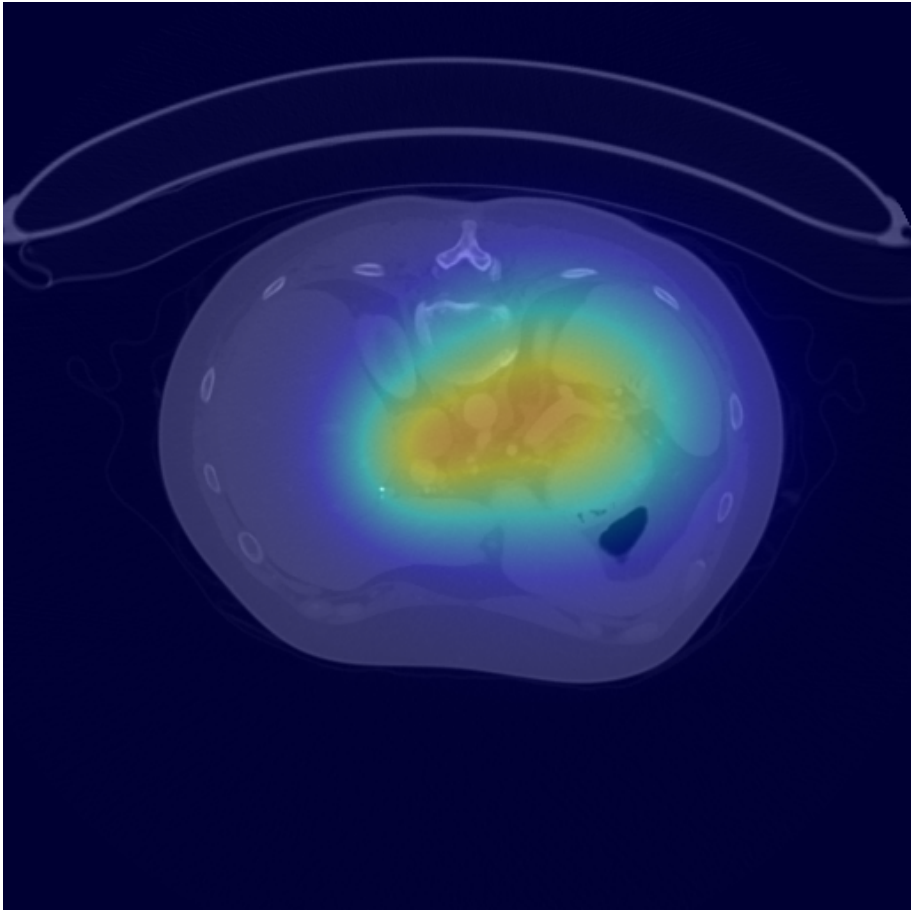

Segmentation Overlay



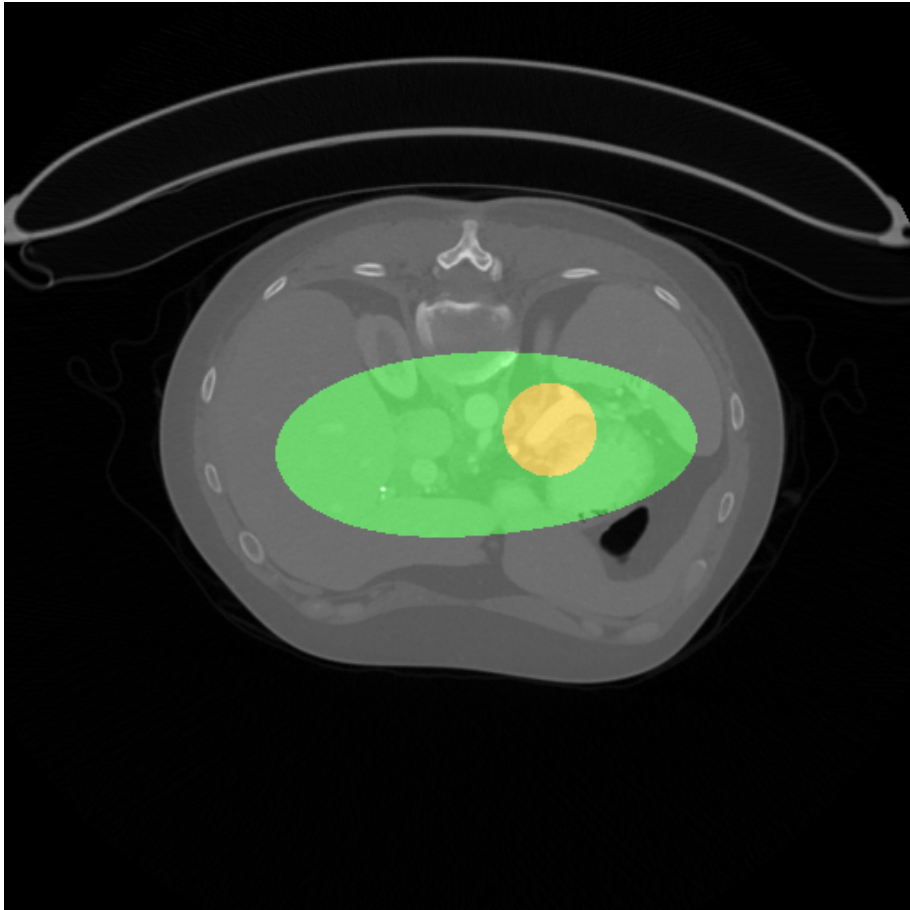

## CLINICAL SUMMARY

### AI-ASSISTED ANALYSIS SUMMARY

The deep learning model has identified findings consistent with pancreatic malignancy with a confidence of 98.1%. The detected lesion is located in the Pancreatic Body region, with an estimated area of 10.7 cm<sup>2</sup> and an approximate volume of 2.68 cc.

STAGING: Possible Stage II-III (T2-T3) — Moderate tumor

RISK ASSESSMENT: Very High

The segmentation analysis reveals a focal lesion that warrants further clinical evaluation. The Grad-CAM attention map highlights the regions most influential in the model's decision.

RECOMMENDATION: Correlation with clinical history, laboratory markers (CA 19-9), and contrast-enhanced CT/MRI is strongly recommended. Referral to a hepatopancreatobiliary specialist is advised for further workup.

## PHYSICIAN NOTES

**DISCLAIMER:** This report was generated by an AI system for research and educational purposes only. It is NOT a certified medical diagnosis. All findings must be reviewed and validated by a qualified healthcare professional before any clinical decisions are made.