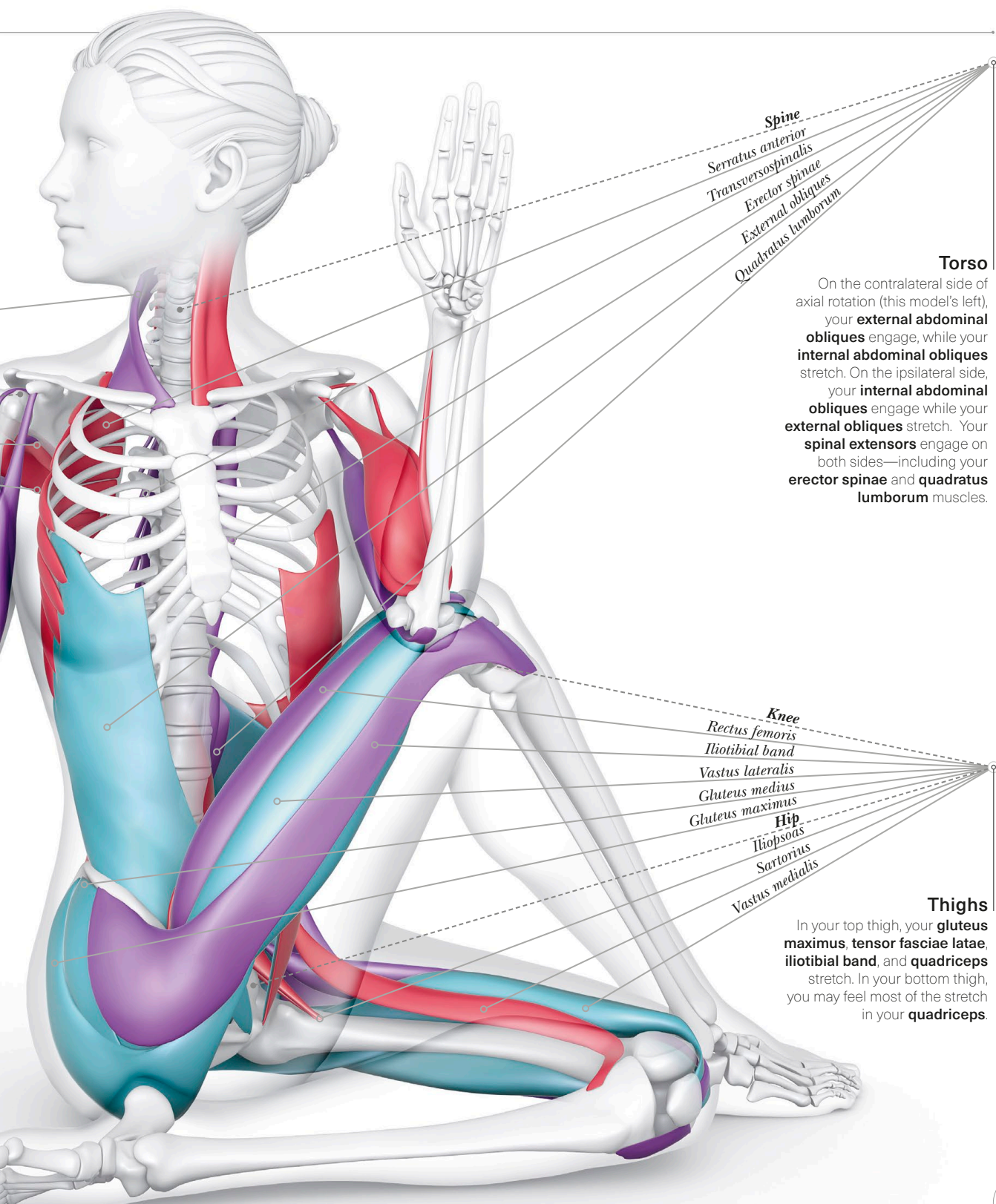




Spine
Serratus anterior
Transversospinalis
Erector spinae
External obliques
Quadratus lumborum

Torso

On the contralateral side of axial rotation (this model's left), your **external abdominal obliques** engage, while your **internal abdominal obliques** stretch. On the ipsilateral side, your **internal abdominal obliques** engage while your **external obliques** stretch. Your **spinal extensors** engage on both sides—including your **erector spinae** and **quadratus lumborum** muscles.

Knee
Rectus femoris
Iliotibial band
Vastus lateralis
Gluteus medius
Gluteus maximus

Hip
Iliopsoas
Sartorius
Vastus medialis

Thighs

In your top thigh, your **gluteus maximus**, **tensor fasciae latae**, **iliotibial band**, and **quadriceps** stretch. In your bottom thigh, you may feel most of the stretch in your **quadriceps**.