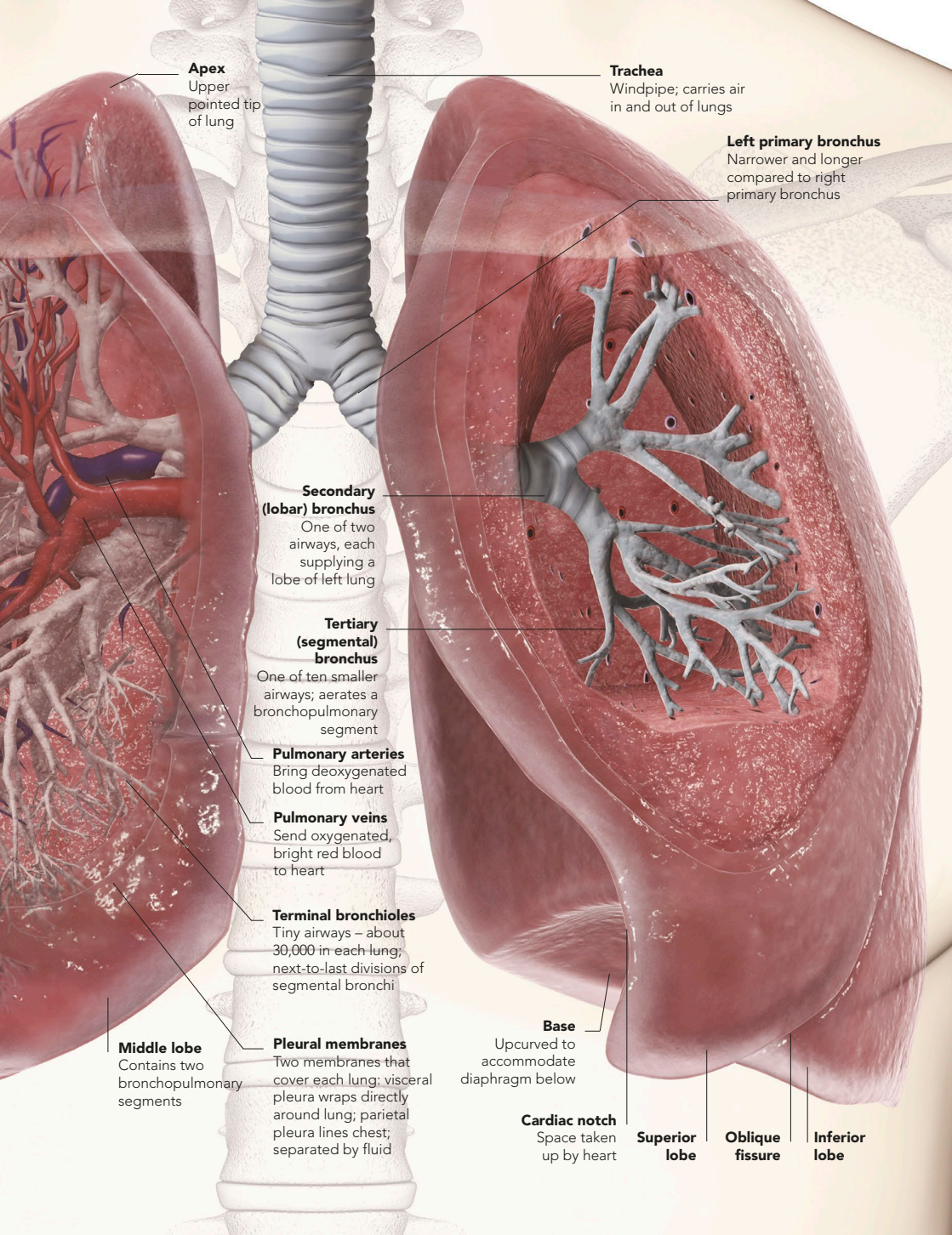




Apex
Upper pointed tip of lung

Trachea
Windpipe; carries air in and out of lungs

Left primary bronchus
Narrower and longer compared to right primary bronchus

Secondary (lobar) bronchus
One of two airways, each supplying a lobe of left lung

Tertiary (segmental) bronchus
One of ten smaller airways; aerates a bronchopulmonary segment

Pulmonary arteries
Bring deoxygenated blood from heart

Pulmonary veins
Send oxygenated, bright red blood to heart

Terminal bronchioles
Tiny airways – about 30,000 in each lung; next-to-last divisions of segmental bronchi

Middle lobe
Contains two bronchopulmonary segments

Pleural membranes
Two membranes that cover each lung: visceral pleura wraps directly around lung; parietal pleura lines chest; separated by fluid

Base
Upcurved to accommodate diaphragm below

Cardiac notch
Space taken up by heart

Superior lobe

Oblique fissure

Inferior lobe