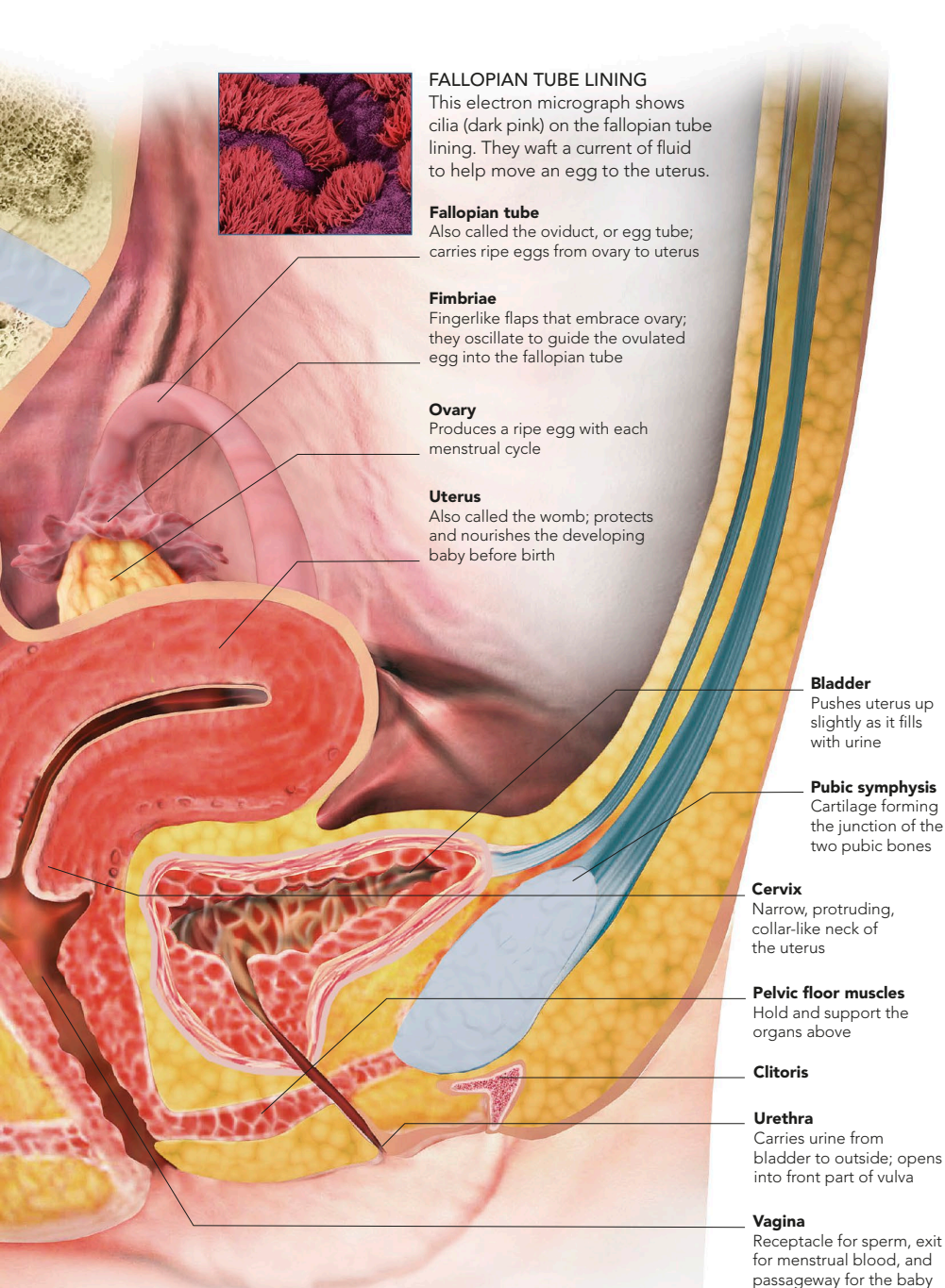


**FALLOPIAN TUBE LINING**

This electron micrograph shows cilia (dark pink) on the fallopian tube lining. They waft a current of fluid to help move an egg to the uterus.

Fallopian tube

Also called the oviduct, or egg tube; carries ripe eggs from ovary to uterus

Fimbriae

Fingerlike flaps that embrace ovary; they oscillate to guide the ovulated egg into the fallopian tube

Ovary

Produces a ripe egg with each menstrual cycle

Uterus

Also called the womb; protects and nourishes the developing baby before birth

Bladder

Pushes uterus up slightly as it fills with urine

Pubic symphysis

Cartilage forming the junction of the two pubic bones

Cervix

Narrow, protruding, collar-like neck of the uterus

Pelvic floor muscles

Hold and support the organs above

Clitoris**Urethra**

Carries urine from bladder to outside; opens into front part of vulva

Vagina

Receptacle for sperm, exit for menstrual blood, and passageway for the baby