Longitudinal layer of smooth muscle

### SMOOTH MUSCLE TISSUE

The long fibres in smooth muscle tissue contract involuntarily. They are found in many tubular internal parts, such as the intestines.

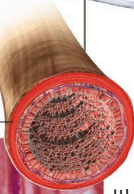

SMALL INTESTINE



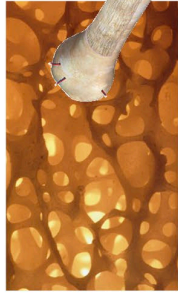

### SPONGY BONE TISSUE

Spongy bone has a lightweight, honeycomb-like structure that accommodates bone marrow in its large open spaces.



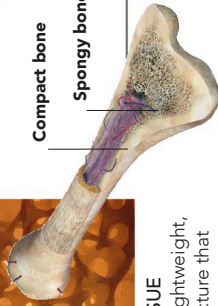

Compact bone

Spongy bone

STRUCTURE OF A LONG BONE



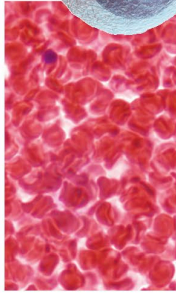

### BLOOD

Blood is a fluid connective tissue. It comprises liquid plasma, carrying red and white blood cells, and cell fragments called platelets.



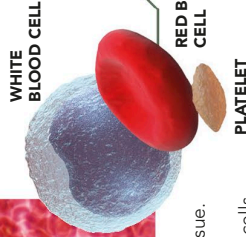

WHITE BLOOD CELL

RED BLOOD CELL

PLATELET



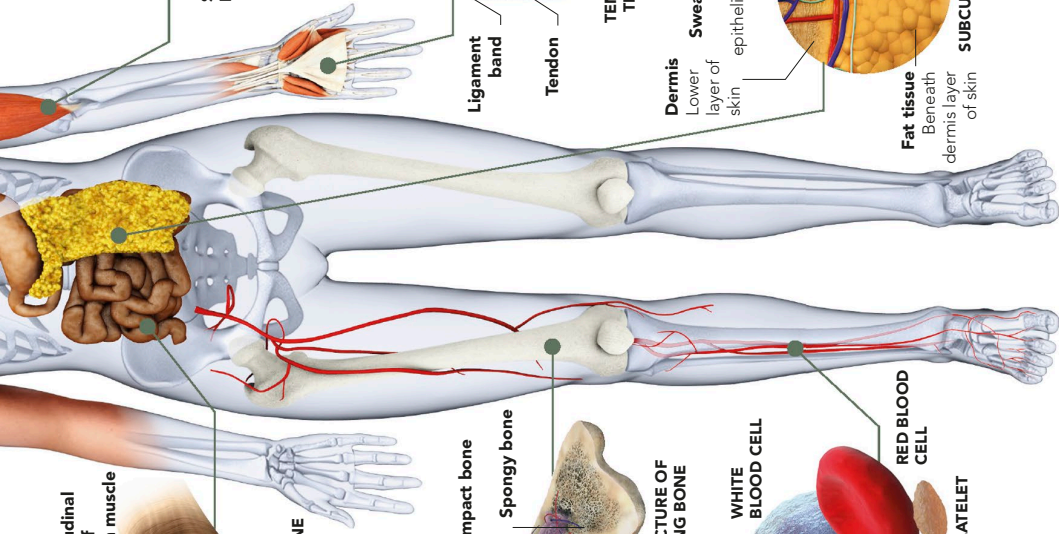

SKELETAL MUSCLE

### SKELETAL MUSCLE TISSUE

Each bundle of contractive filaments (seen here as stripes) is sheathed by white connective tissue. The dark spots are nuclei.



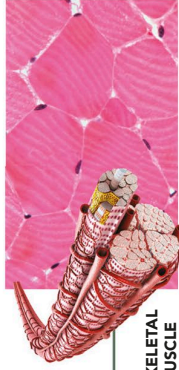

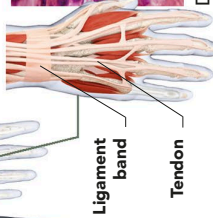

Ligament band

Tendon

TENDONS OF THE HAND



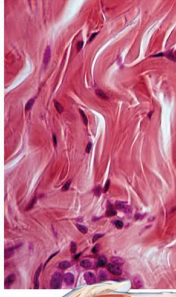

### DENSE CONNECTIVE TISSUE

This strong, dense tissue is found in ligaments, tendons, and, as shown above, in the lower layer of the skin (dermis).

Dermis

Lower layer of skin

Sweat gland

Part of epithelial tissue of skin



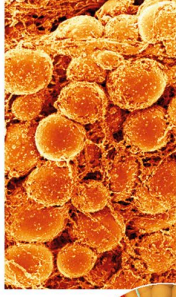

### ADIPOSE TISSUE

Adipocytes (shown here) are cells that form fatty connective tissue called adipose, found around internal organs and under the skin.



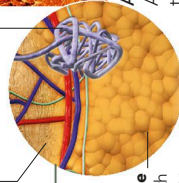

Fat tissue

Beneath dermis layer of skin

SUBCUTANEOUS FAT