PELVIS

Often referred to as the hipbone, the pelvis is a bowl-like structure consisting of the left and right innominate bones or ossa coxae, and the wedge-shaped sacrum and coccyx, which make up the “tailbone” at the rear. Each innominate bone has three fused bony elements: the large, flaring ilium at the rear, which forms the hipbone you can feel under the skin;

the ischium at the lower front; and the pubis above it. There are paired sacroiliac joints at the rear and the pubic symphysis, a semi-movable joint made of fibrocartilage, at the front. The shape of the pelvis is shallower and wider in females than in males, with a larger gap, or pelvic inlet, and a greater pelvic outlet, to allow a baby to pass through at birth.



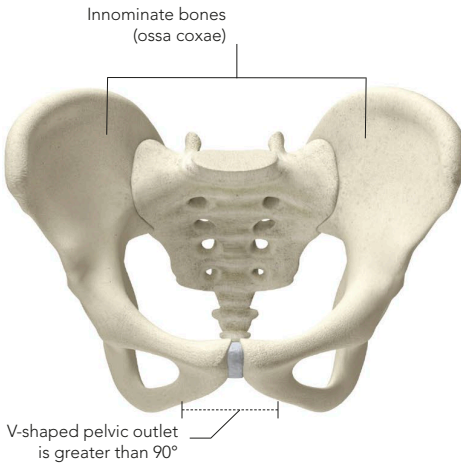

FEMALE PELVIS FRONT



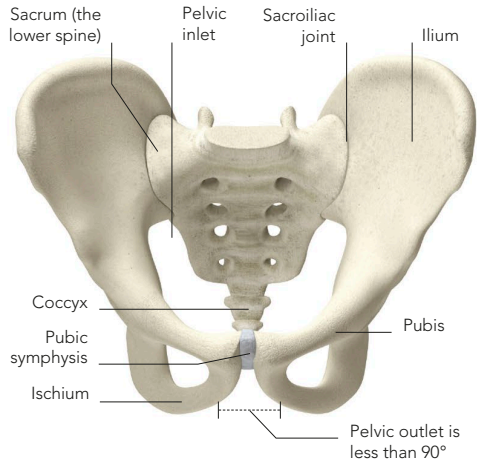

MALE PELVIS FRONT



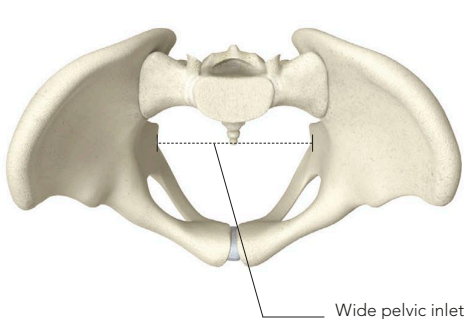

FEMALE PELVIS TOP



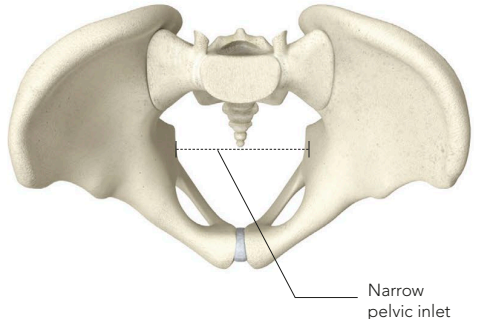

MALE PELVIS TOP