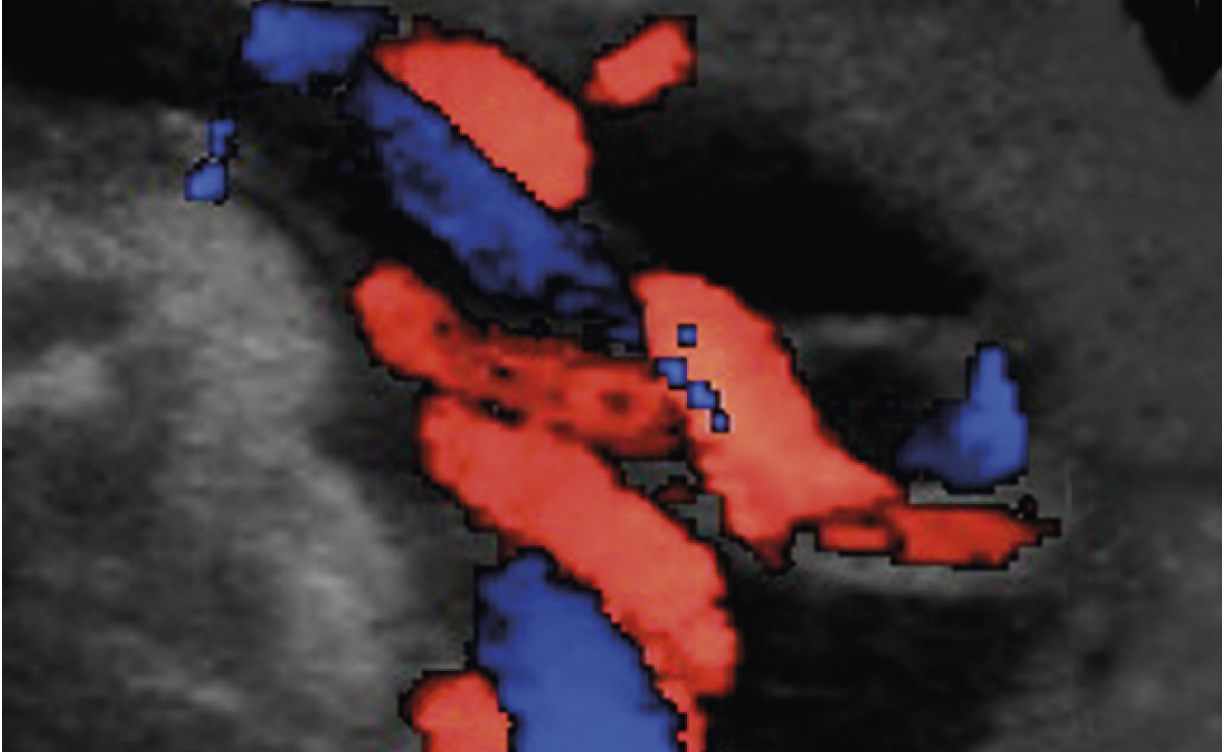




This Doppler scan shows the blood vessels in the umbilical cord. Blood flows through a single vein (blue) and two arteries (red).