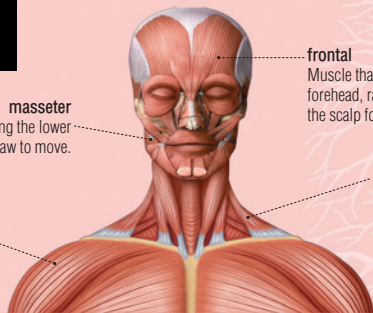




frontal

Muscle that creases the skin of the forehead, raises the eyebrows and pulls the scalp forward.

masseter

Masticator muscle enabling the lower jaw to move.

deltoid

Thick triangular muscle drawing the arm away from the median axis of the body and directing it toward the front and back until it is horizontal.

trapezius

Large flat triangular muscle enabling many shoulder movements; it also helps to extend the head.

THE HUMAN BEING



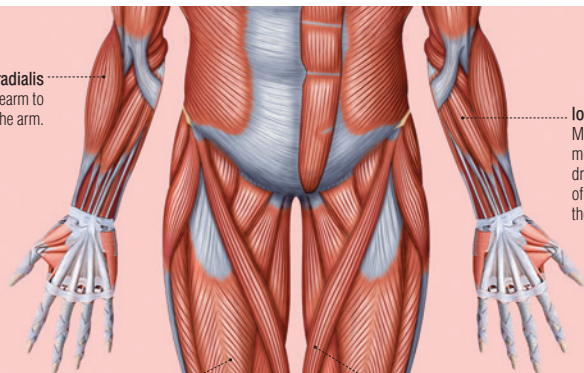

brachioradialis

Muscle mainly enabling the forearm to flex on the arm.

long palmar

Muscle enabling various hand movements, including flexing it and drawing it away from the median axis of the body; it also helps to stabilize the wrist.

straight muscle of thigh

Powerful muscle enabling the knee to extend and the thigh to flex on the pelvis.

sartorius

Long narrow ribbon-shaped muscle enabling the thigh to flex and to rotate outwardly (outside the median axis); it also allows the leg to flex.

long peroneal

Muscle attached to the fibula enabling the foot to extend and to draw away from the median axis of the body; it also supports the plantar arch.

anterior tibial

Thick muscle enabling the foot to flex on the leg and to draw near the median axis of the body; the posterior tibial allows the foot to extend.

gastrocnemius

Large thick muscle forming the curve of the calf and allowing the foot to extend; it also helps the knee to extend.