posterior view

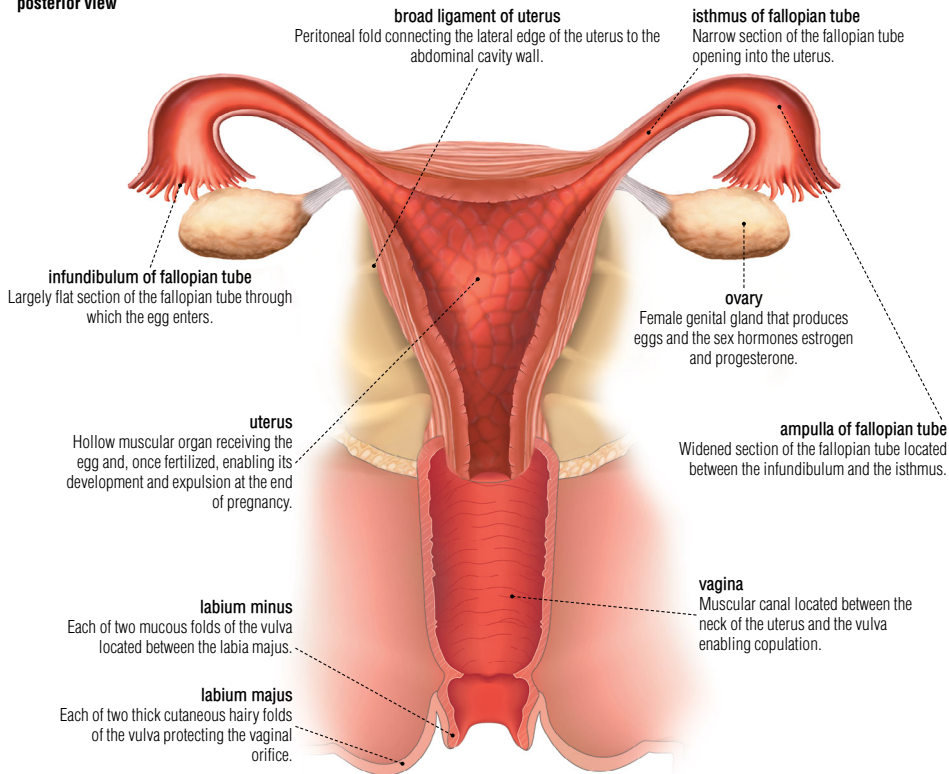

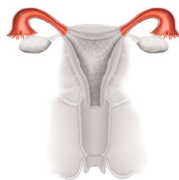

**fallopian tubes**

Canals transporting the egg from the ovary to the uterus; fertilization of the egg by the spermatozoon generally takes place in the upper part of the tube.

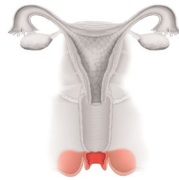

**vulva**

External female genital organs consisting mainly of the labia and the clitoris.