**diaphysis**

Elongated hollow central portion of the bone located between the metaphyses; it is made of compact tissue and encloses the medullary cavity.

metaphysis

Part of the bone between the epiphysis and the diaphysis; it contains the connecting cartilage enabling the bone to grow, and disappears at adulthood.

proximal epiphysis

Enlarged terminal part of the bone, nearest the center of the body, made of spongy tissue and articulating with neighboring bones.

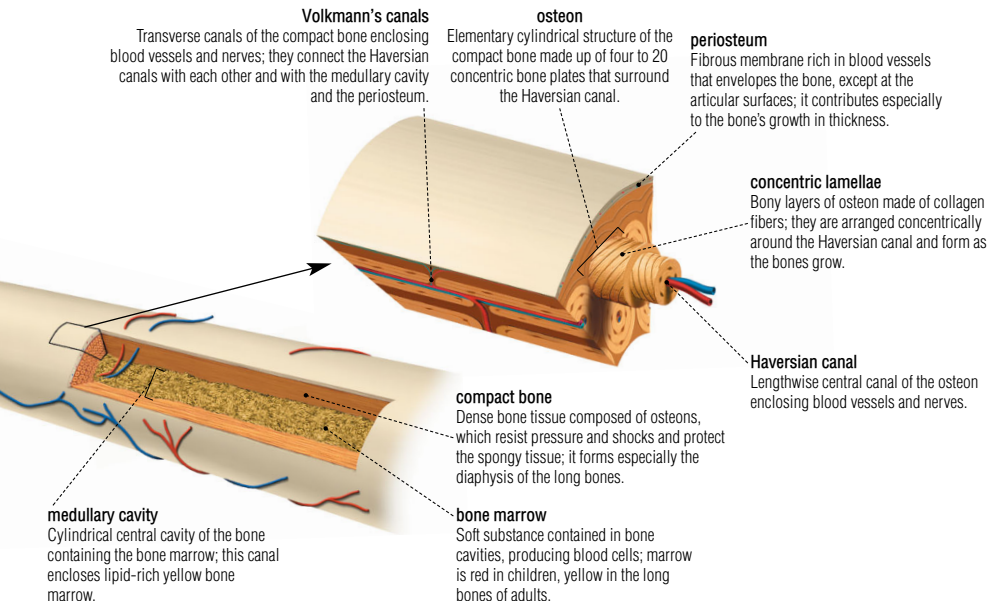

**Volkman's canals**

Transverse canals of the compact bone enclosing blood vessels and nerves; they connect the Haversian canals with each other and with the medullary cavity and the periosteum.

osteon

Elementary cylindrical structure of the compact bone made up of four to 20 concentric bone plates that surround the Haversian canal.

periosteum

Fibrous membrane rich in blood vessels that envelops the bone, except at the articular surfaces; it contributes especially to the bone's growth in thickness.

concentric lamellae

Bony layers of osteon made of collagen fibers; they are arranged concentrically around the Haversian canal and form as the bones grow.

Haversian canal

Lengthwise central canal of the osteon enclosing blood vessels and nerves.

compact bone

Dense bone tissue composed of osteons, which resist pressure and shocks and protect the spongy tissue; it forms especially the diaphysis of the long bones.

bone marrow

Soft substance contained in bone cavities, producing blood cells; marrow is red in children, yellow in the long bones of adults.

medullary cavity

Cylindrical central cavity of the bone containing the bone marrow; this canal encloses lipid-rich yellow bone marrow.