



The cochlea and semicircular canals of the inner ear



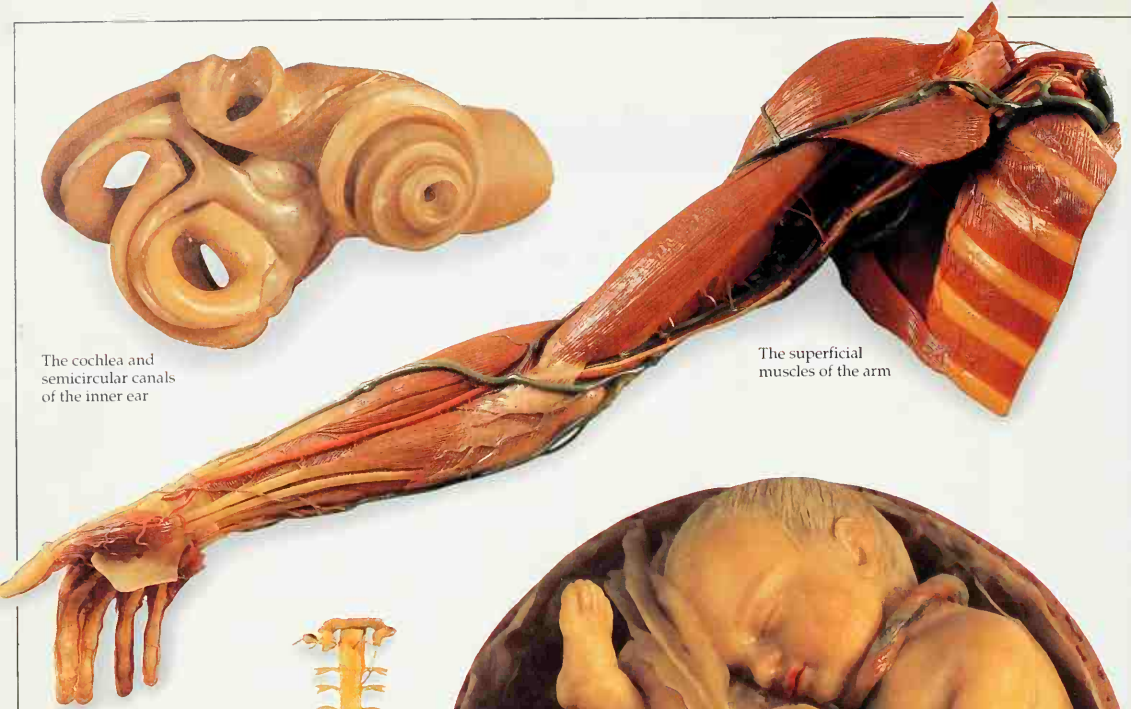

The superficial muscles of the arm



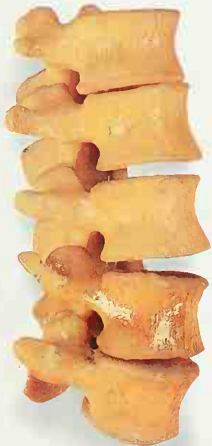

Five lumbar vertebrae



The spinal cord



Twin fetuses, each in their own amniotic sac in the uterus



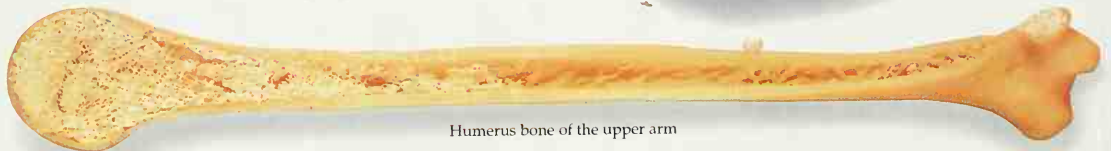

Humerus bone of the upper arm