Tuberculosis Detection Report



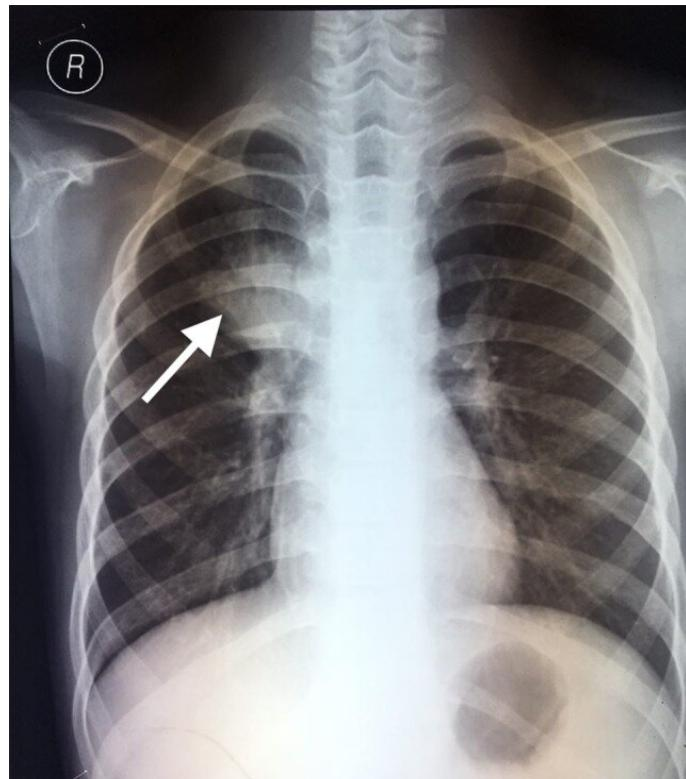

Patient/User: aadi

File: Chest-x-ray-showed-signs-of-tuberculosis-lymphadenopathy-on-the-right-supra-hilar.png

TB Probability: 11.49%

Normal Probability: 88.51%

Normal Chest X-ray

Analysis Time: 2025-11-04 22:50:28