

SHRI HEMKUND INSTITUTE OF RADIOLOGY & IMAGING

MRI AI Diagnostic Report (Fine-Tuned Xception | Transfer Learning)



Name : Ravi Tejash

Age : 66

Date : 05-01-2026

PITUITARY GLAND CANCER DETECTED

Confidence: 99.96%

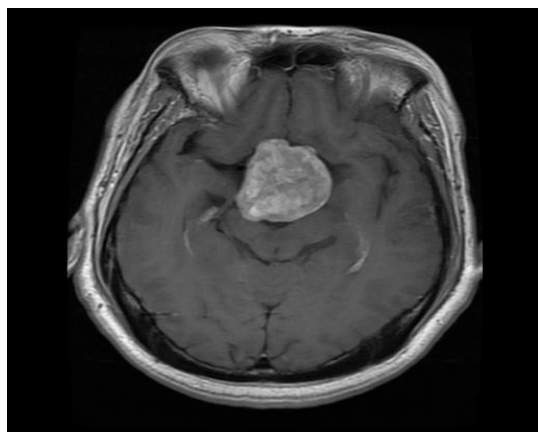

Uploaded MRI : Pituitary

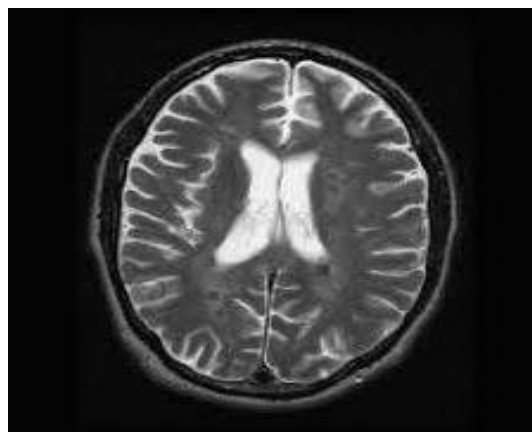

Reference MRI

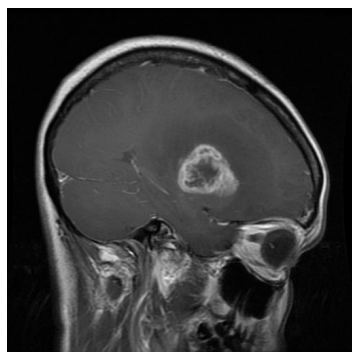

Glioma

Confidence: 0.00%

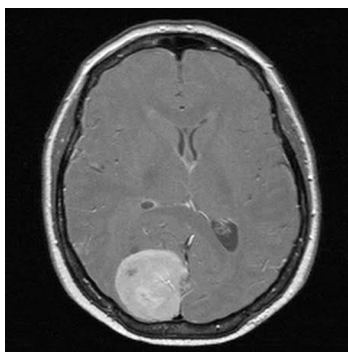

Meningioma

Confidence: 0.04%

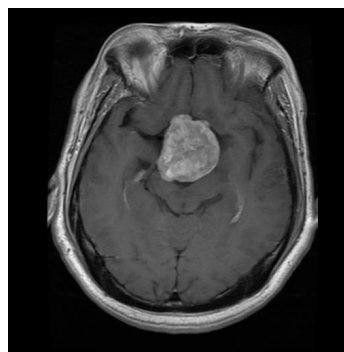

Pituitary

Confidence: 99.96%

Scan my QR code to see my other Projects

Developed under the Guidance of Dr. Vishwas Mishra Sir (Rolls-Royce)