Chest X-ray Images

Atelectasis



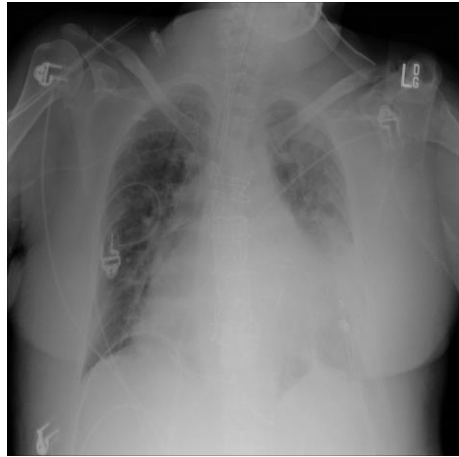

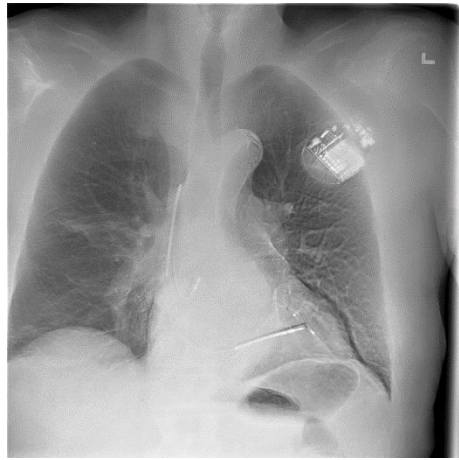

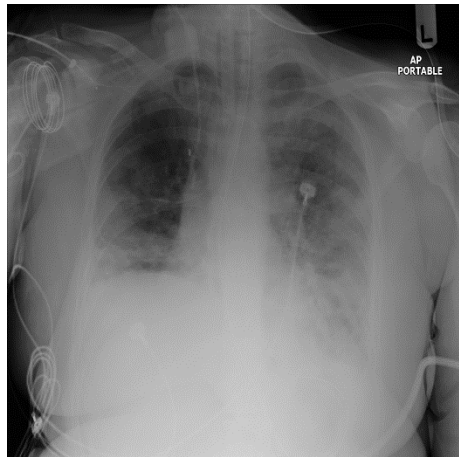

Cardiomegaly



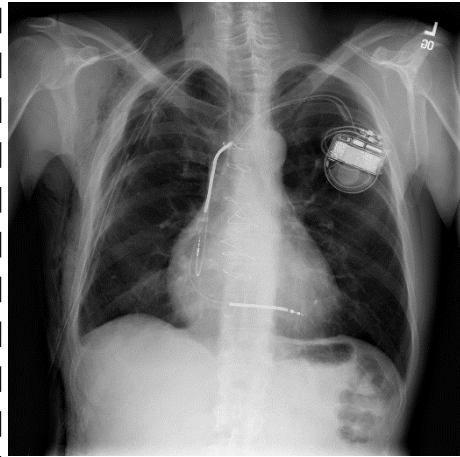

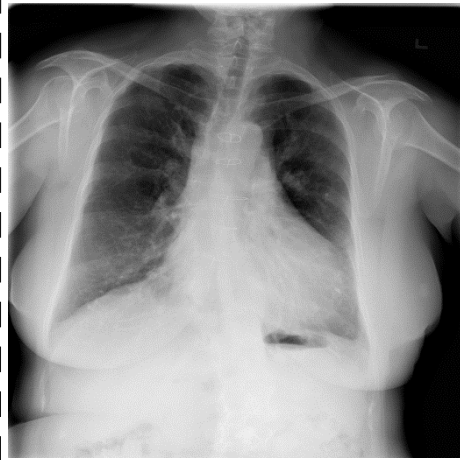

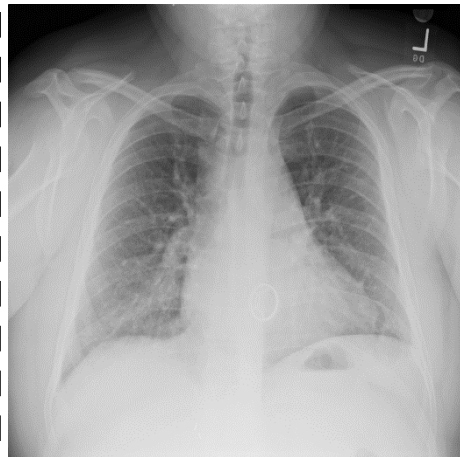

Effusion



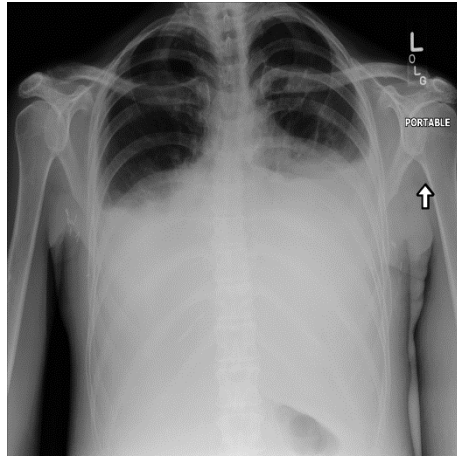

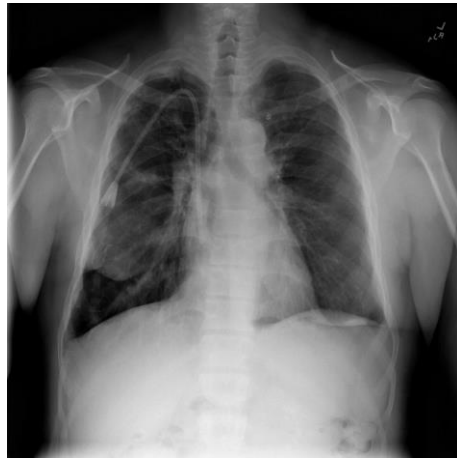

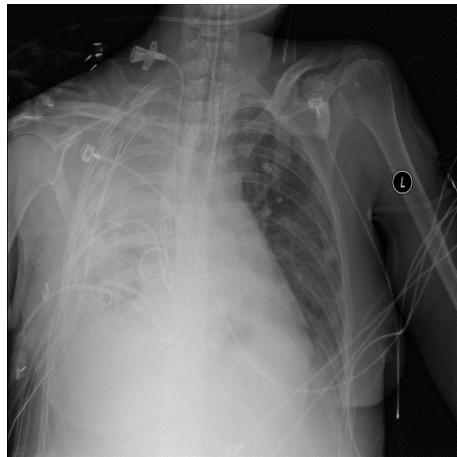

Infiltration



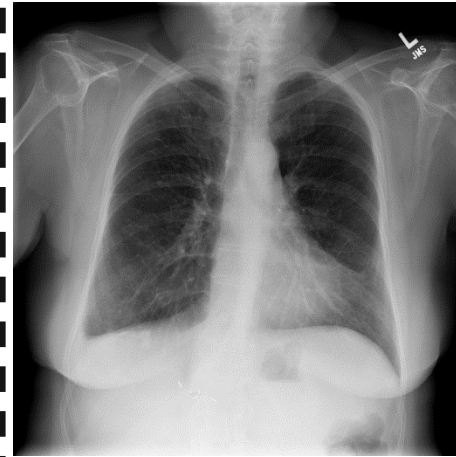

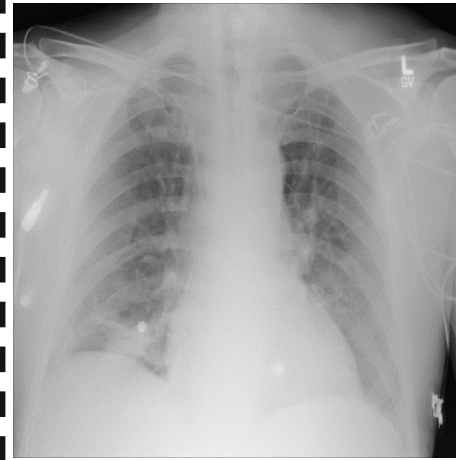

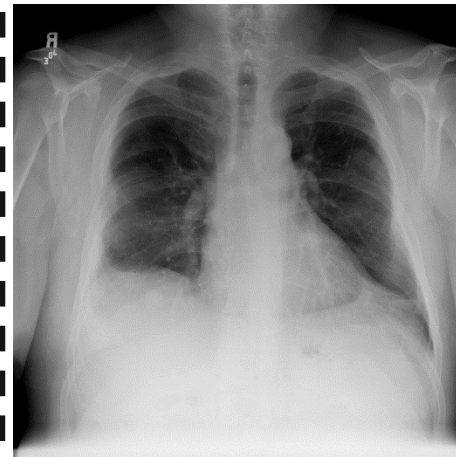

Mass



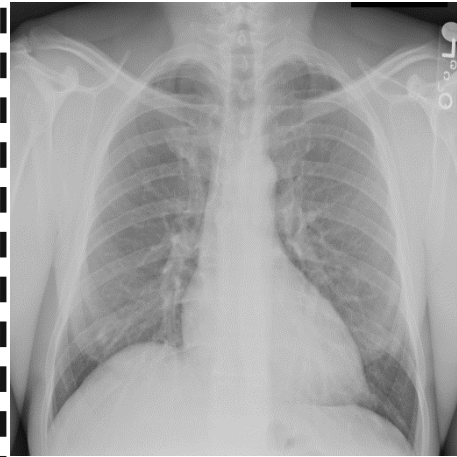

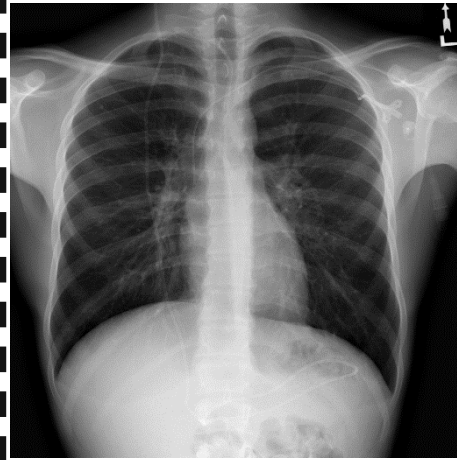

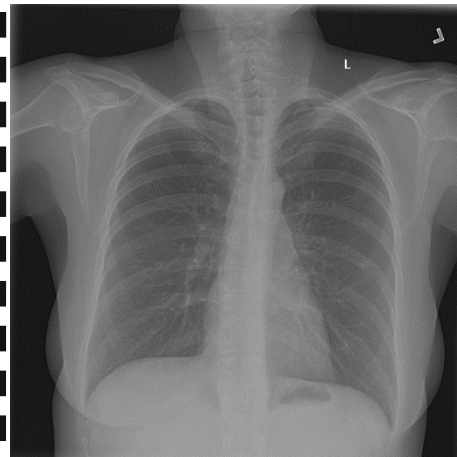

Nodule



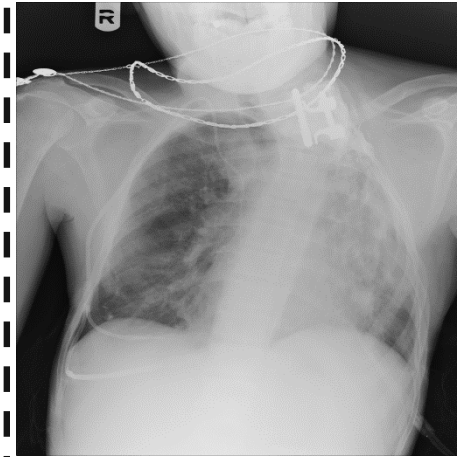

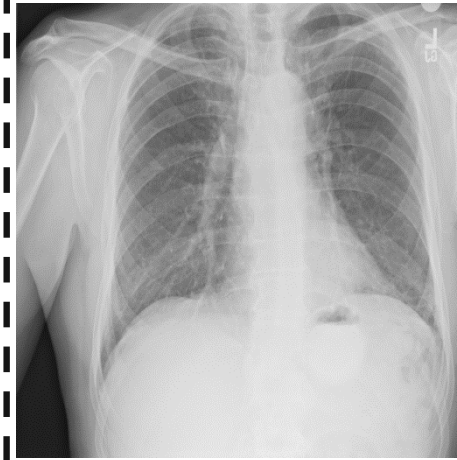

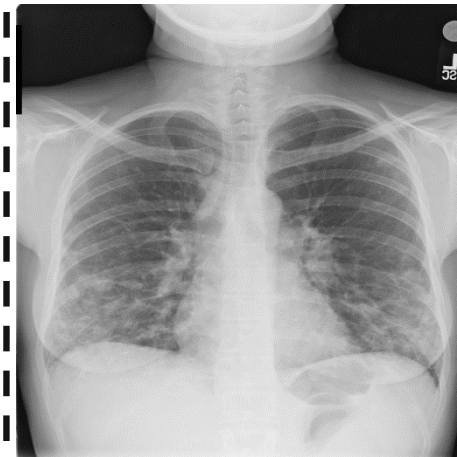

Pneumothorax

