【D 問題】

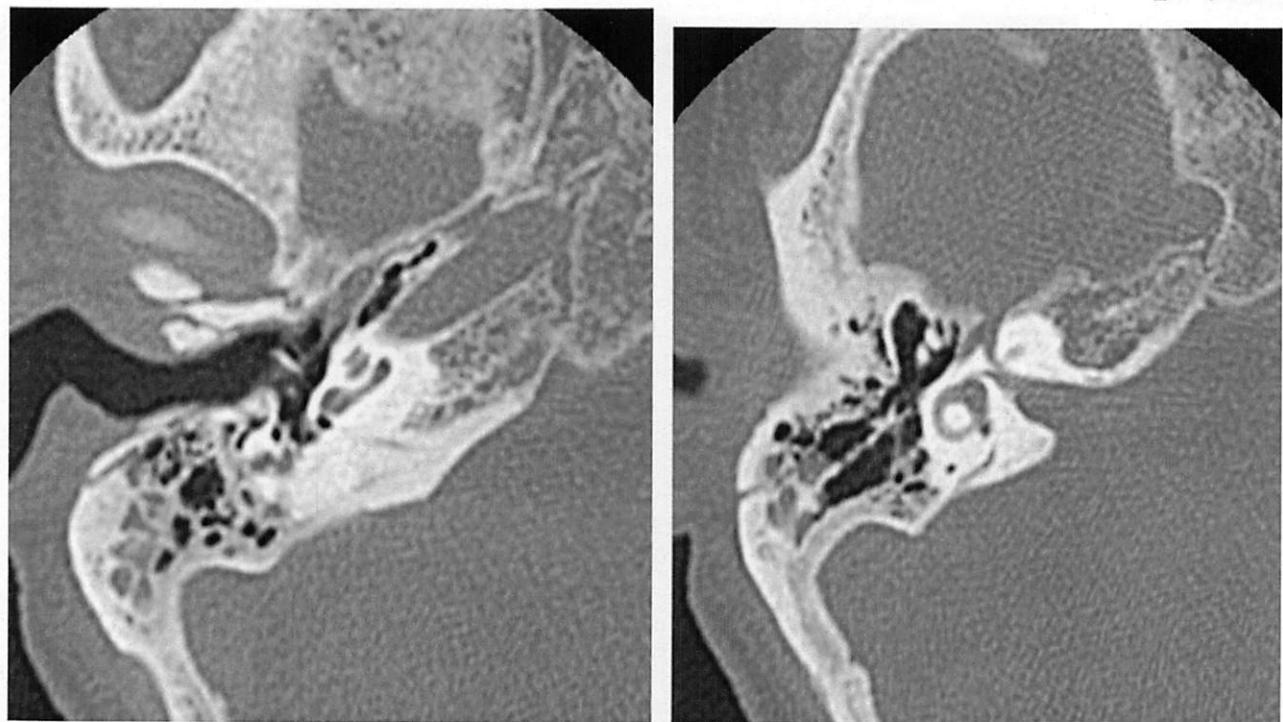

設問 17

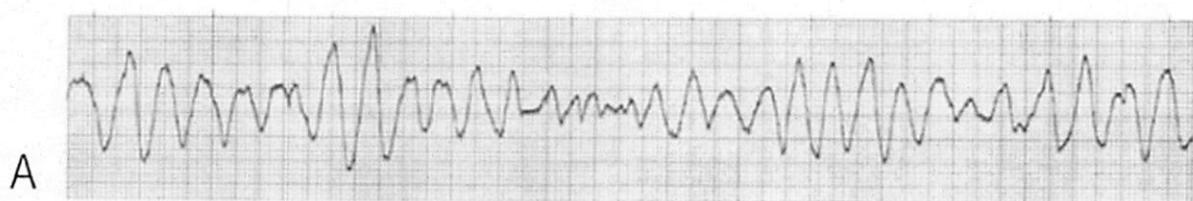

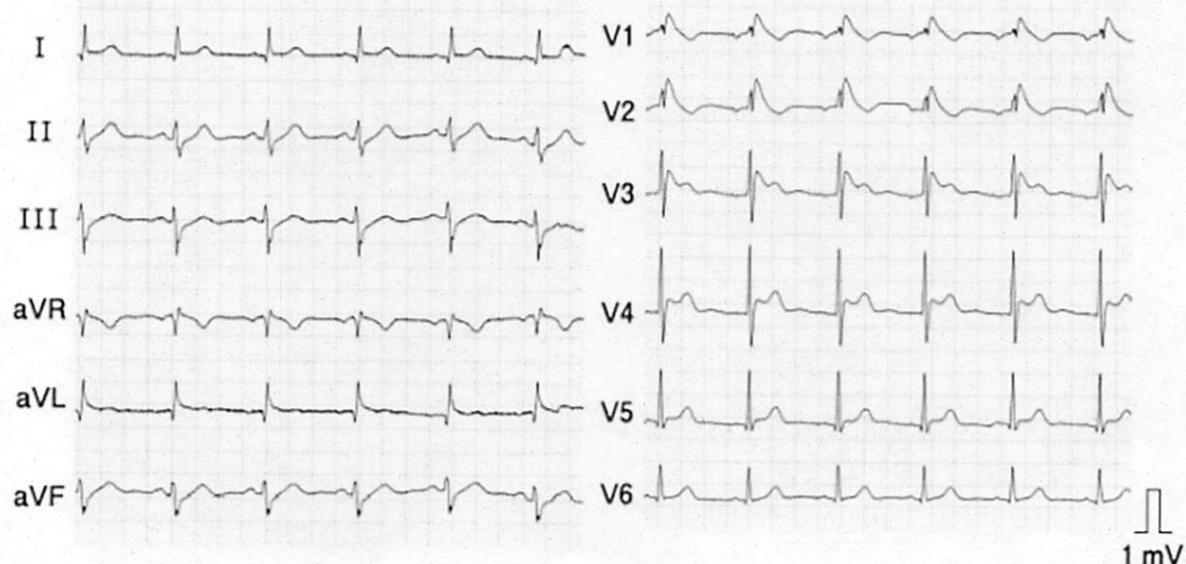

記録速度 25 mm/sec

設問 18

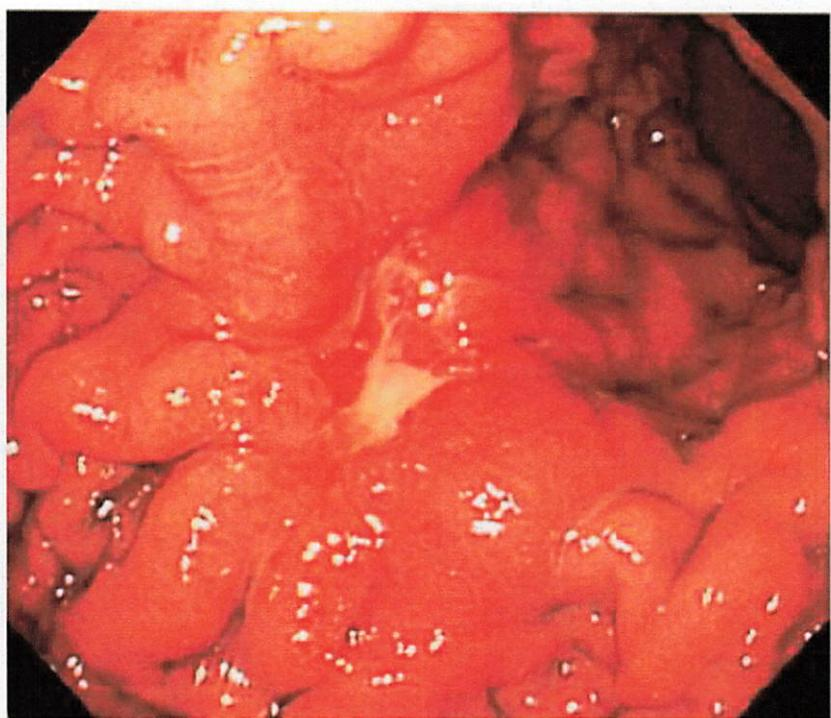

A

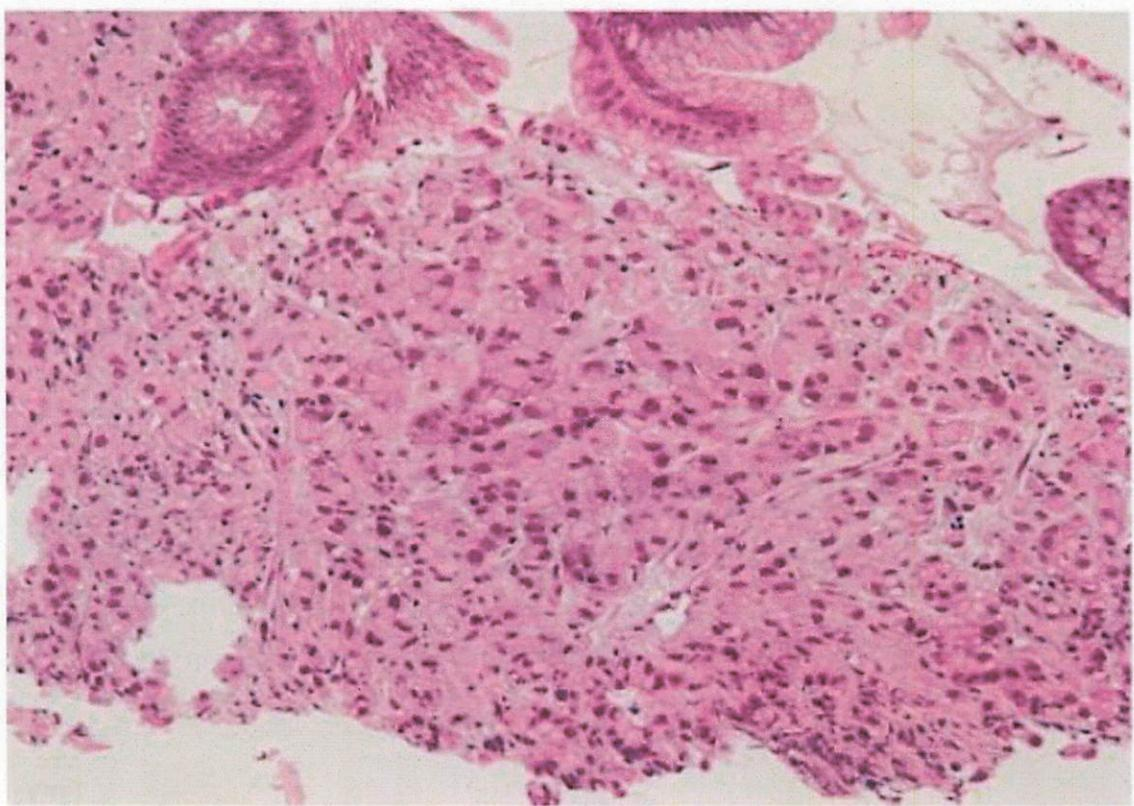

B

設問 19



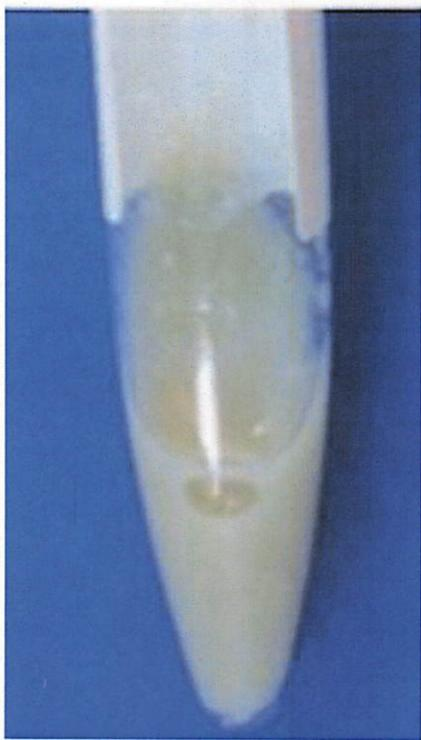

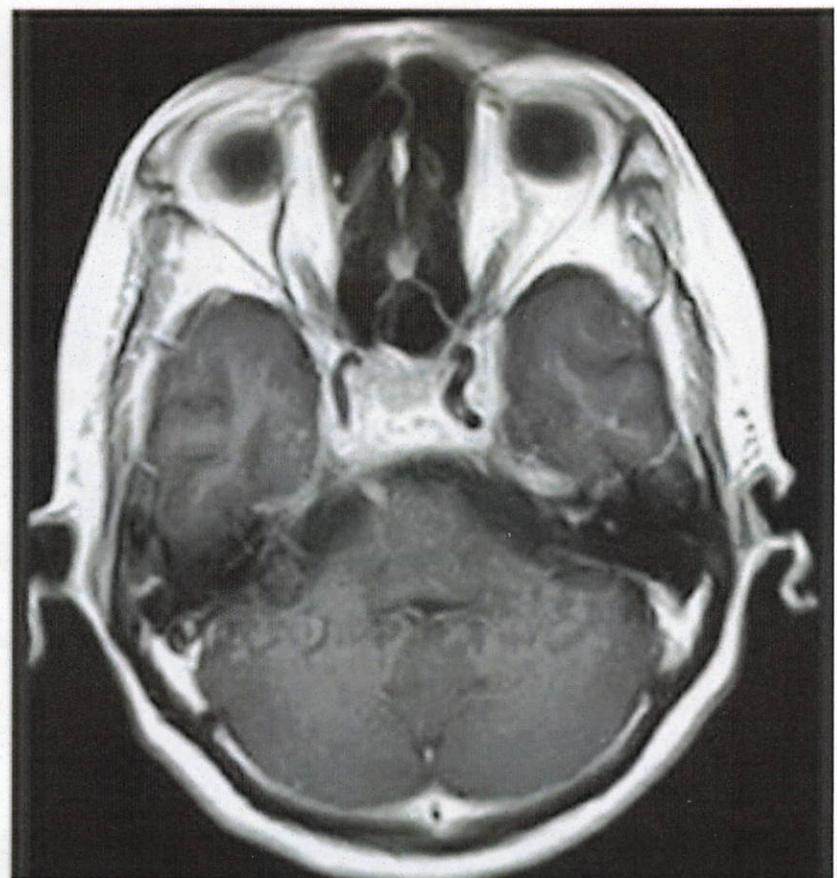

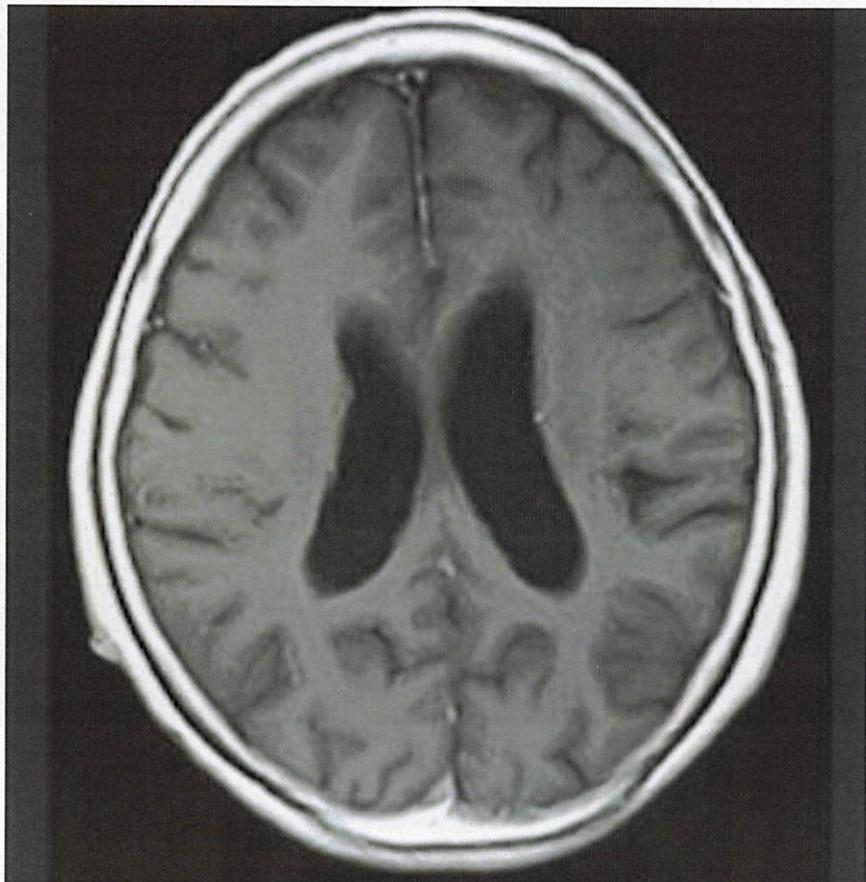

設問 23



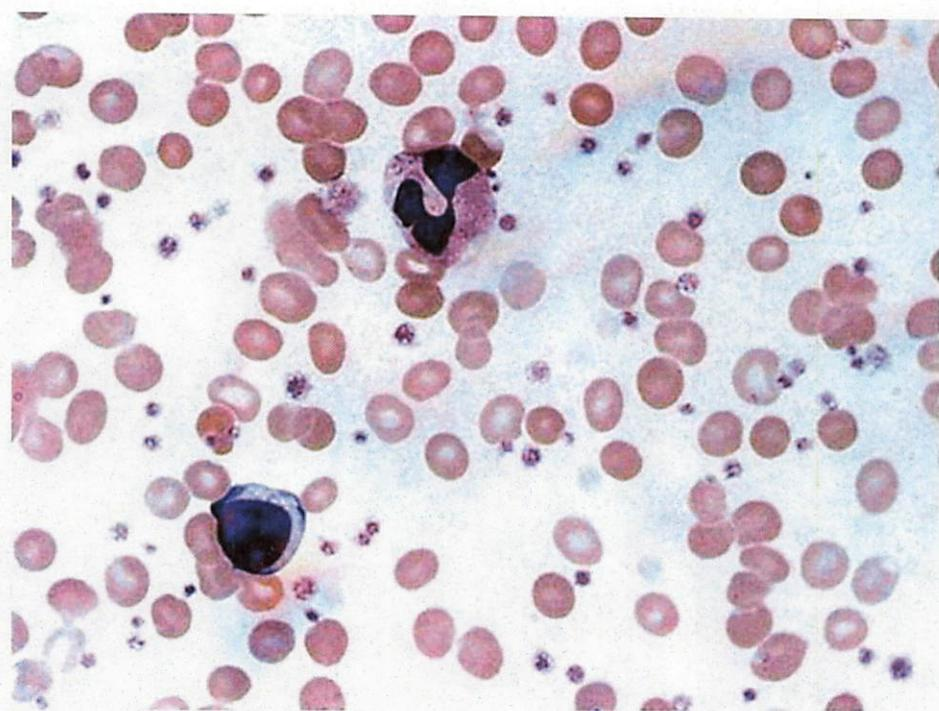

設問 24



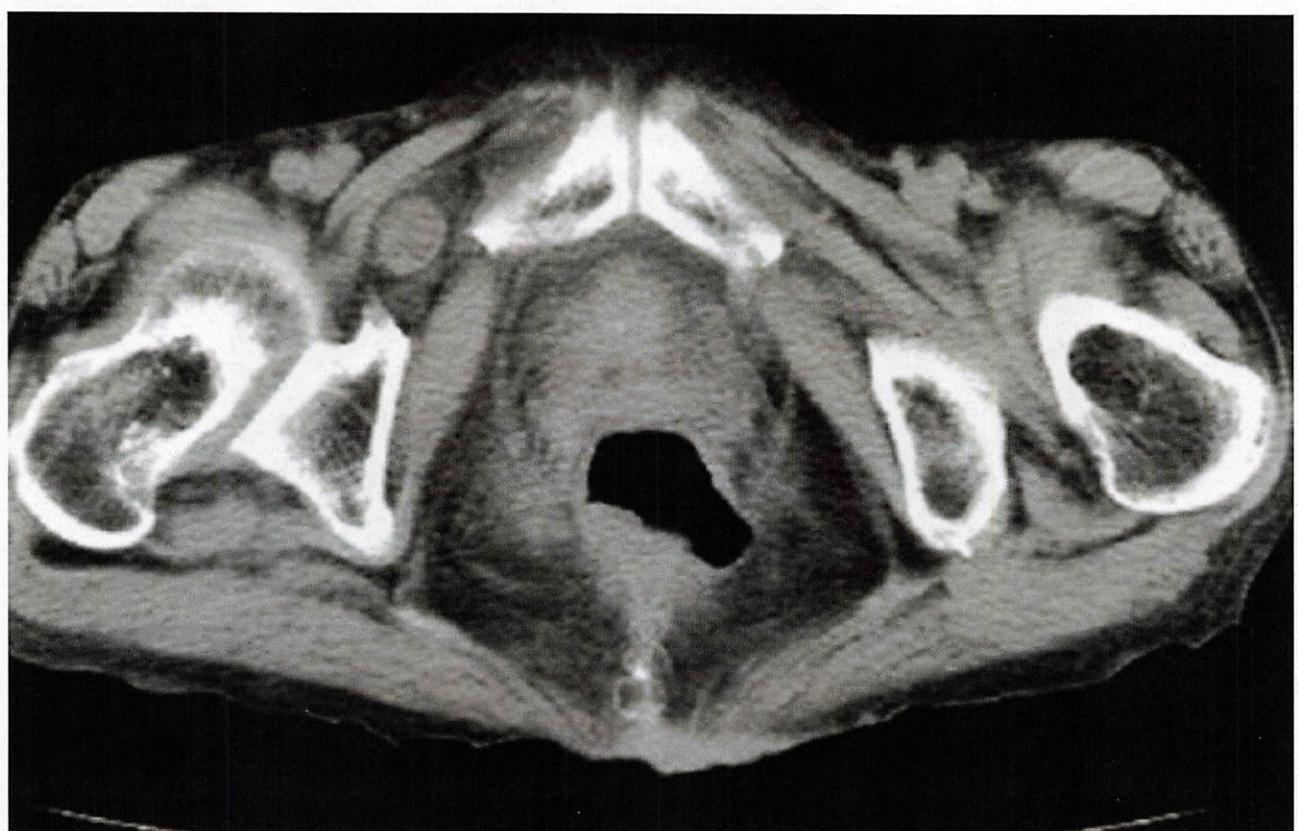

設問 25



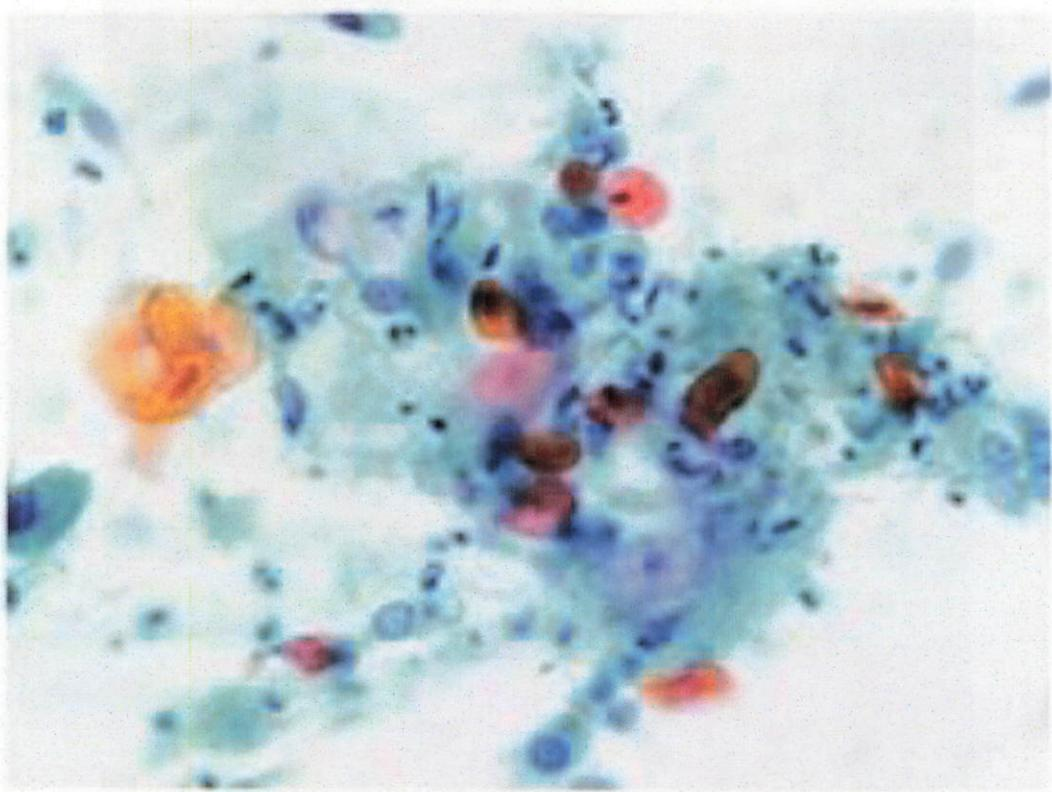

設問 27



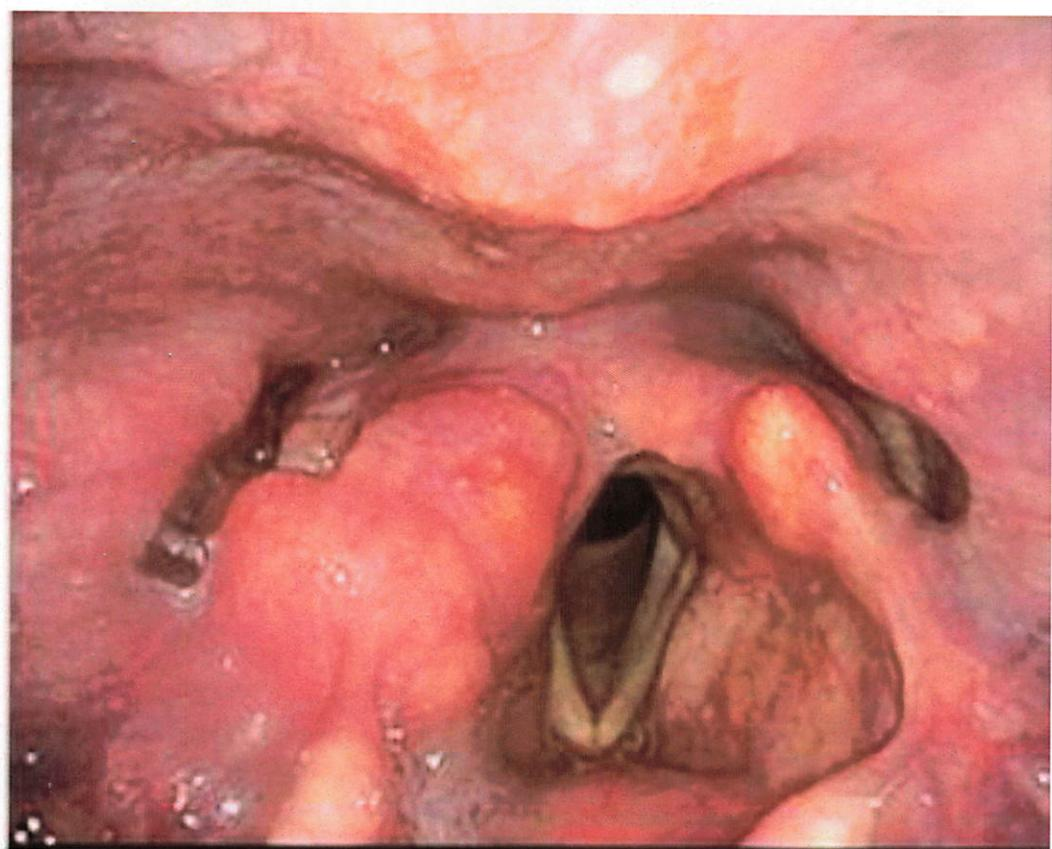

設問 28



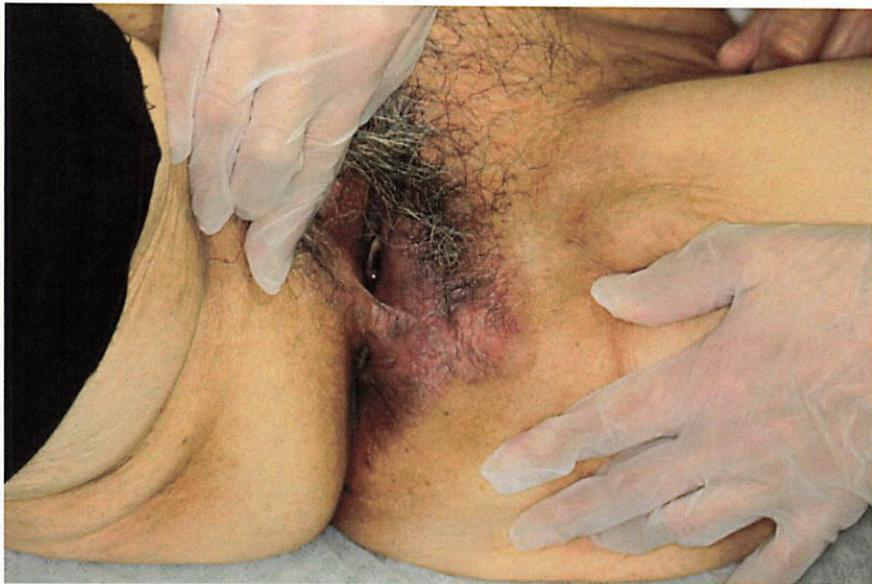

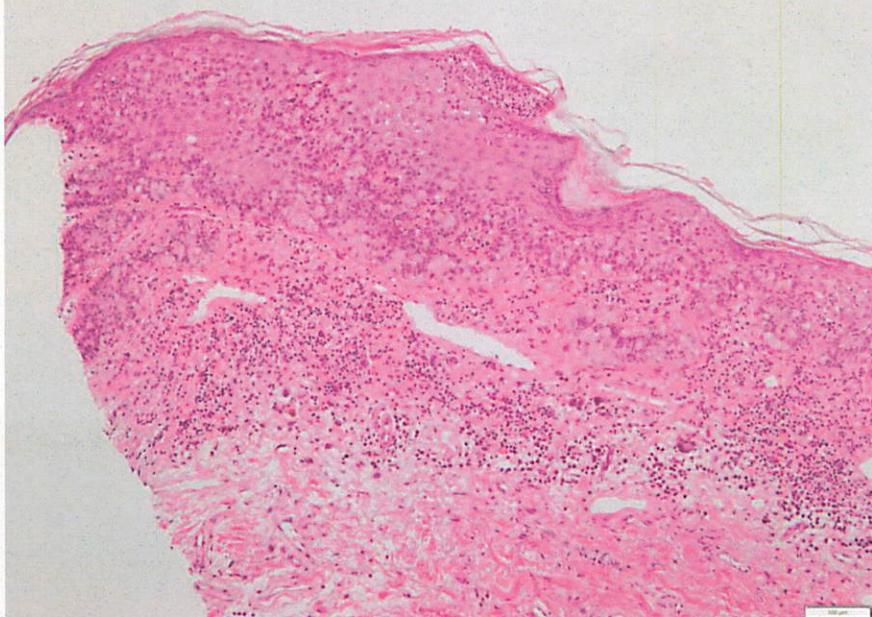

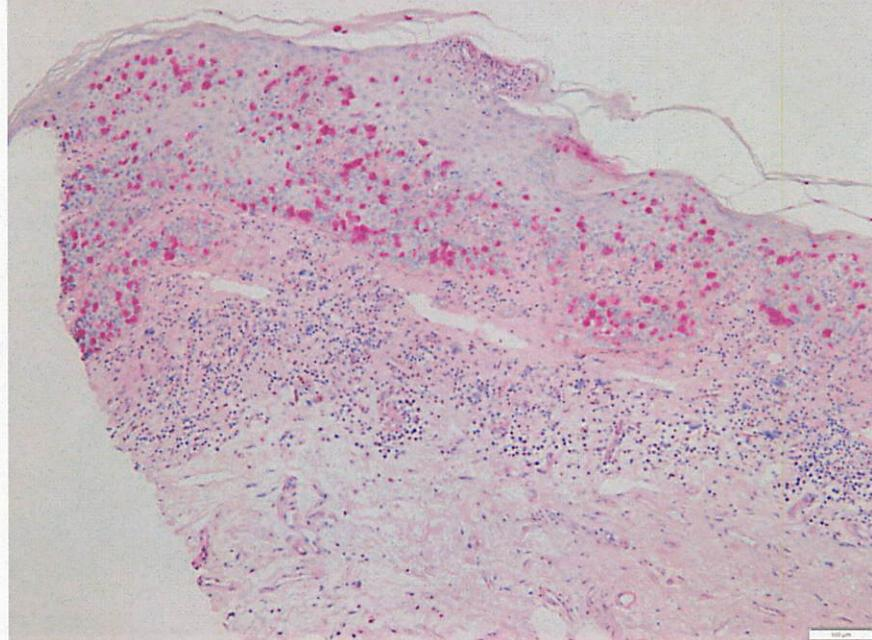

設問 31



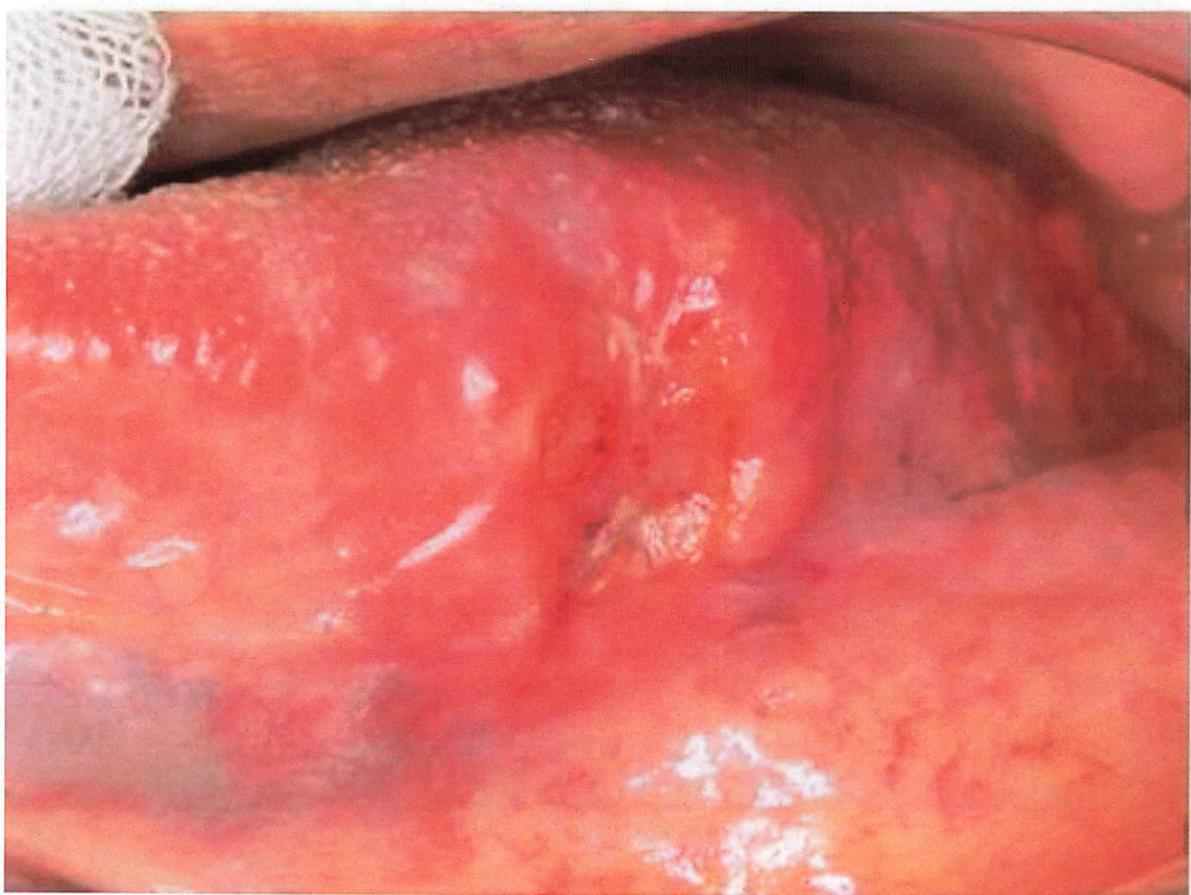

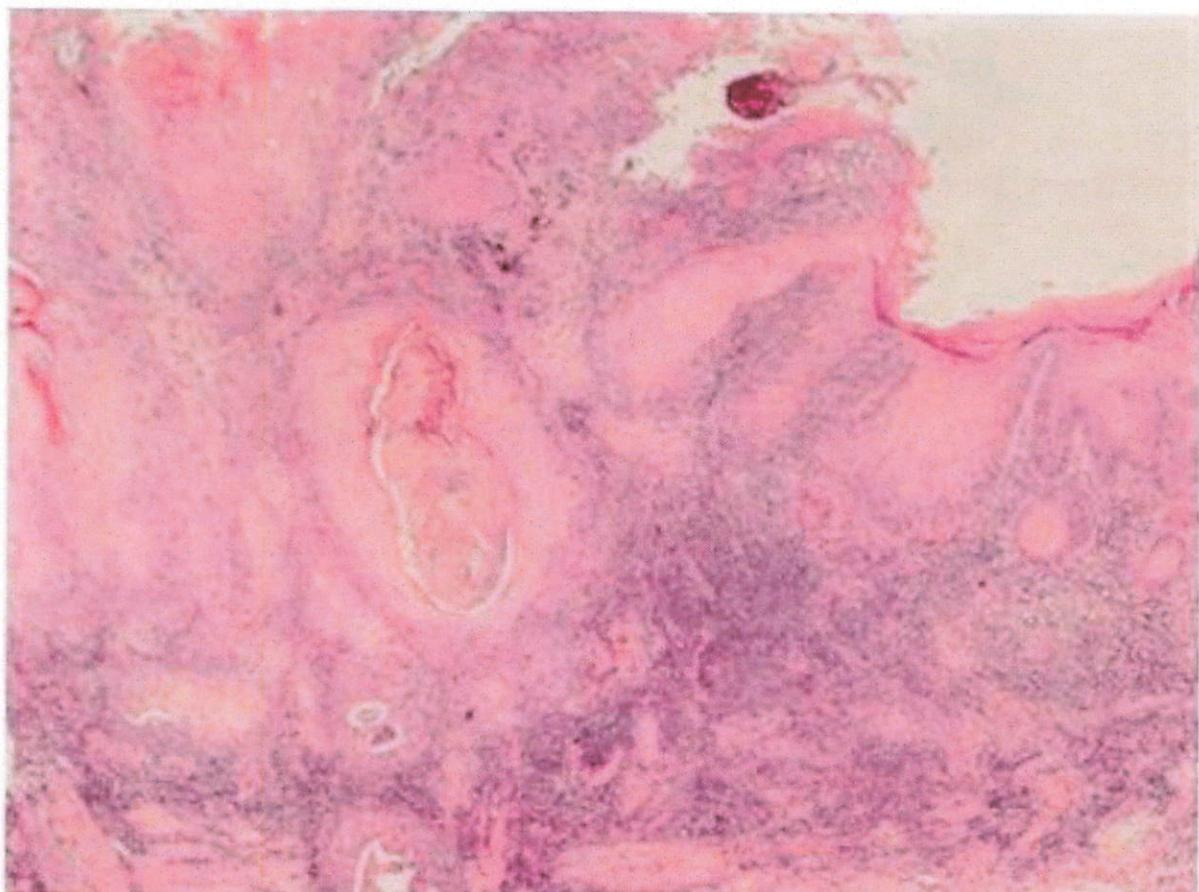

設問 32



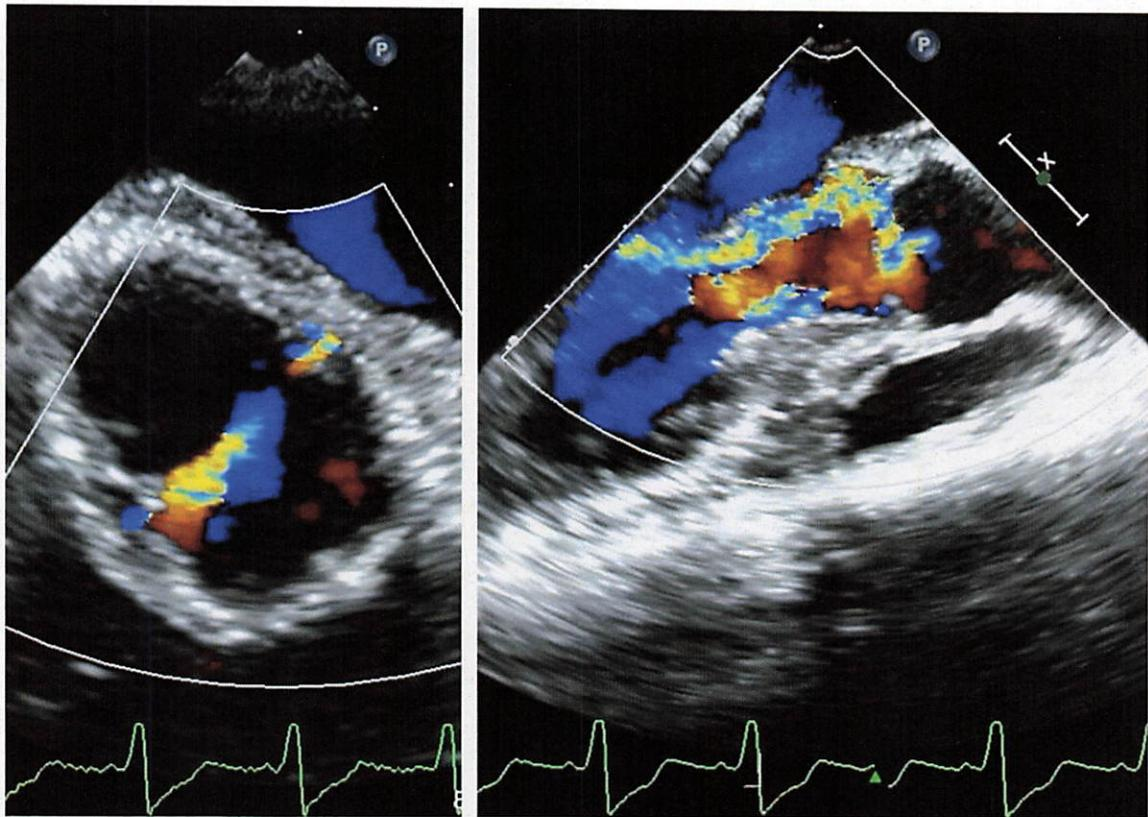

設問 33



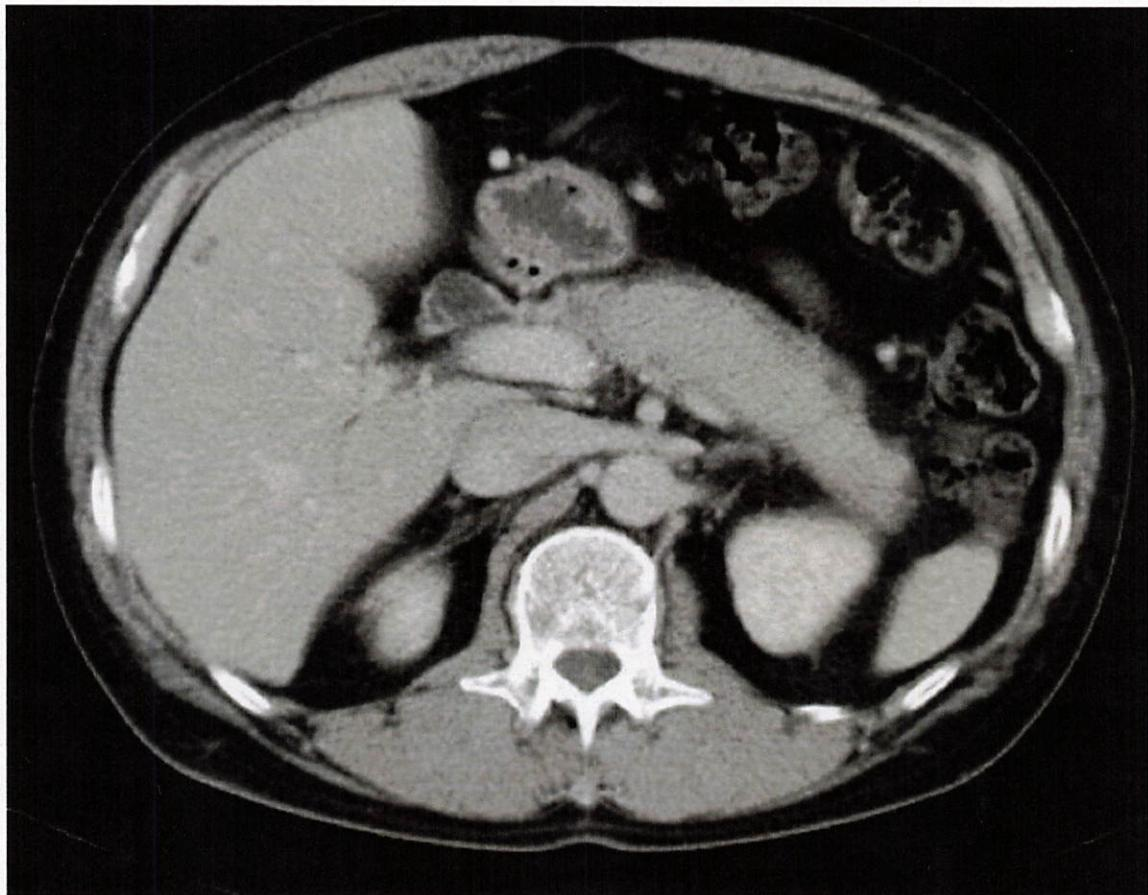

設問 34



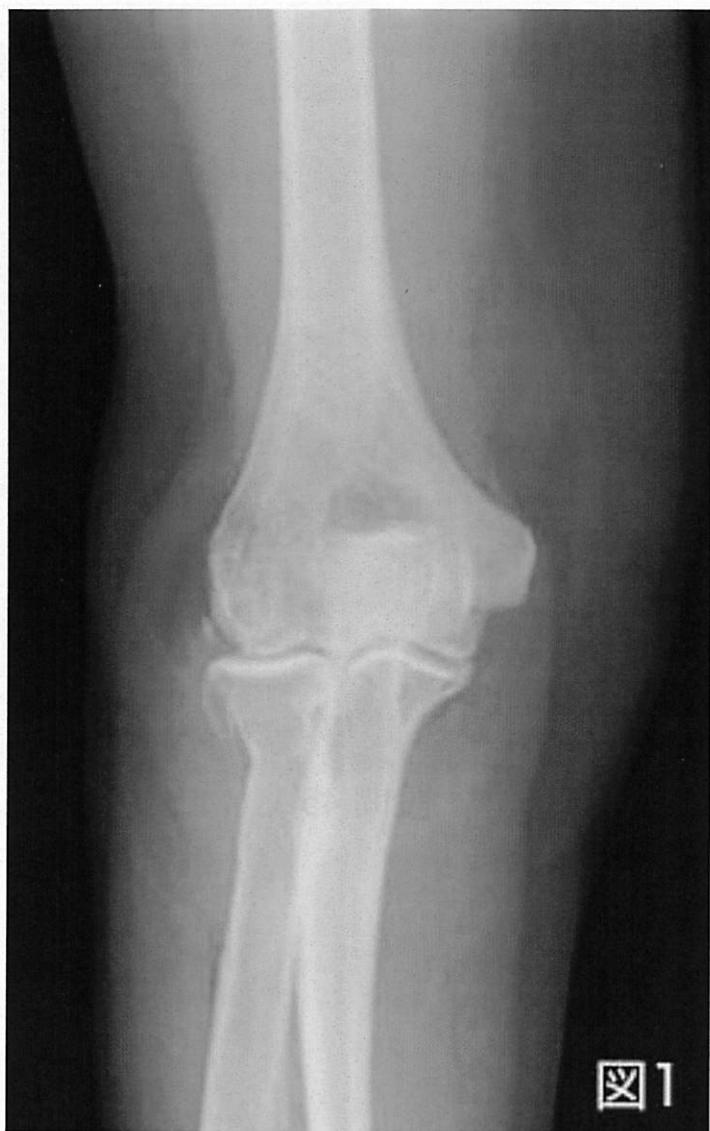

図1



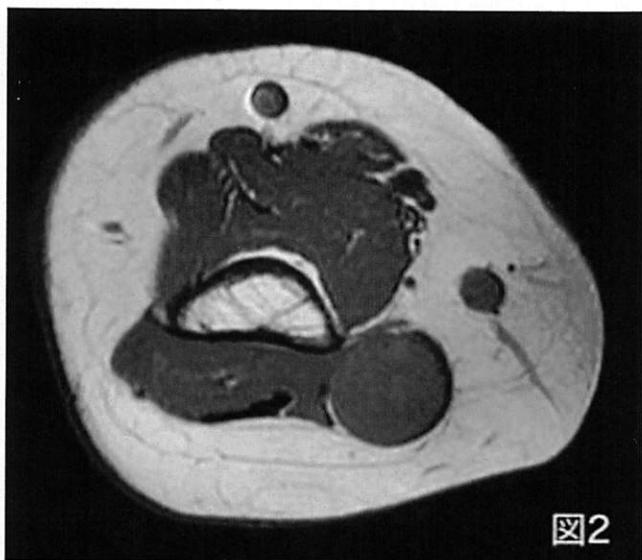

図2

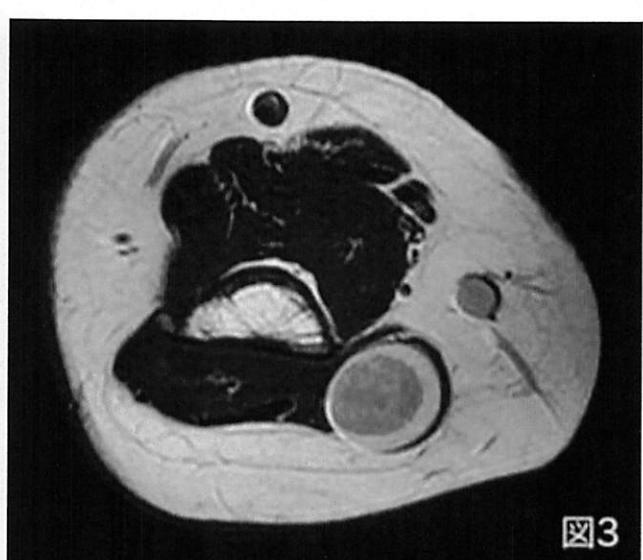

図3

設問 37



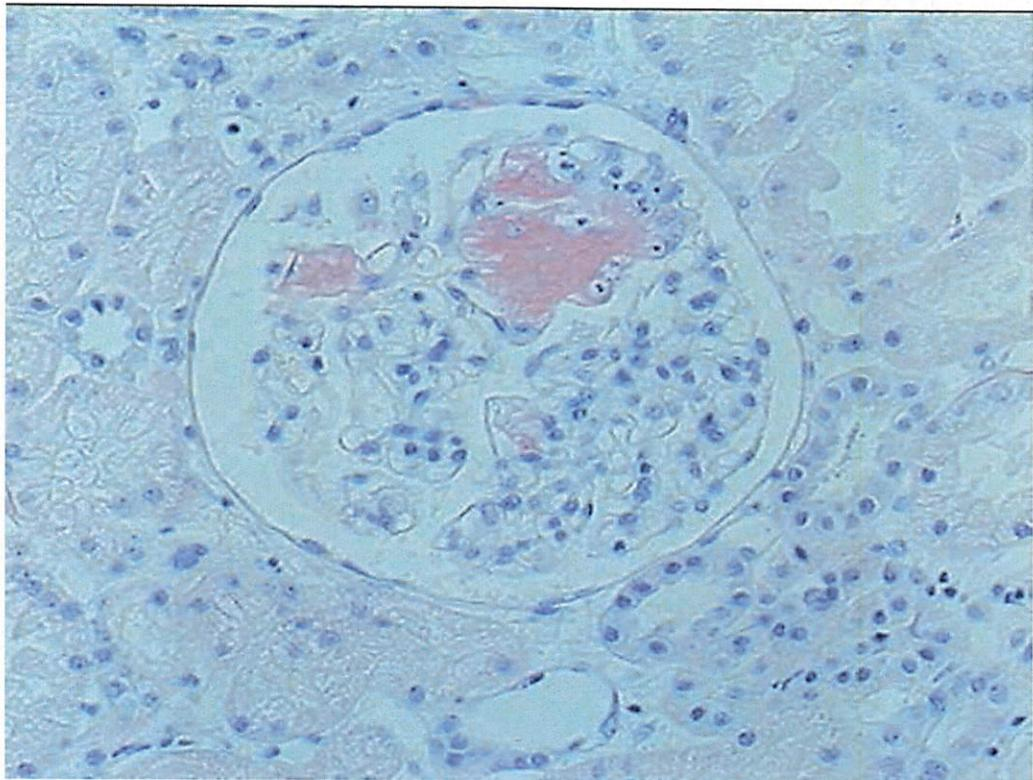

設問 45



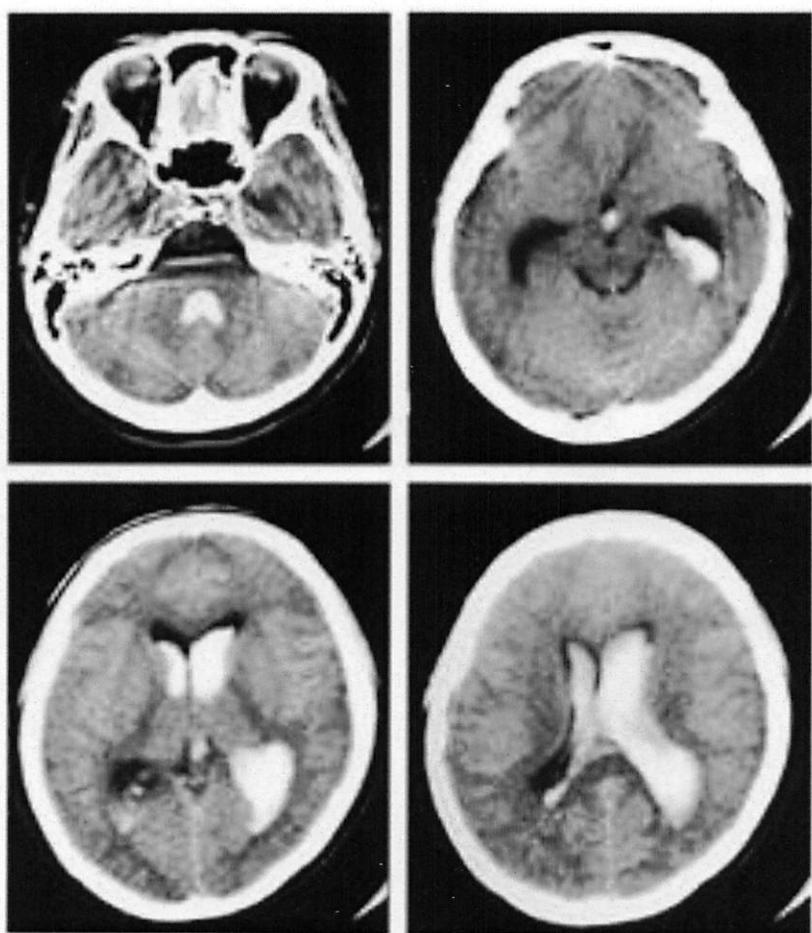

A

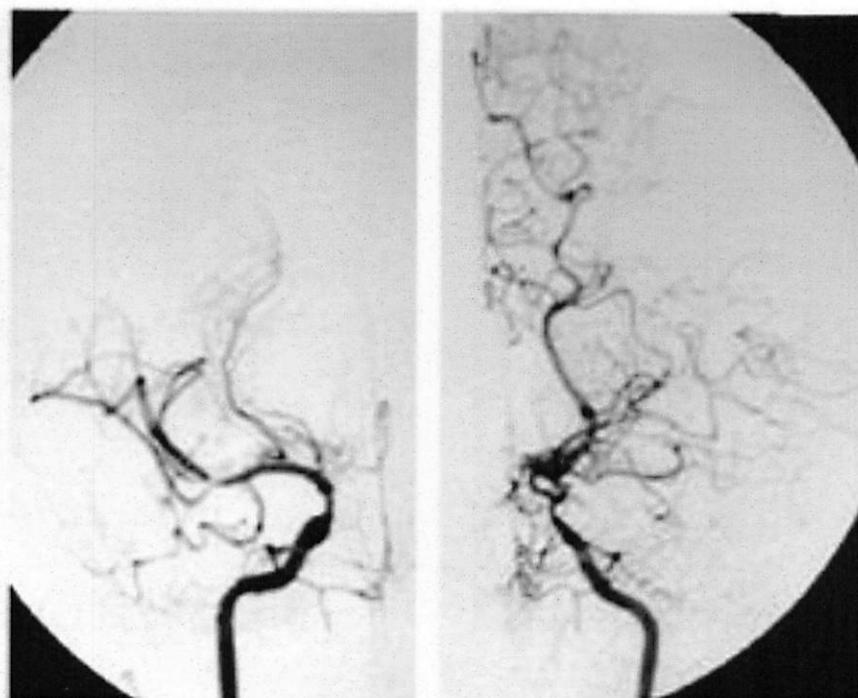

B

設問 47



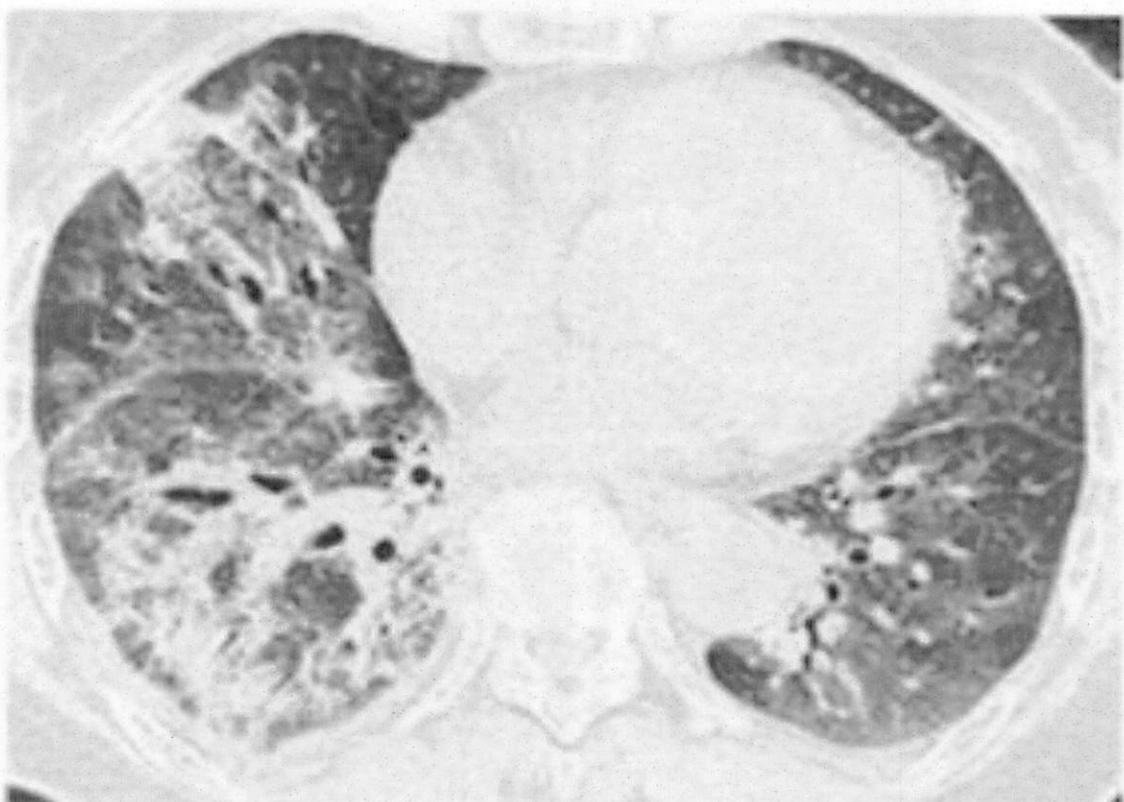

設問 50

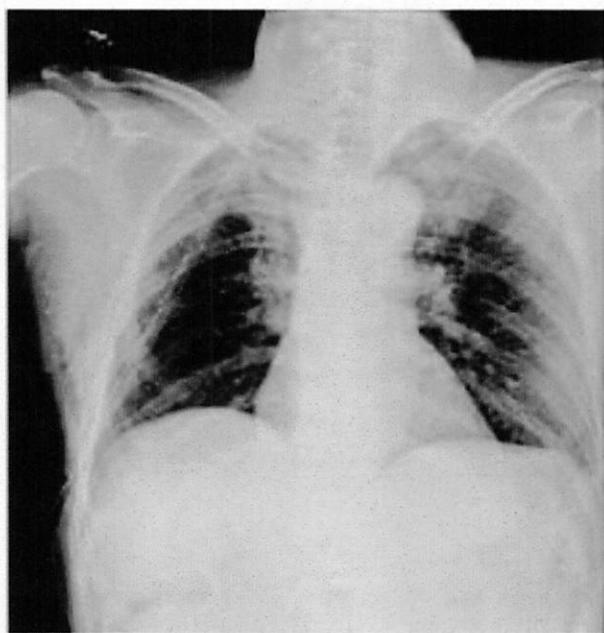

手術直後(仰臥位像) A



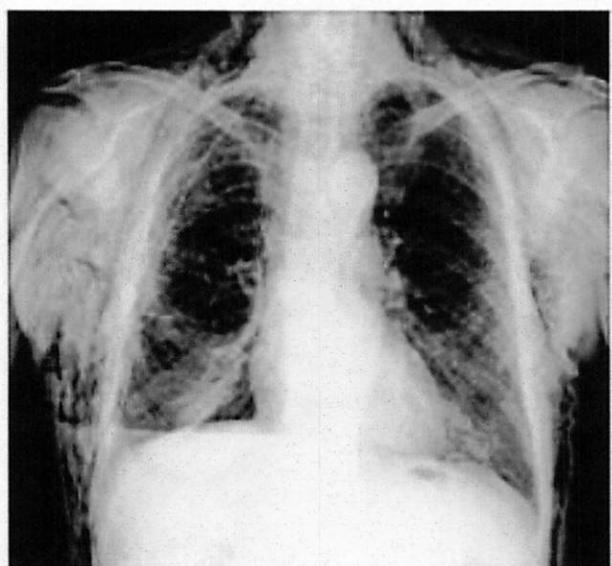

術後 3 日目(立位像) B

設問 51



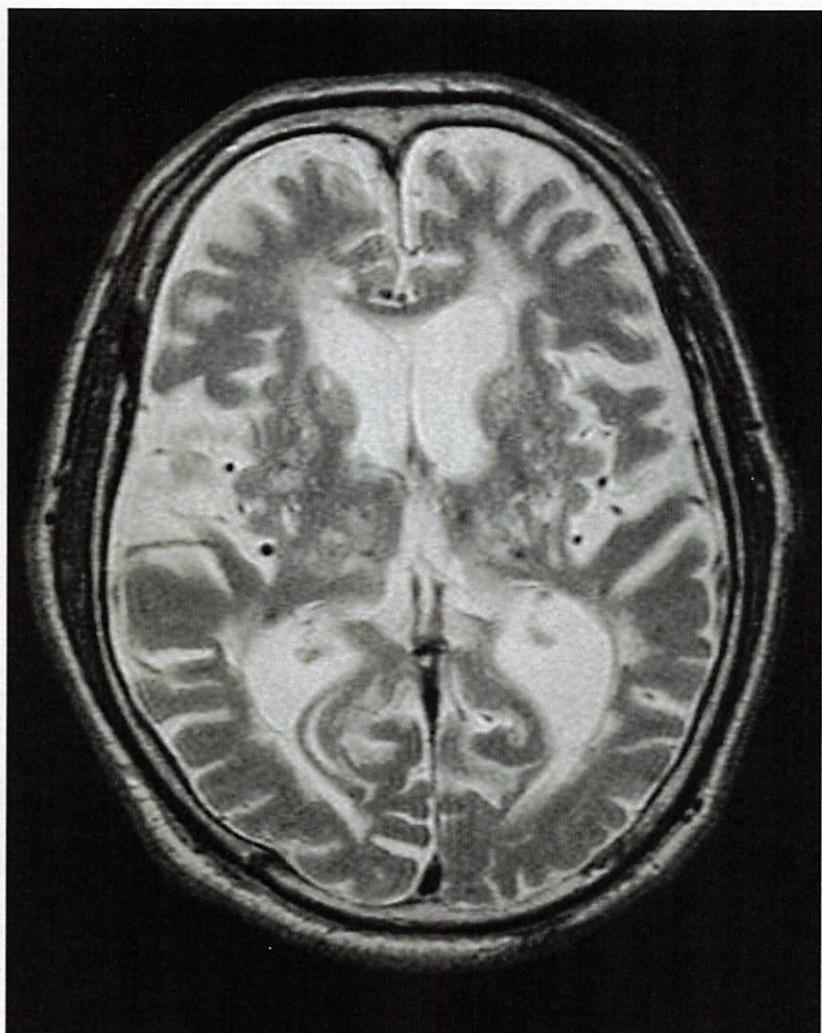

右

左



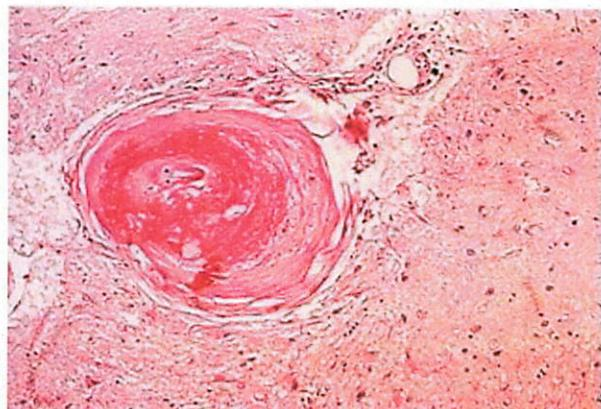

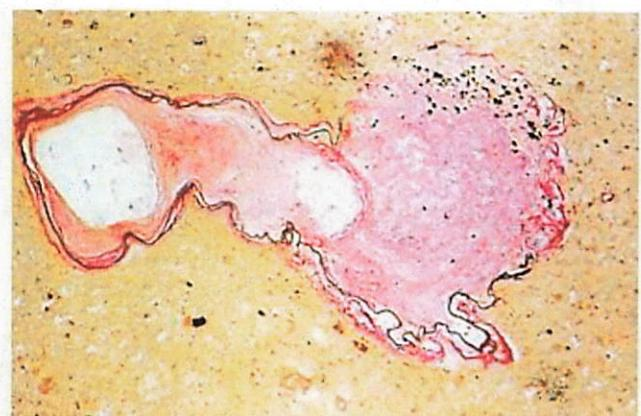

設問 52

図1

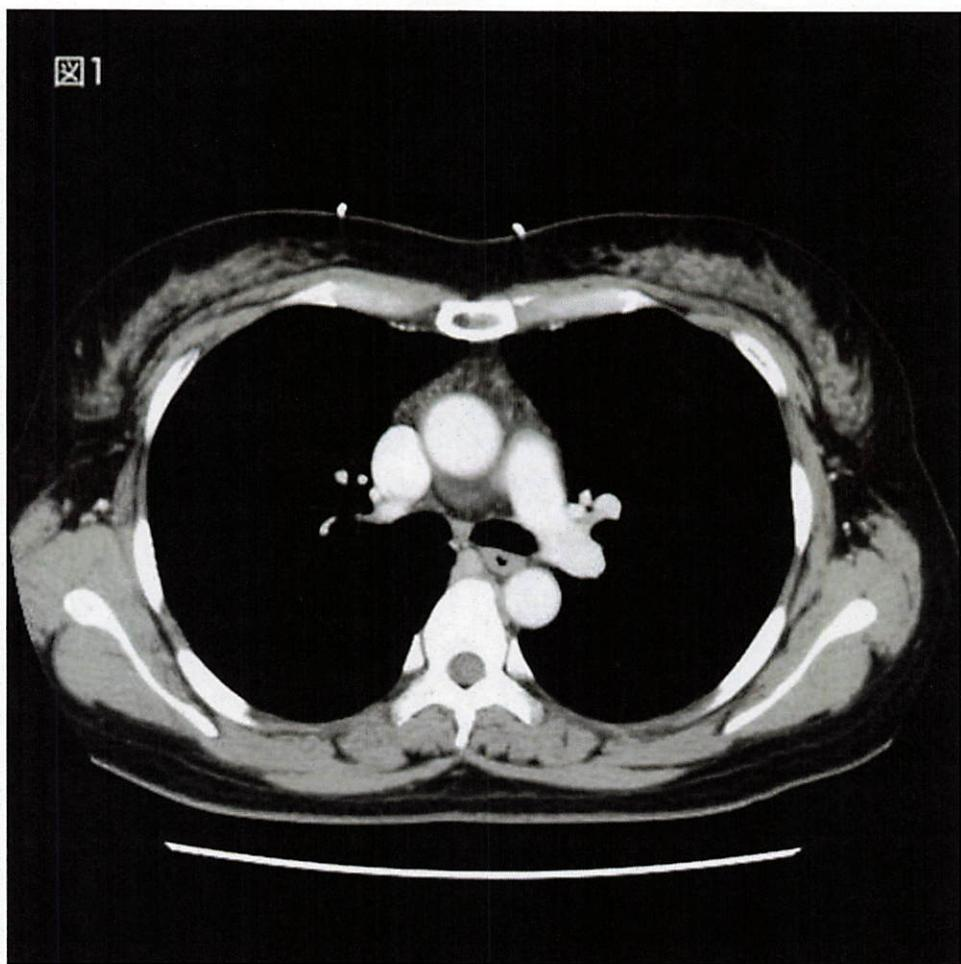

図2



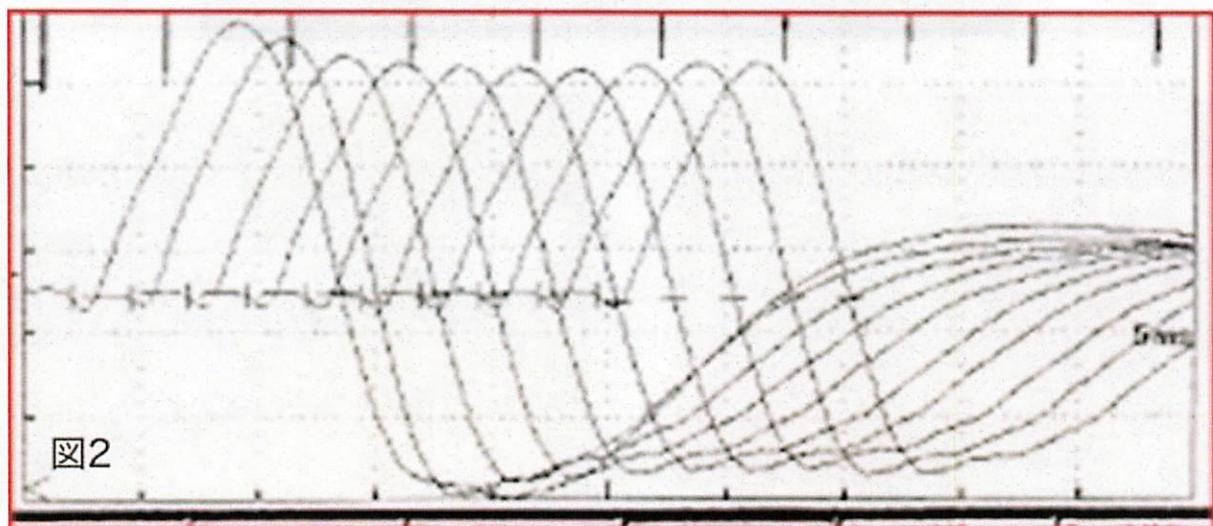

設問 54



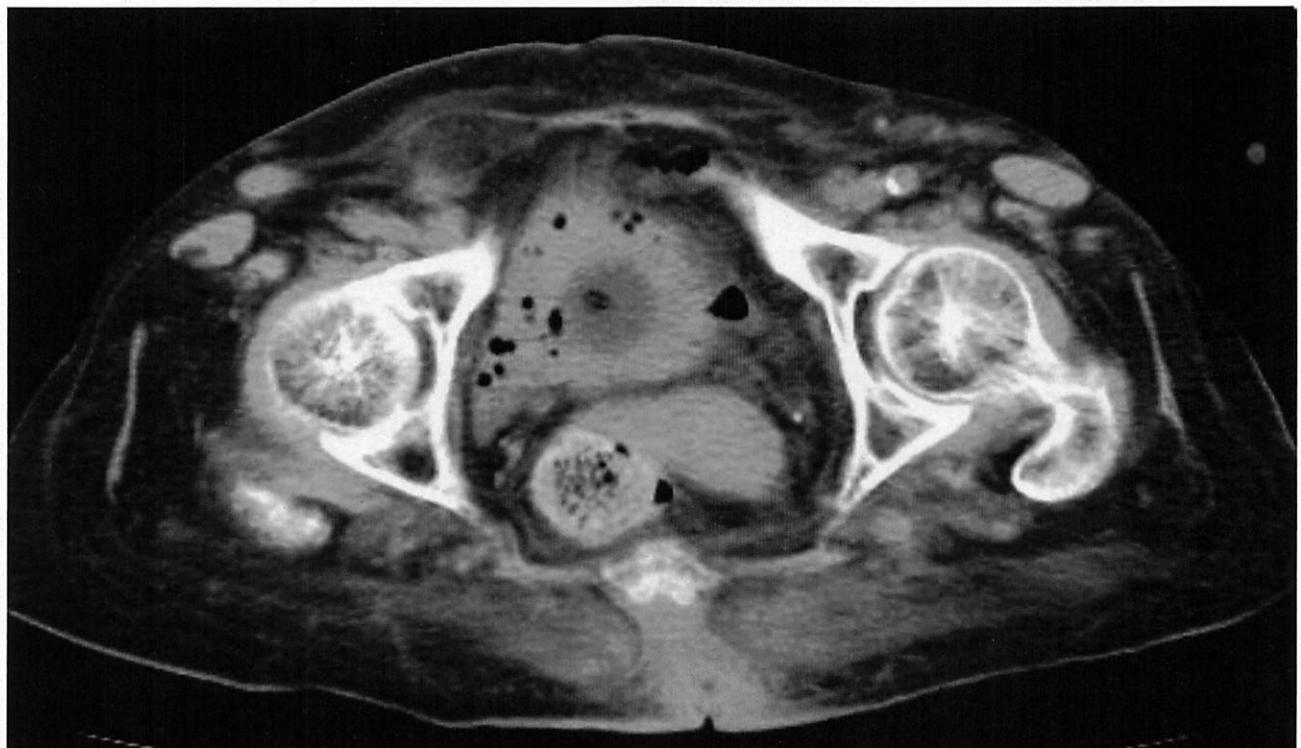

設問 56

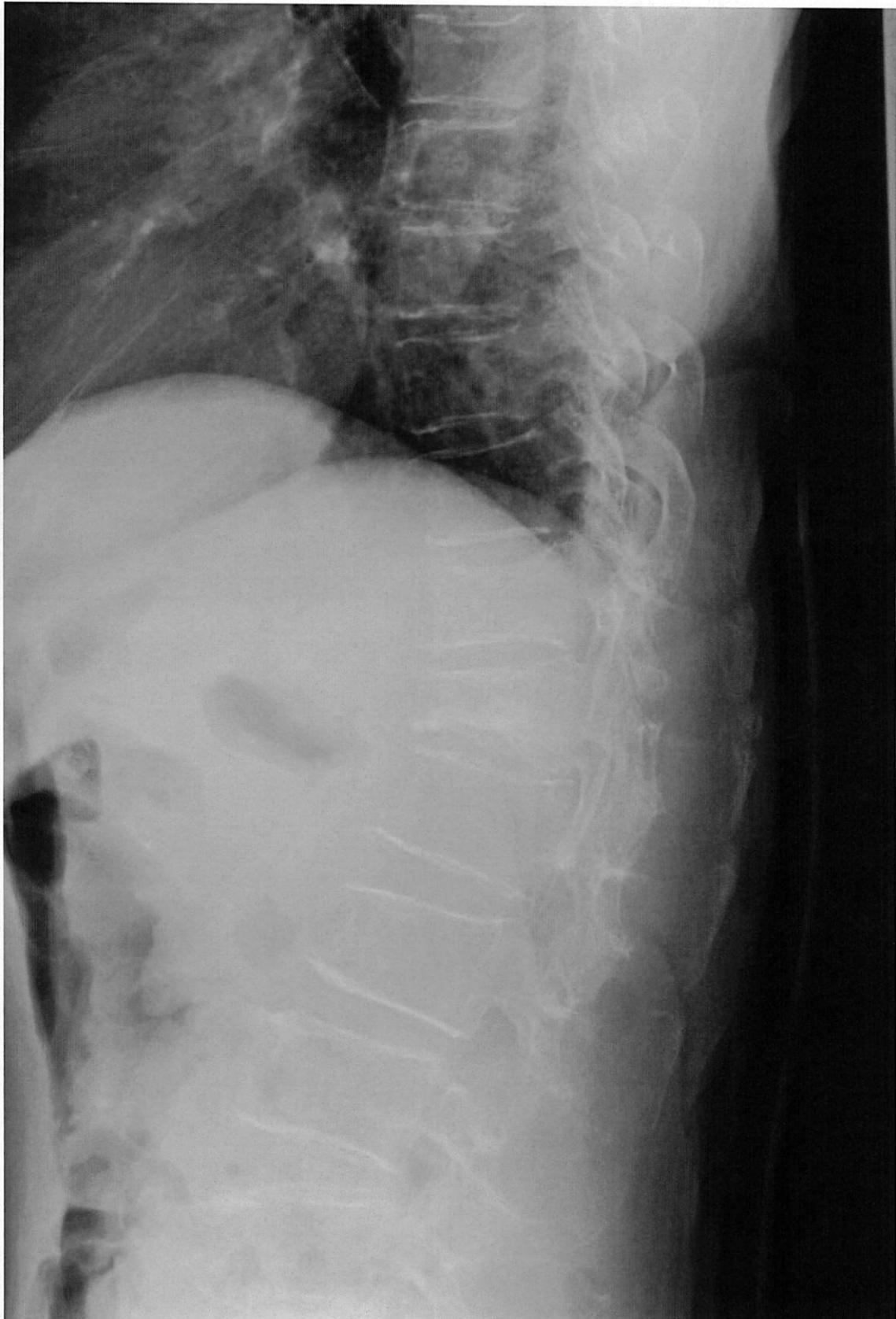

設問 60



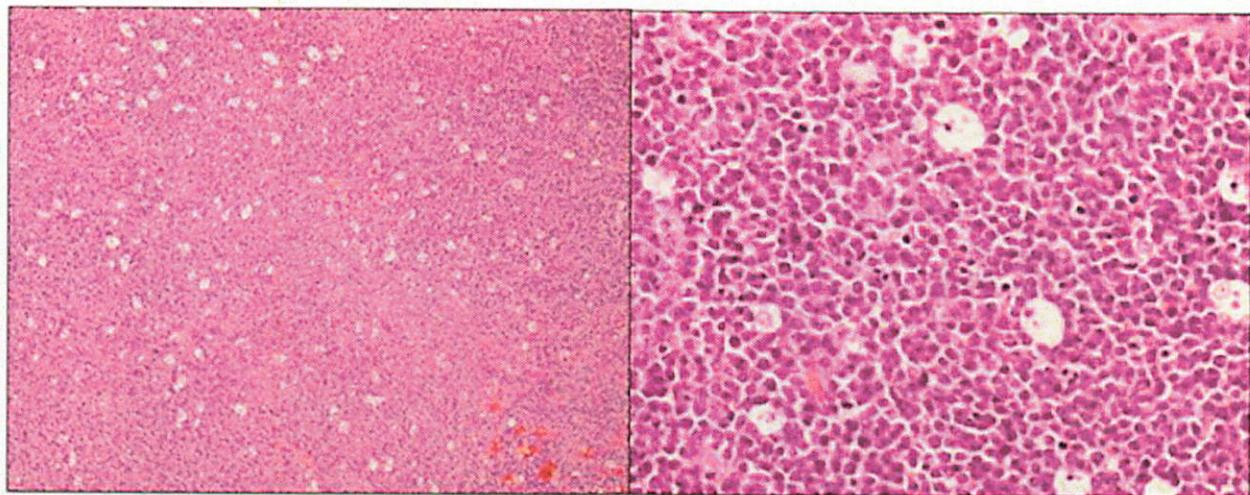

[図] 回盲部腫瘍生検検体のHE染色像. 左は弱拡大、右は強拡大.
腫瘍細胞は小型から中型で基本的に均一なサイズである.

設問 61



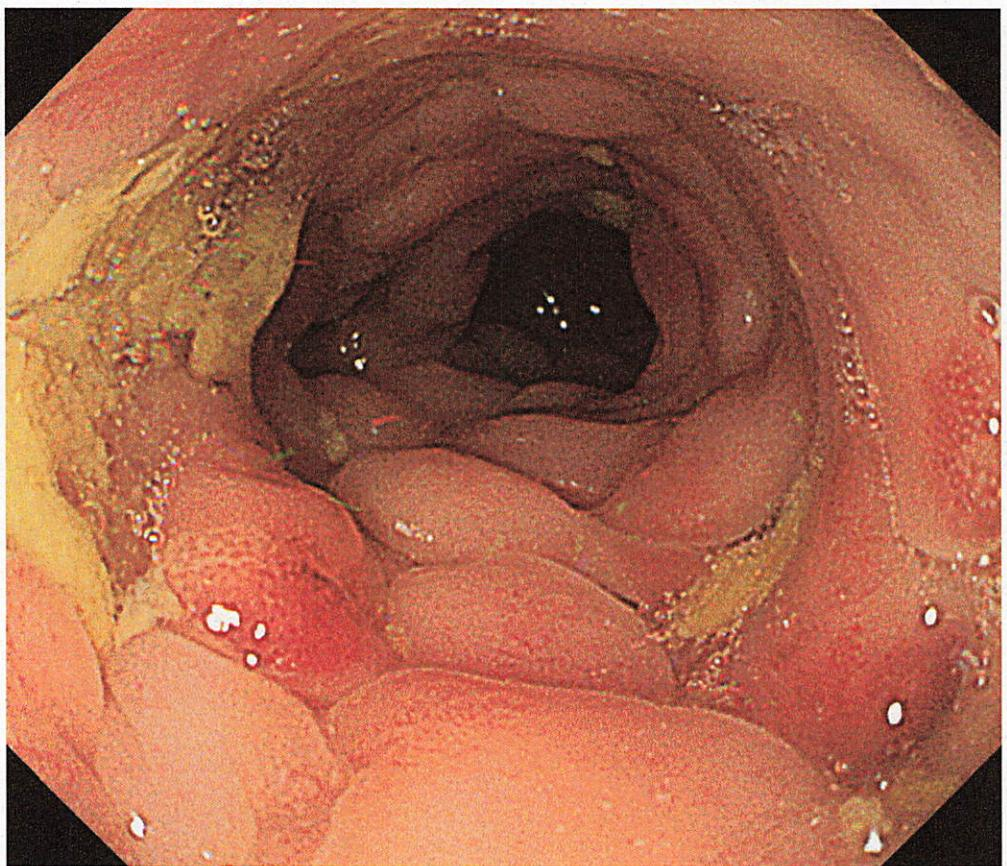

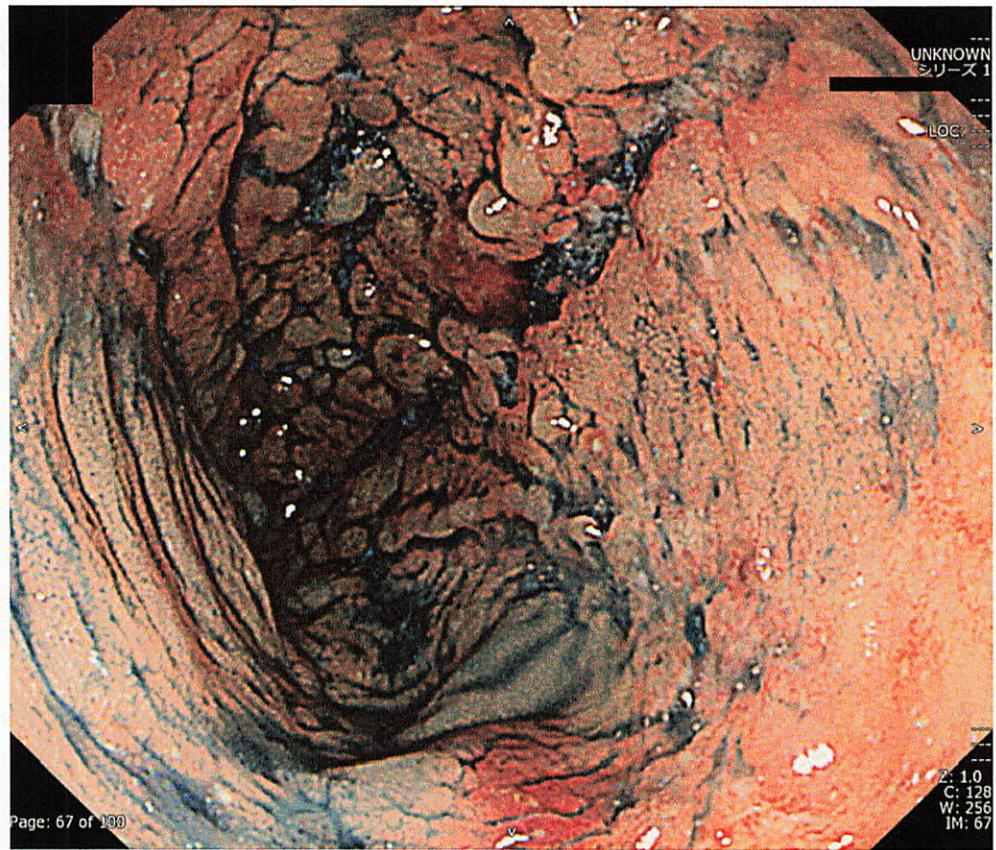

設問 62



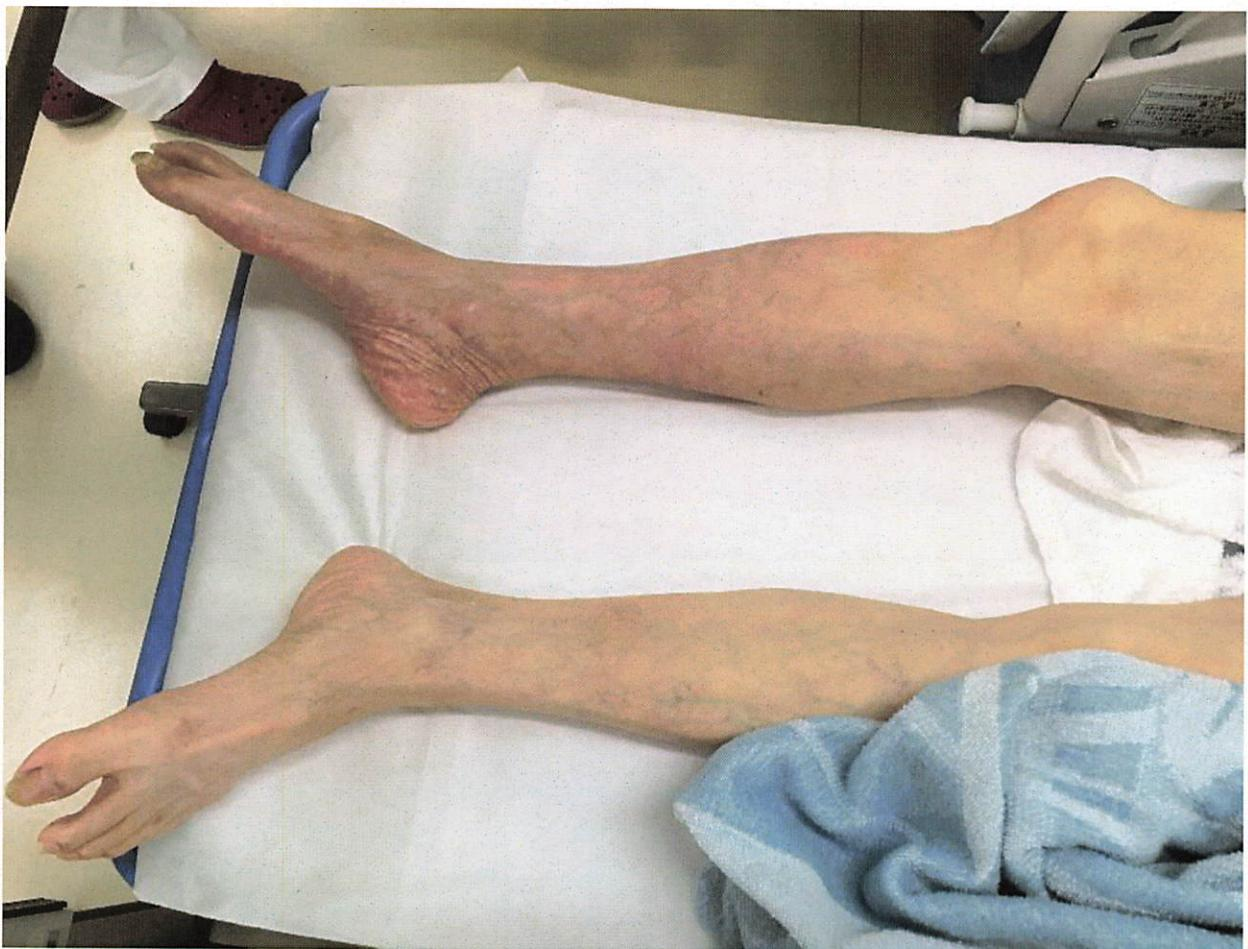

設問 63



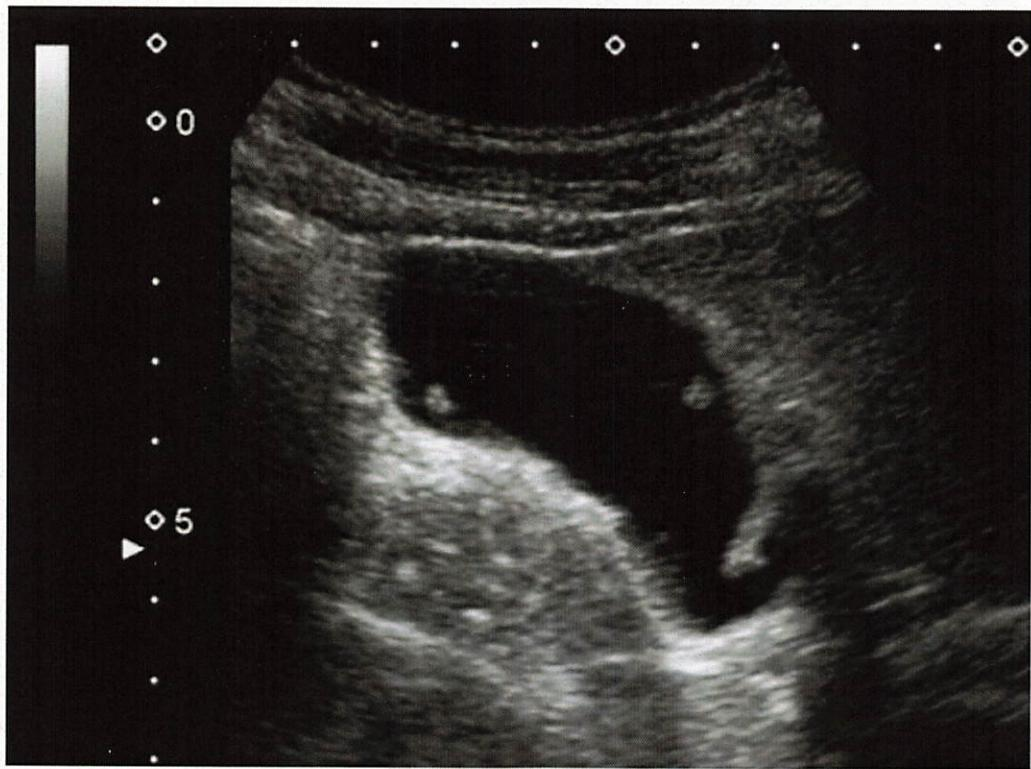

設問 64



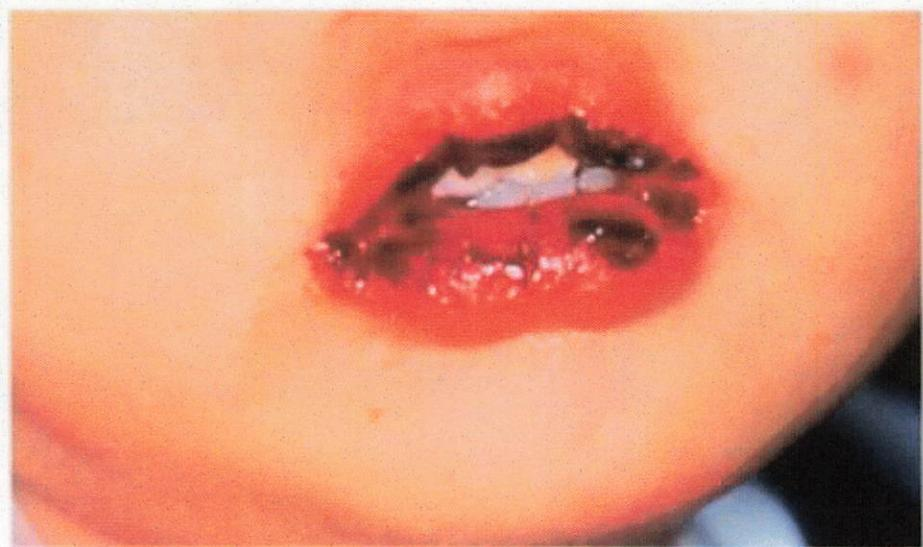

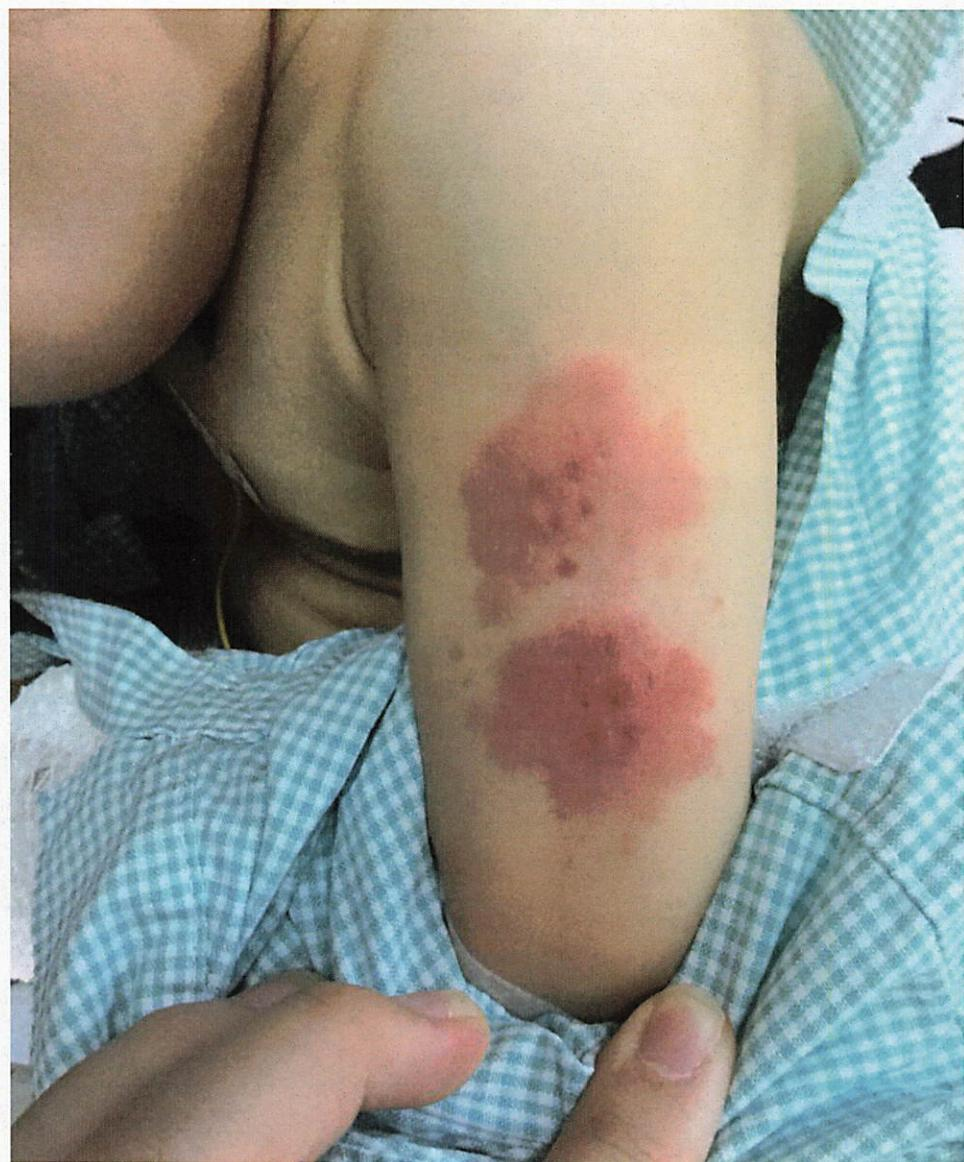

設問 65



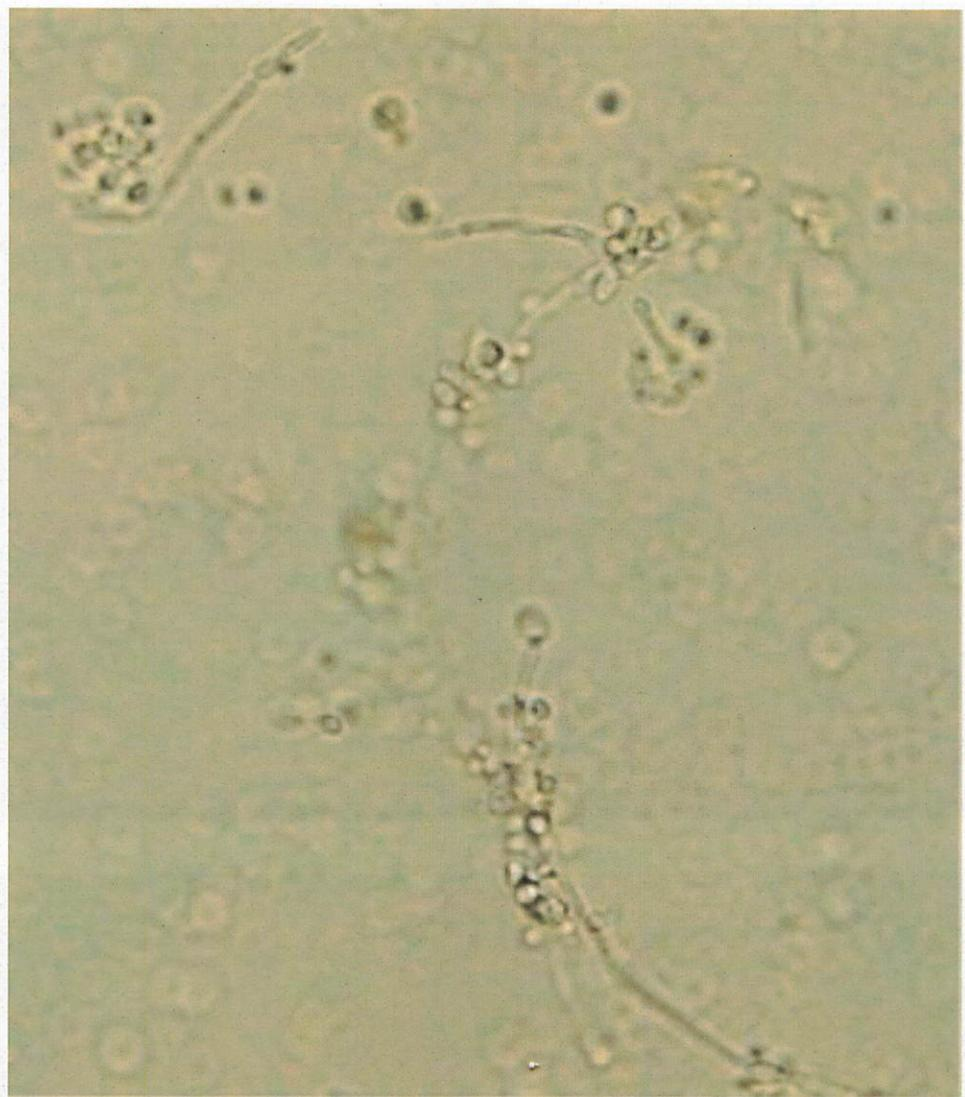

設問 66

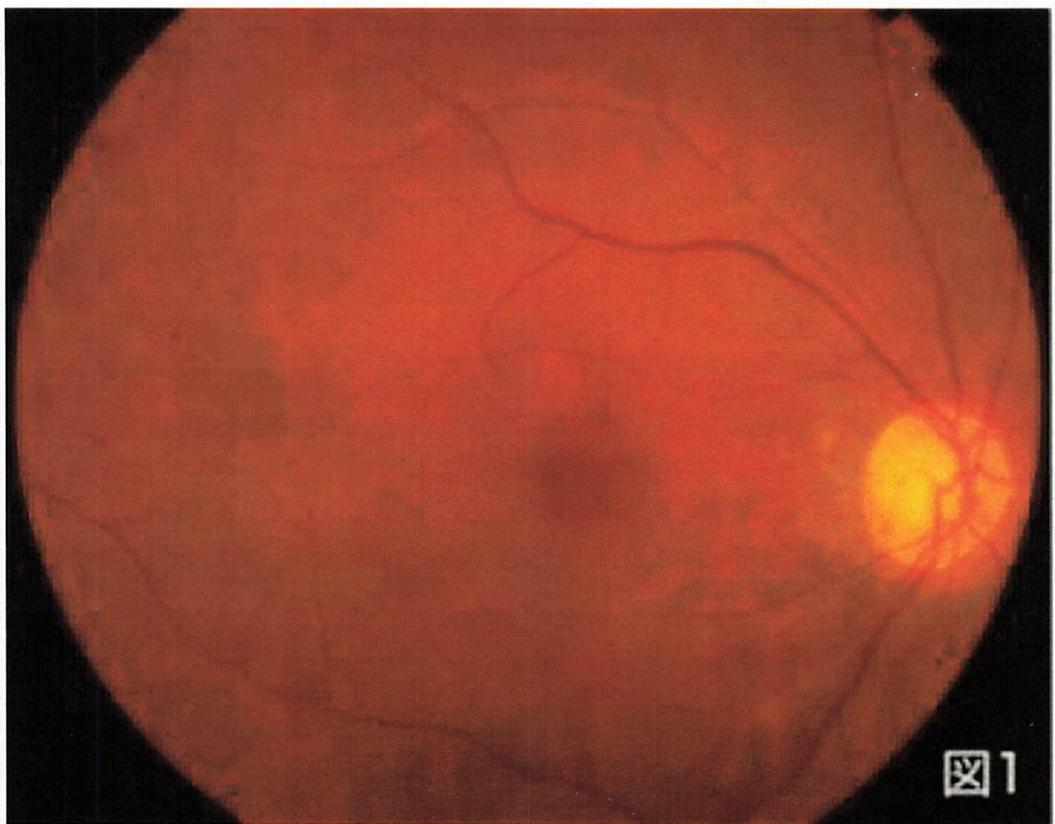

図1

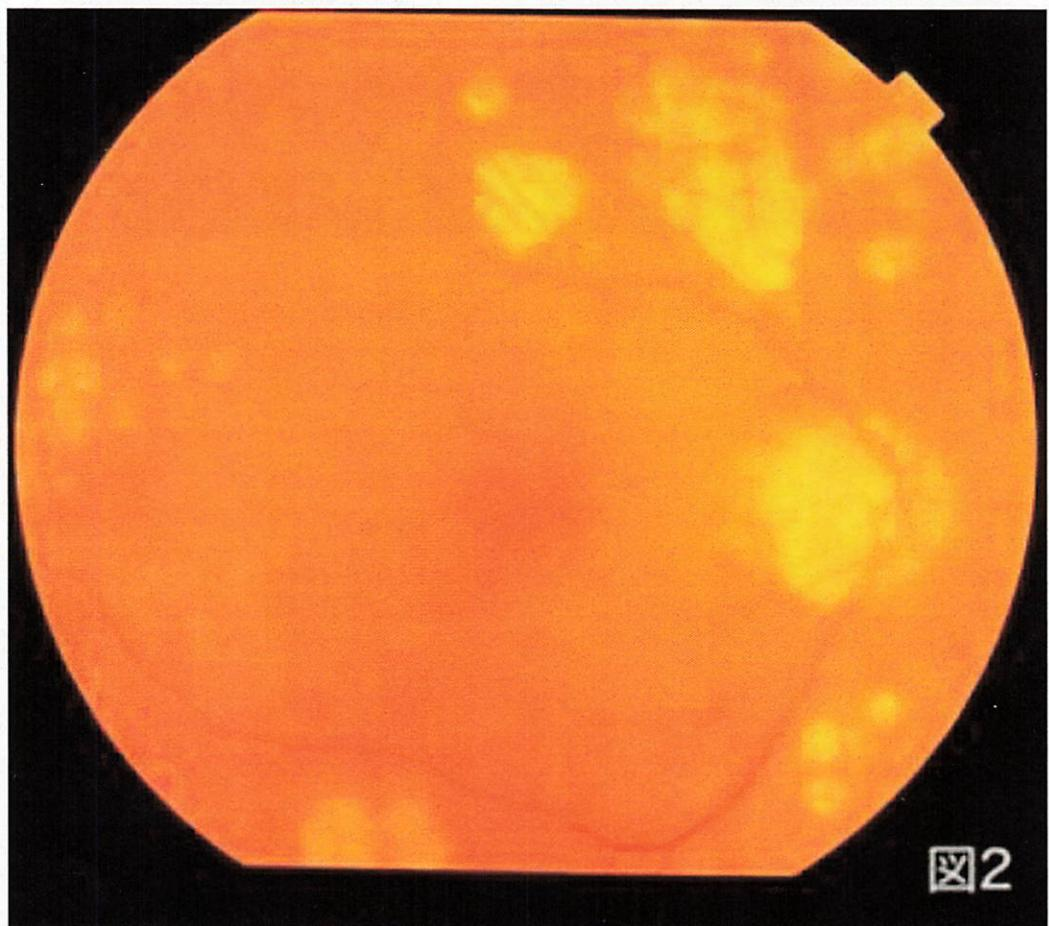

図2

設問 69



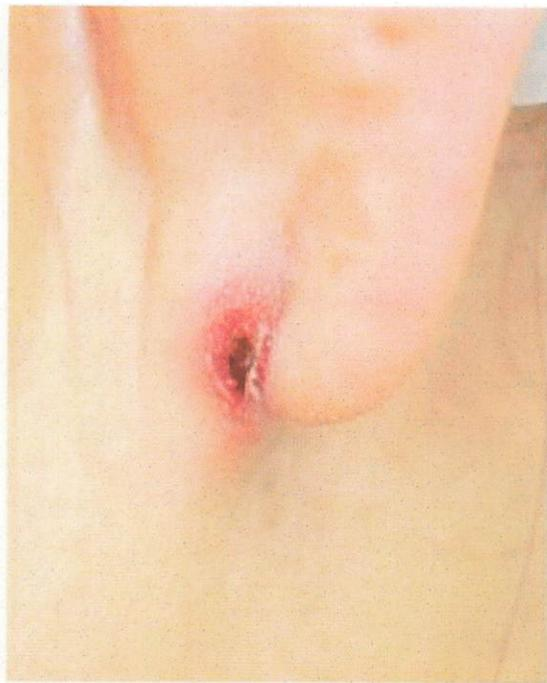

設問 73



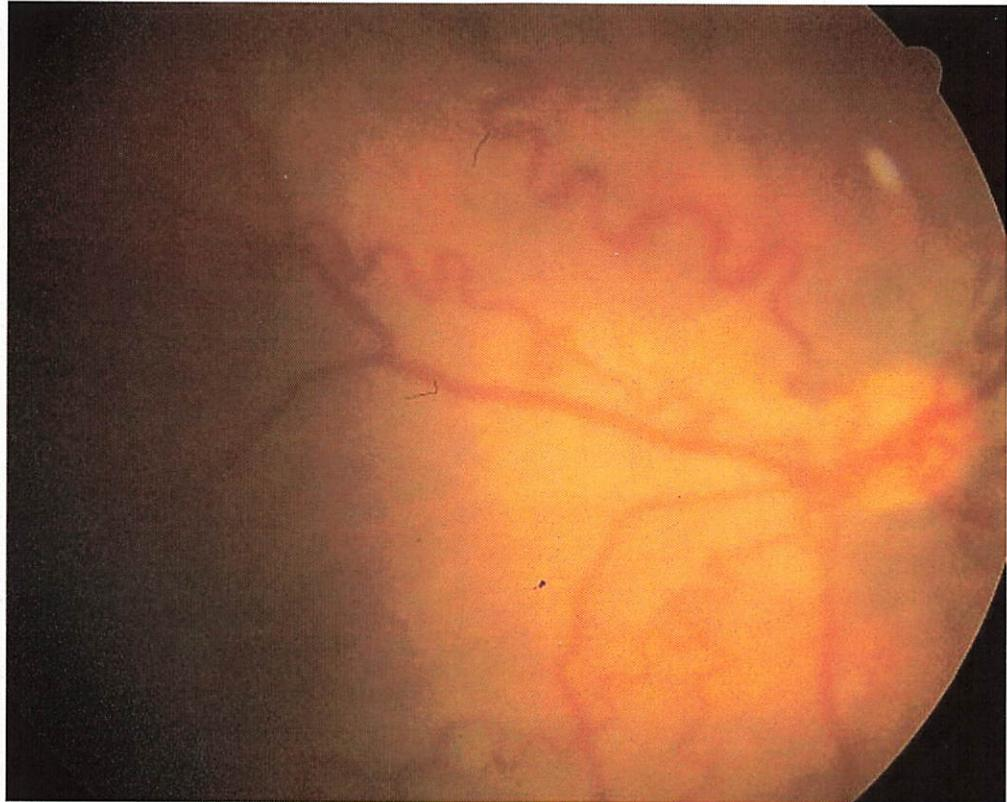

設問 75