設問 3



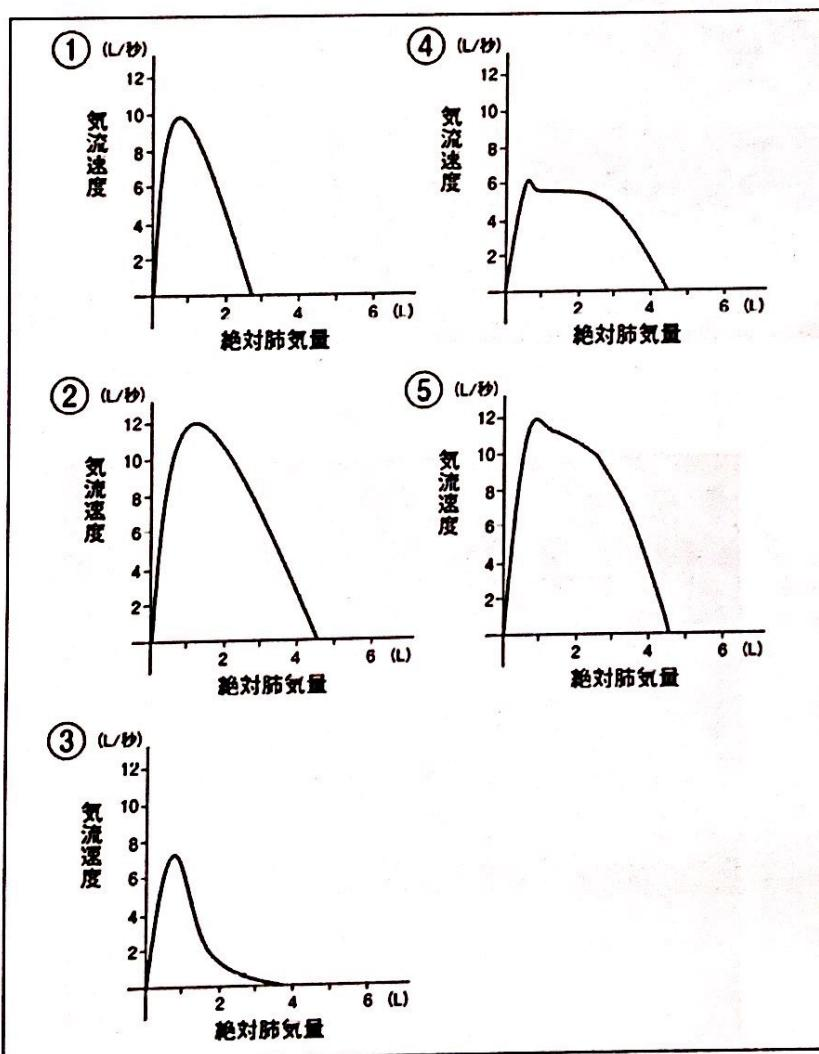

設問 6



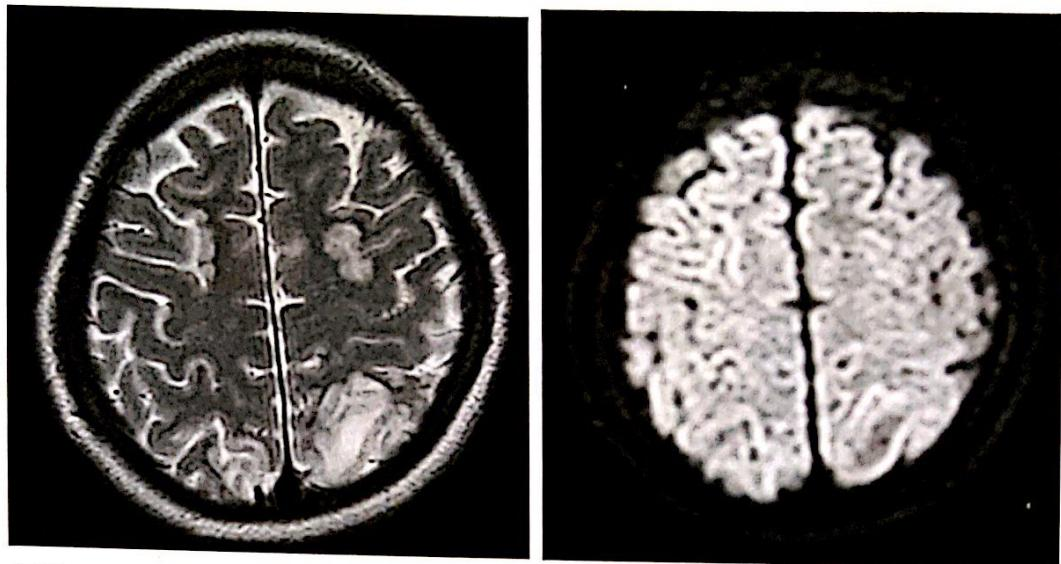

設問 13



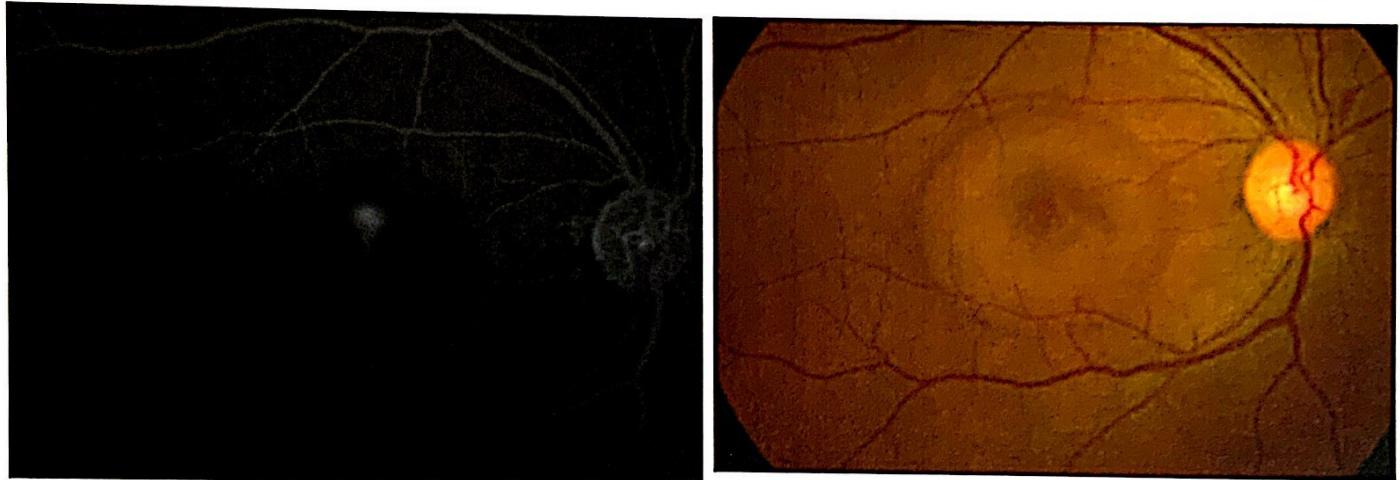

設問 14



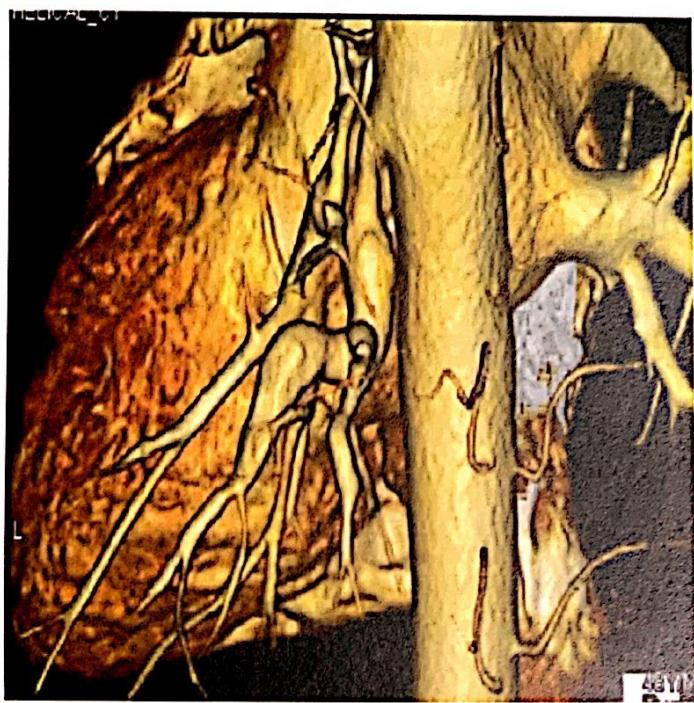

設問 15



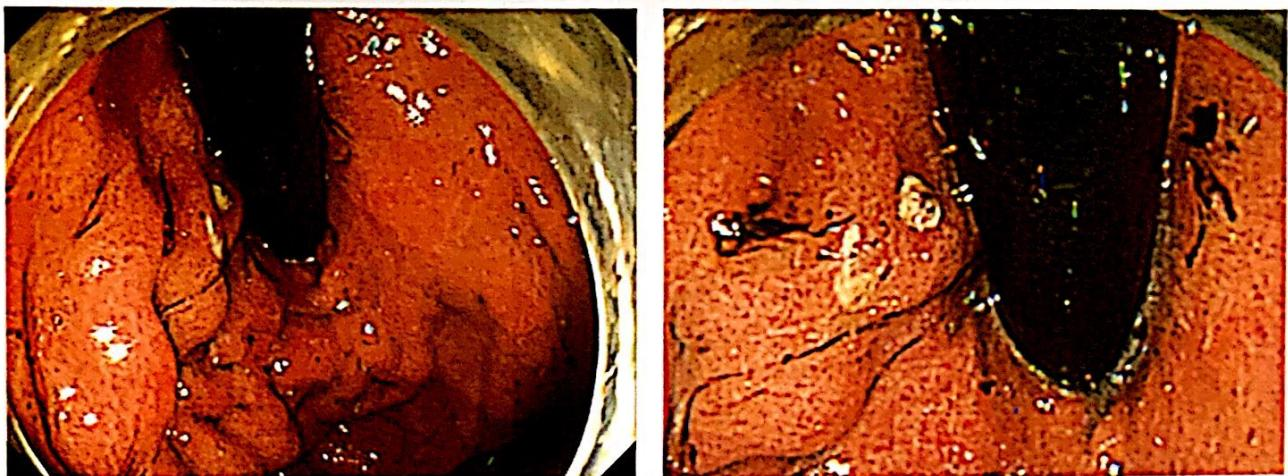

設問 18



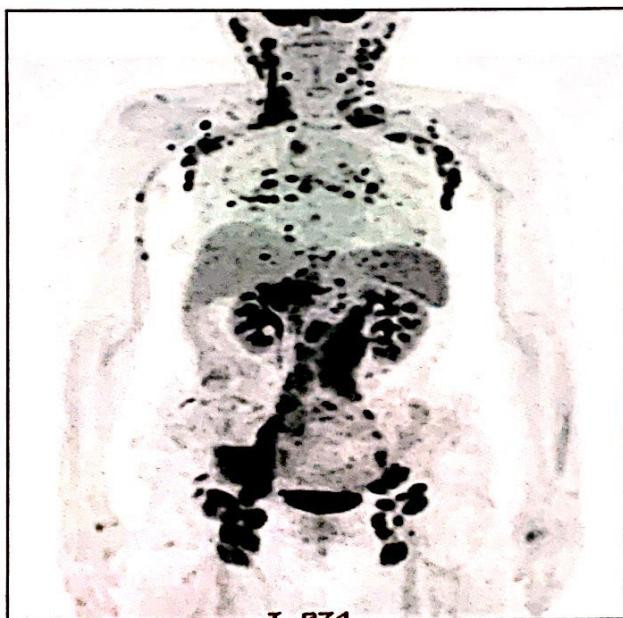

設問 19



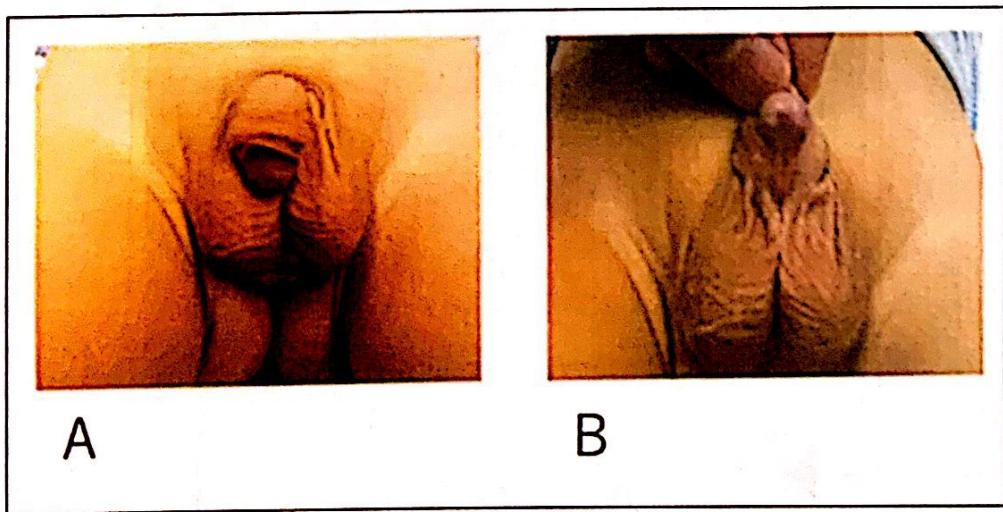

設問 21



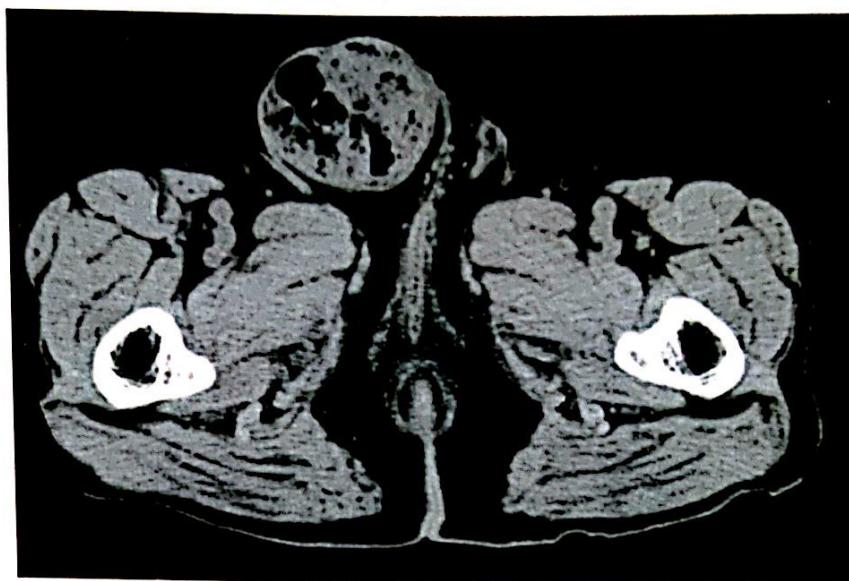

設問 22



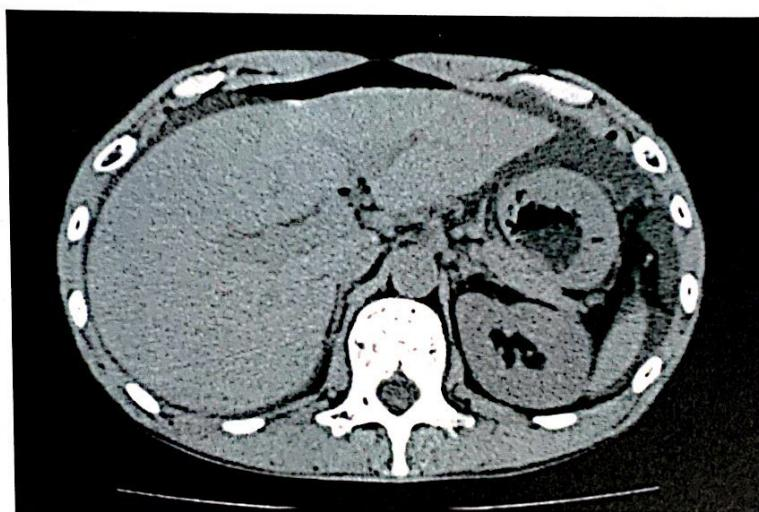

設問 23



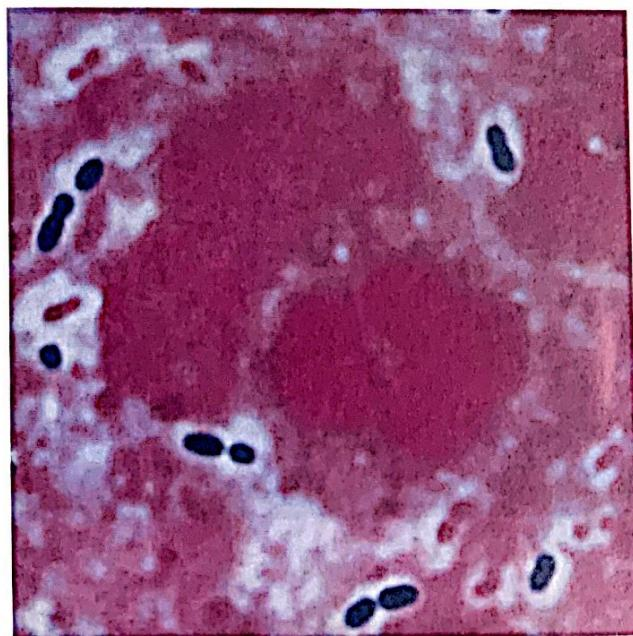

設問 24



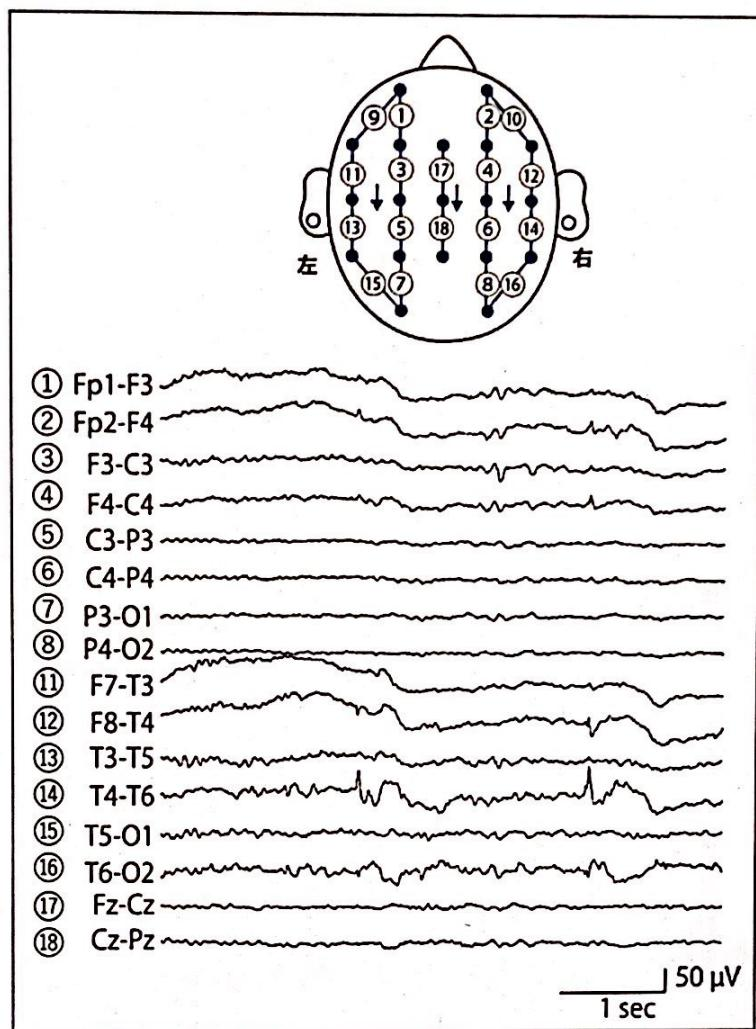

設問 28

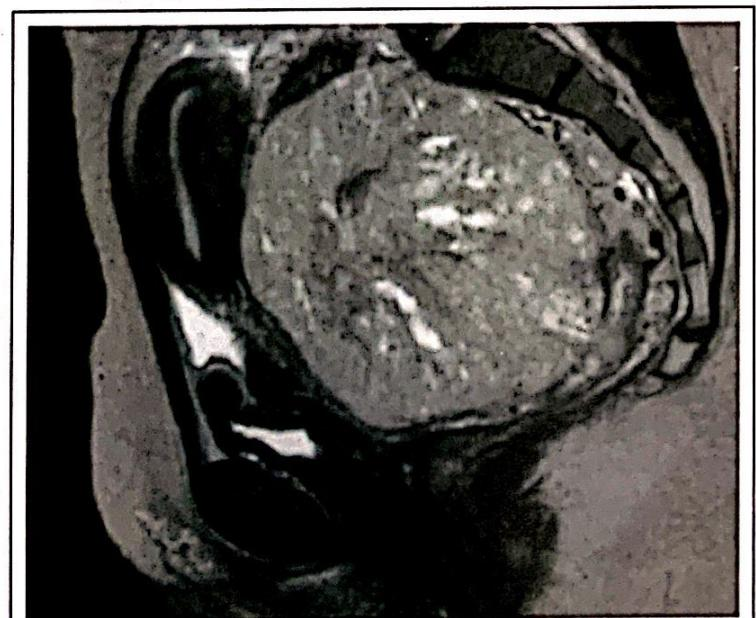

T2 強調矢状断像

設問 29



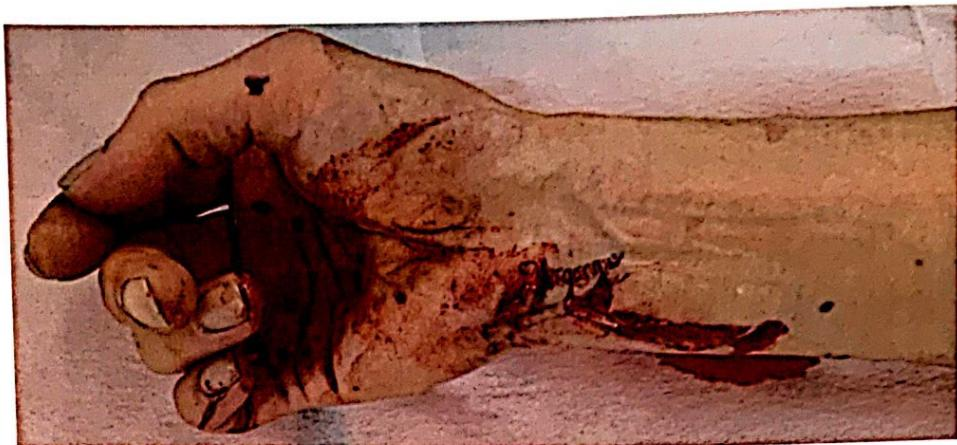

設問 30



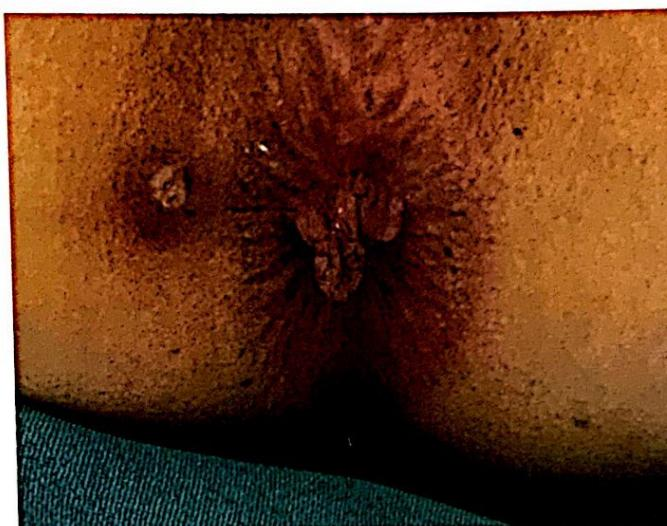

設問 31



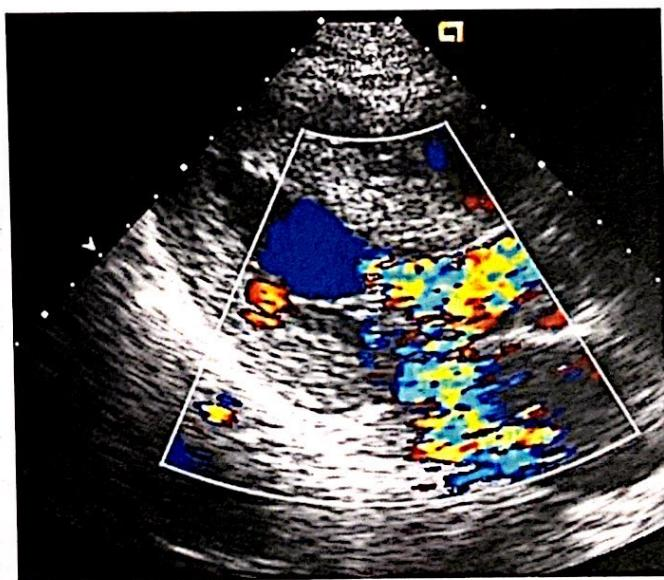

設問 32

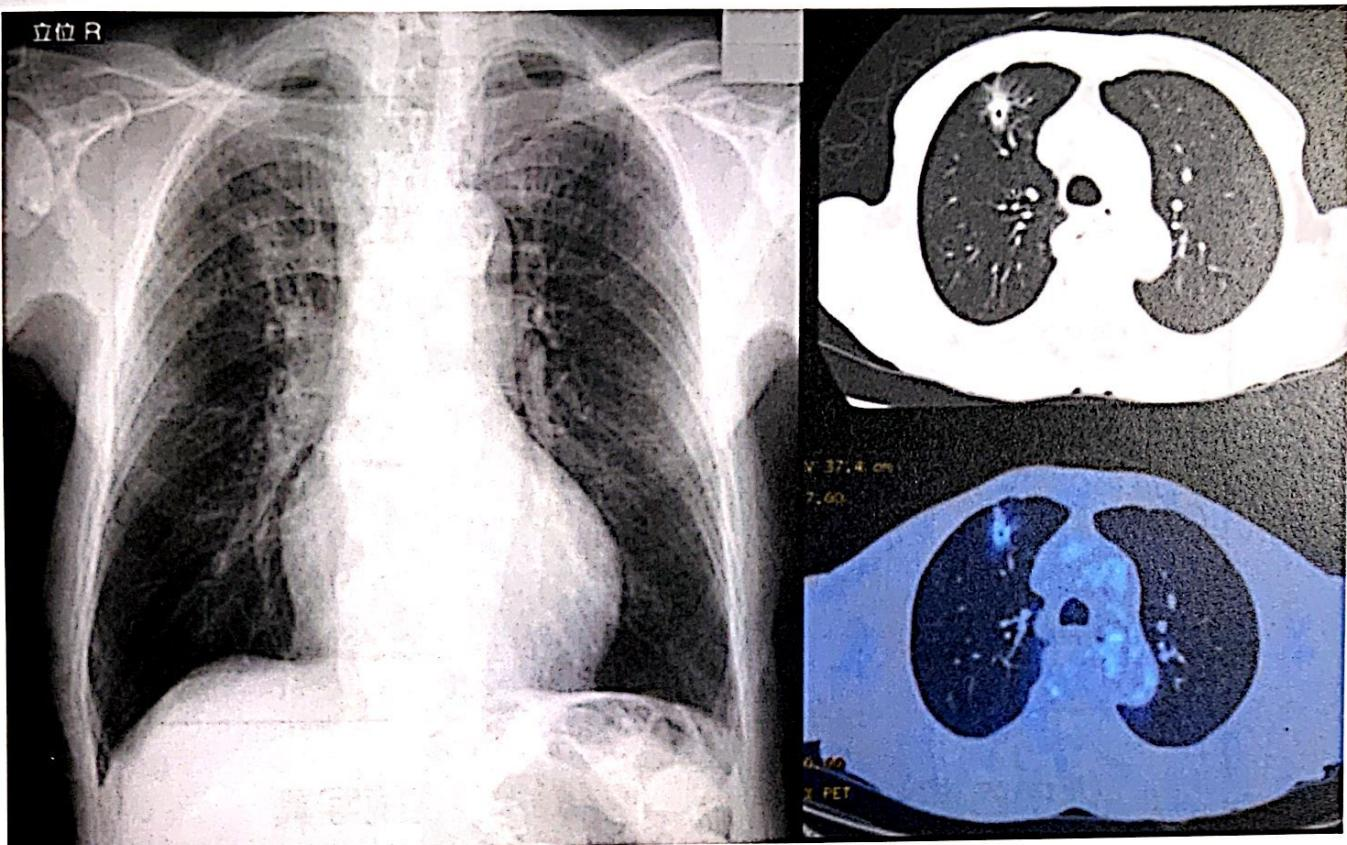

設問 34



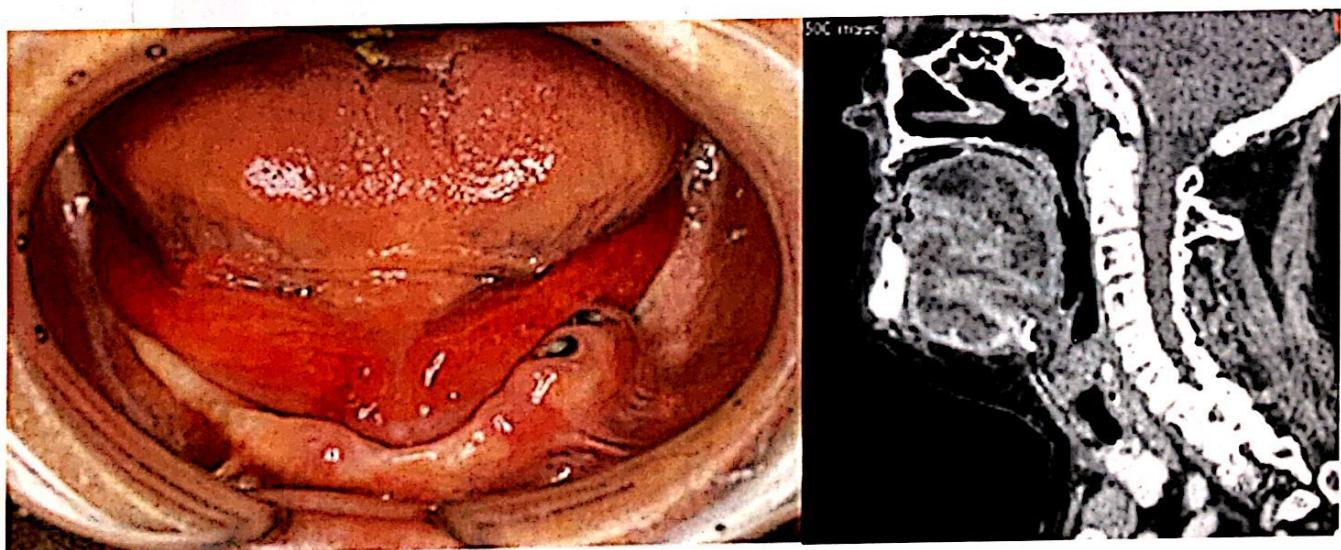

設問 35

腹部造影CT



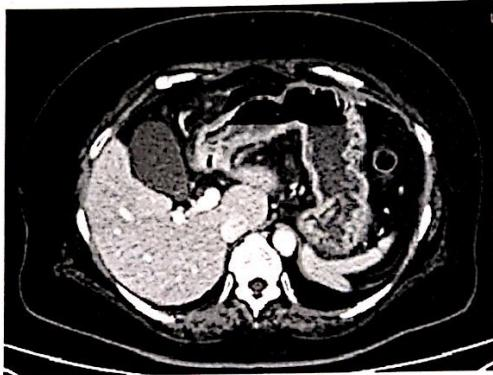

同部位の肺野条件CT



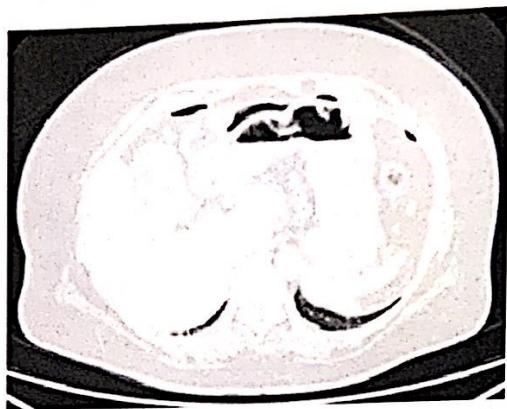

術中内視鏡写真



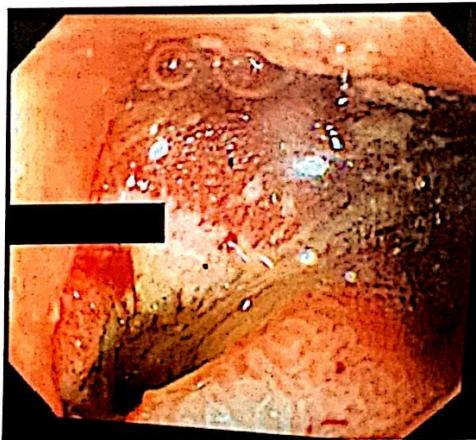

術中腹腔鏡写真



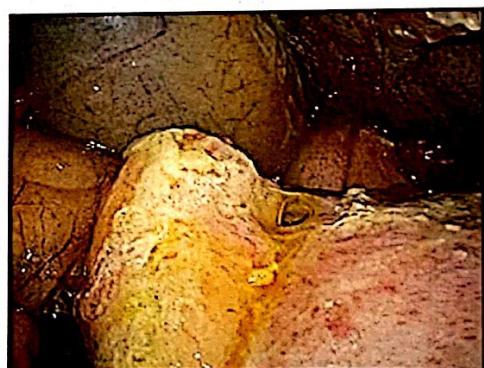

設問 40



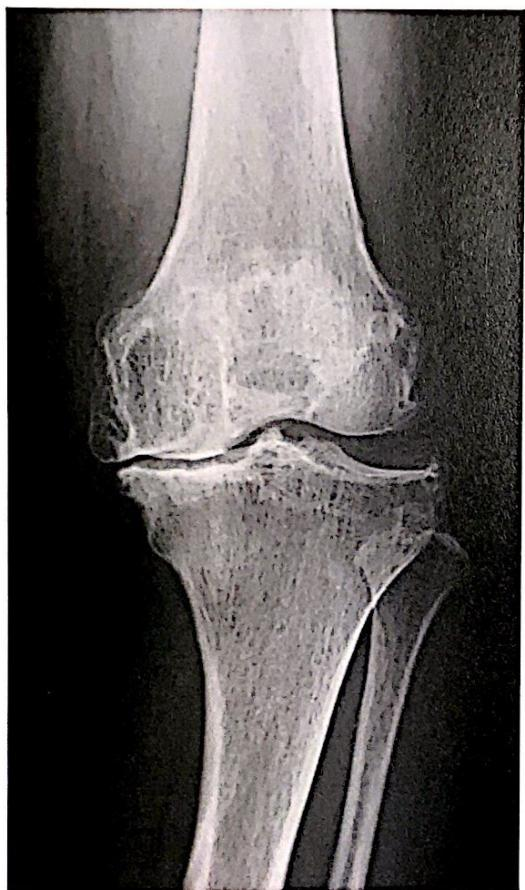

設問 42



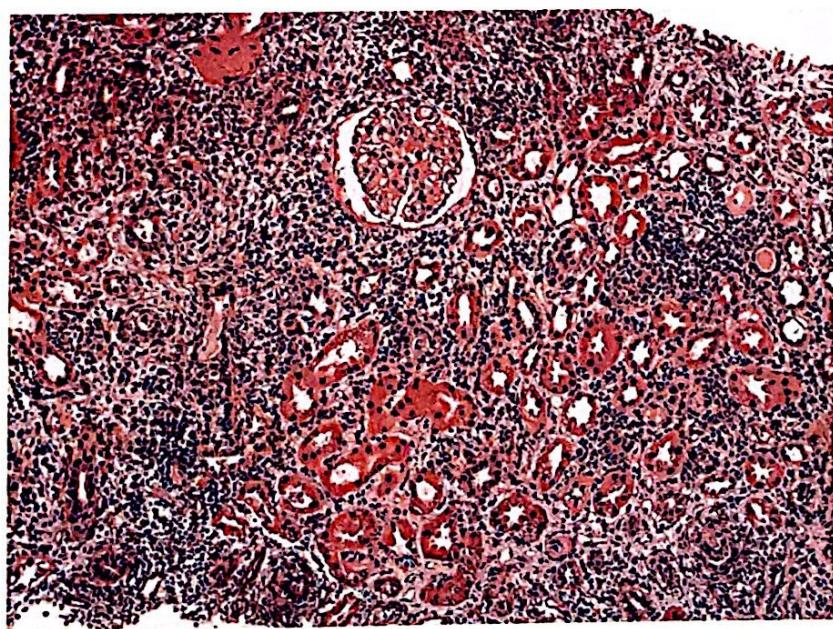

設問 43



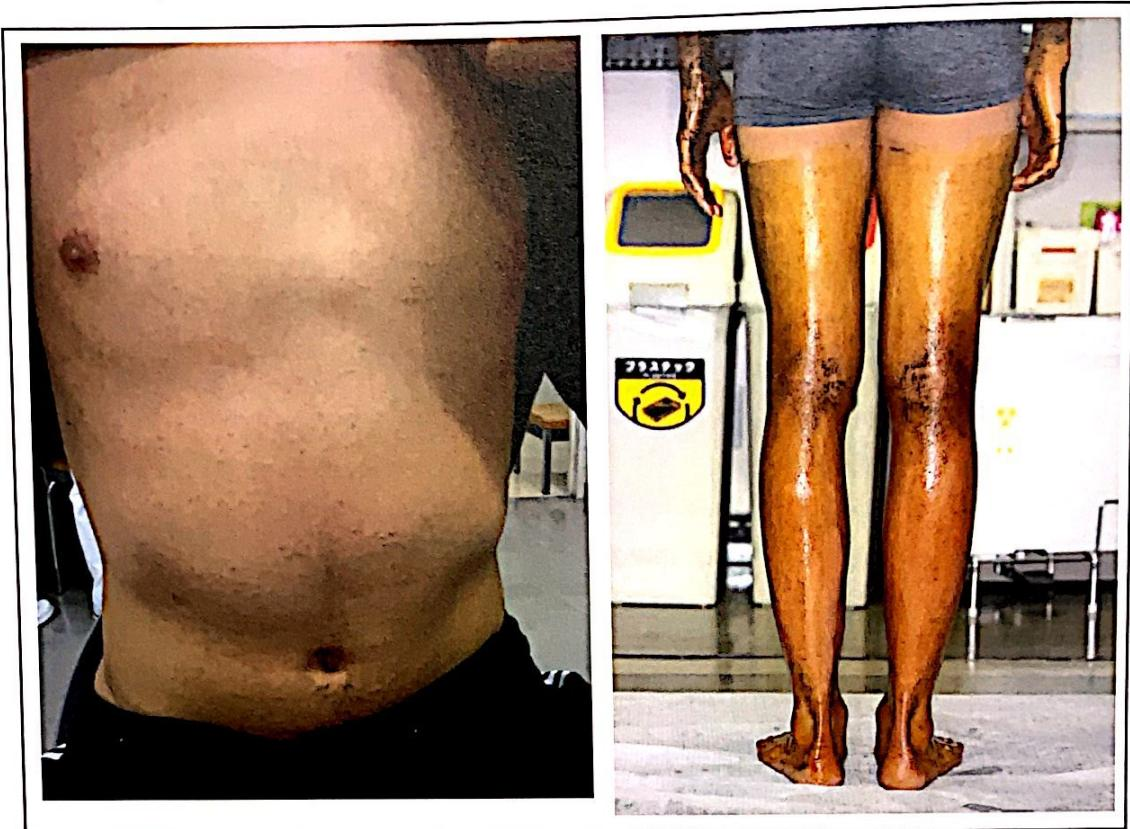

設問 45

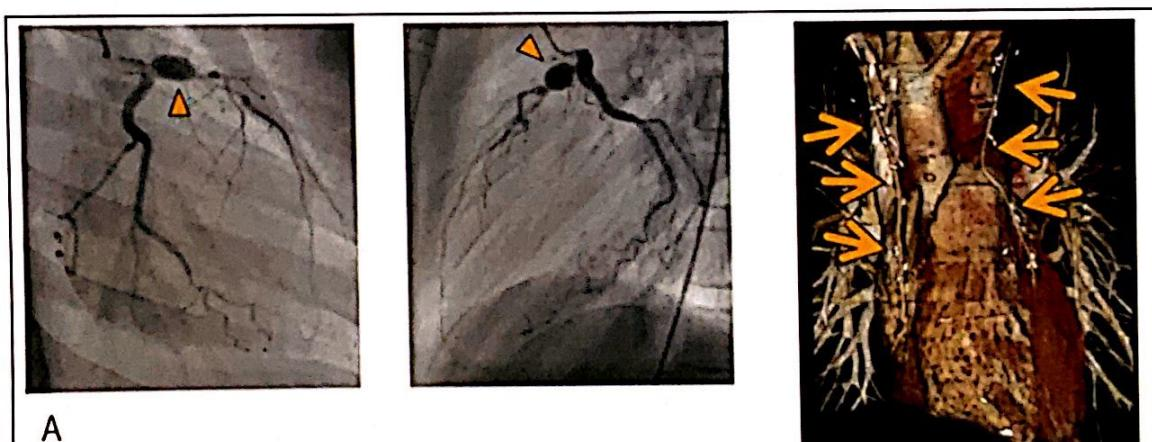

3D 再構築像
矢印=冠動脈へのバイパス血管
B

設問 48



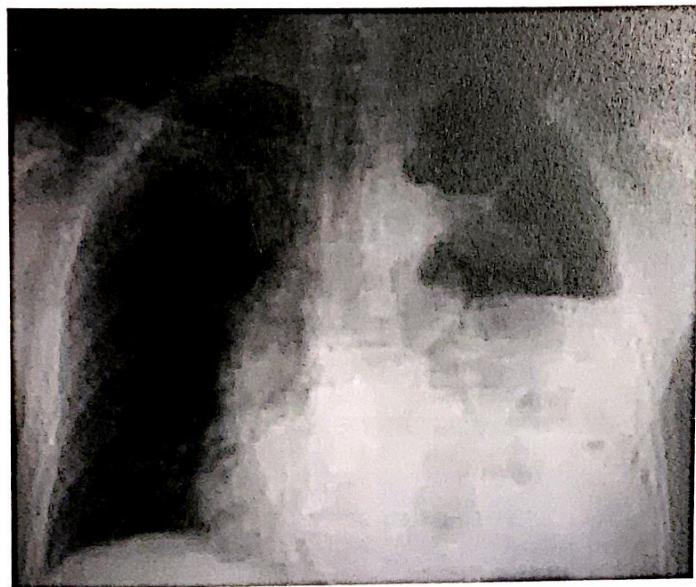

設問 49



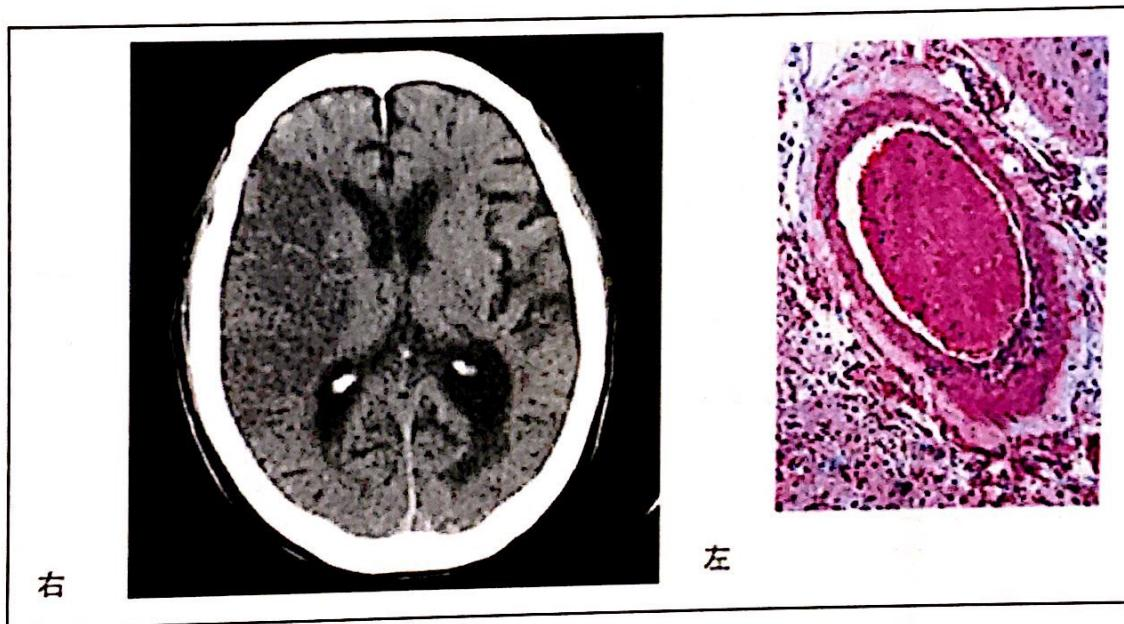

設問 50



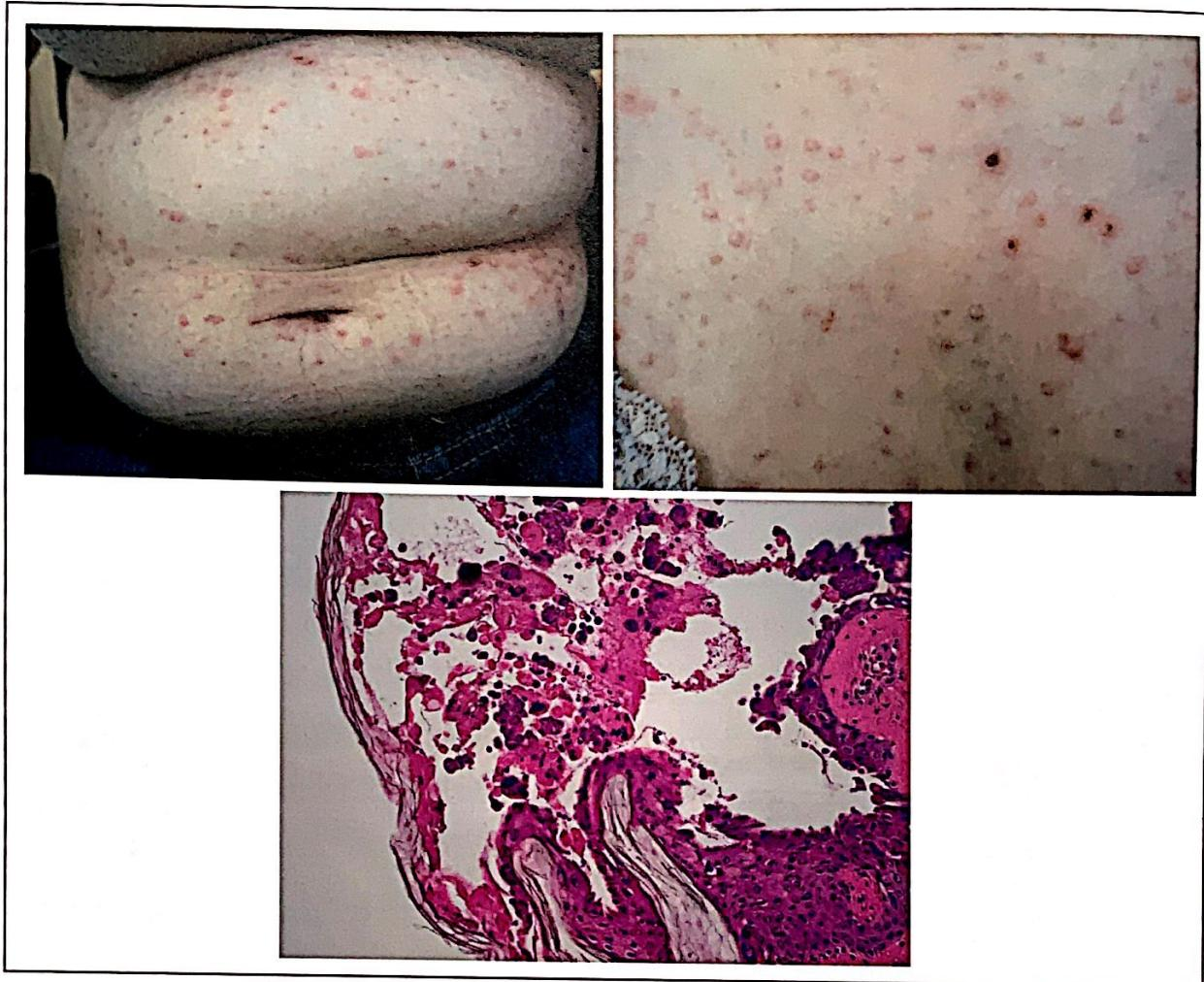

設問 51



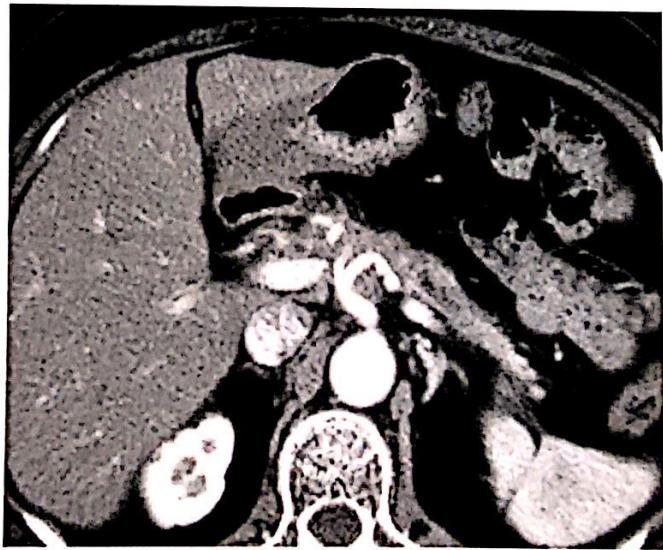

設問 55



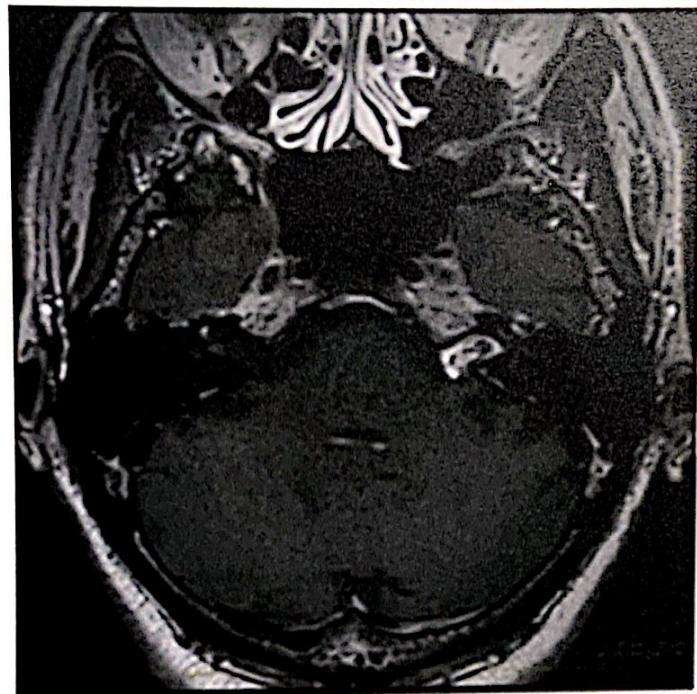

設問 56



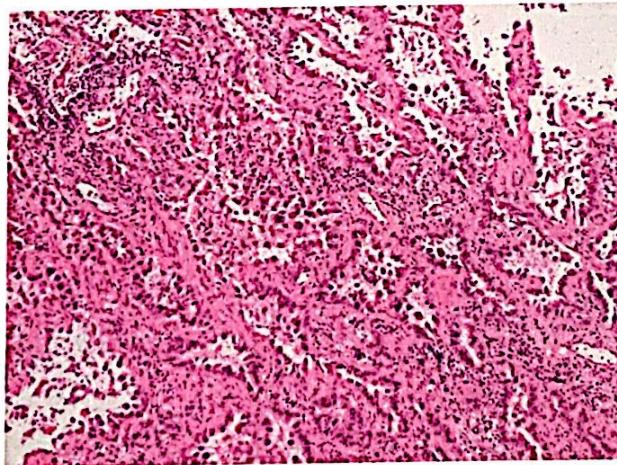

設問 57



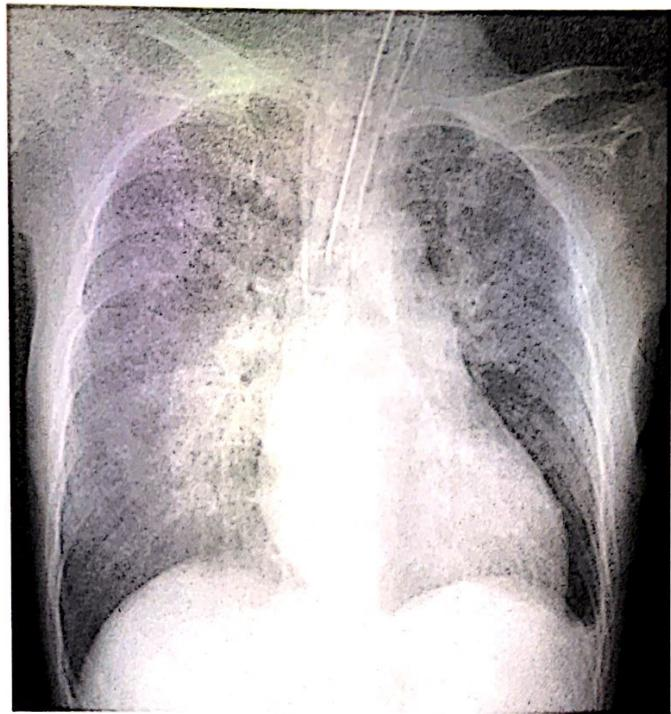

設問 58



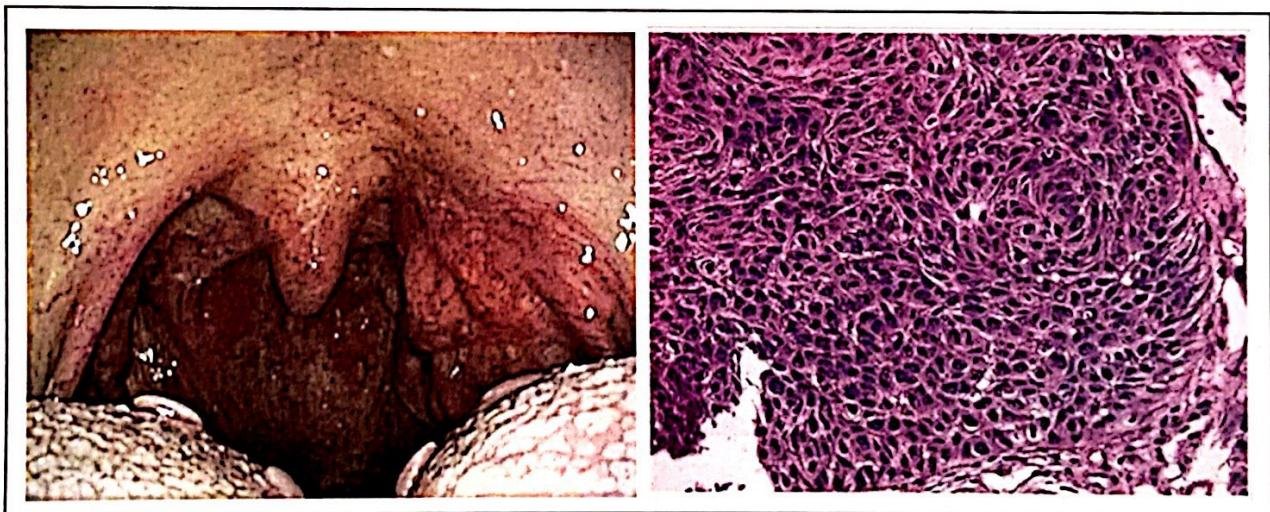

設問 59



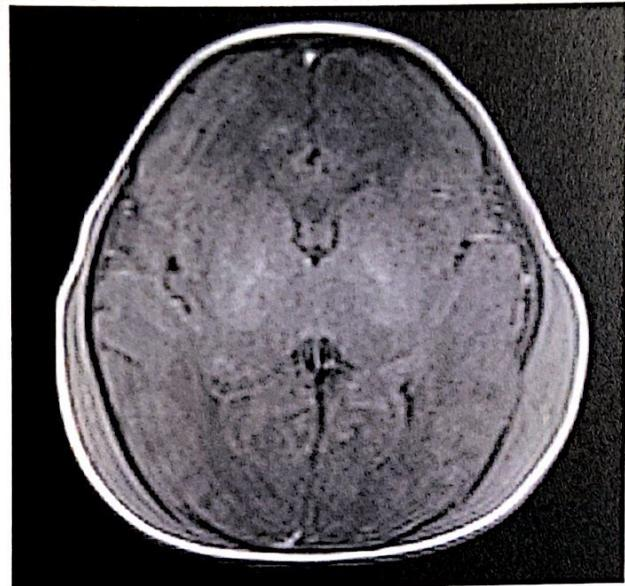

設問 61



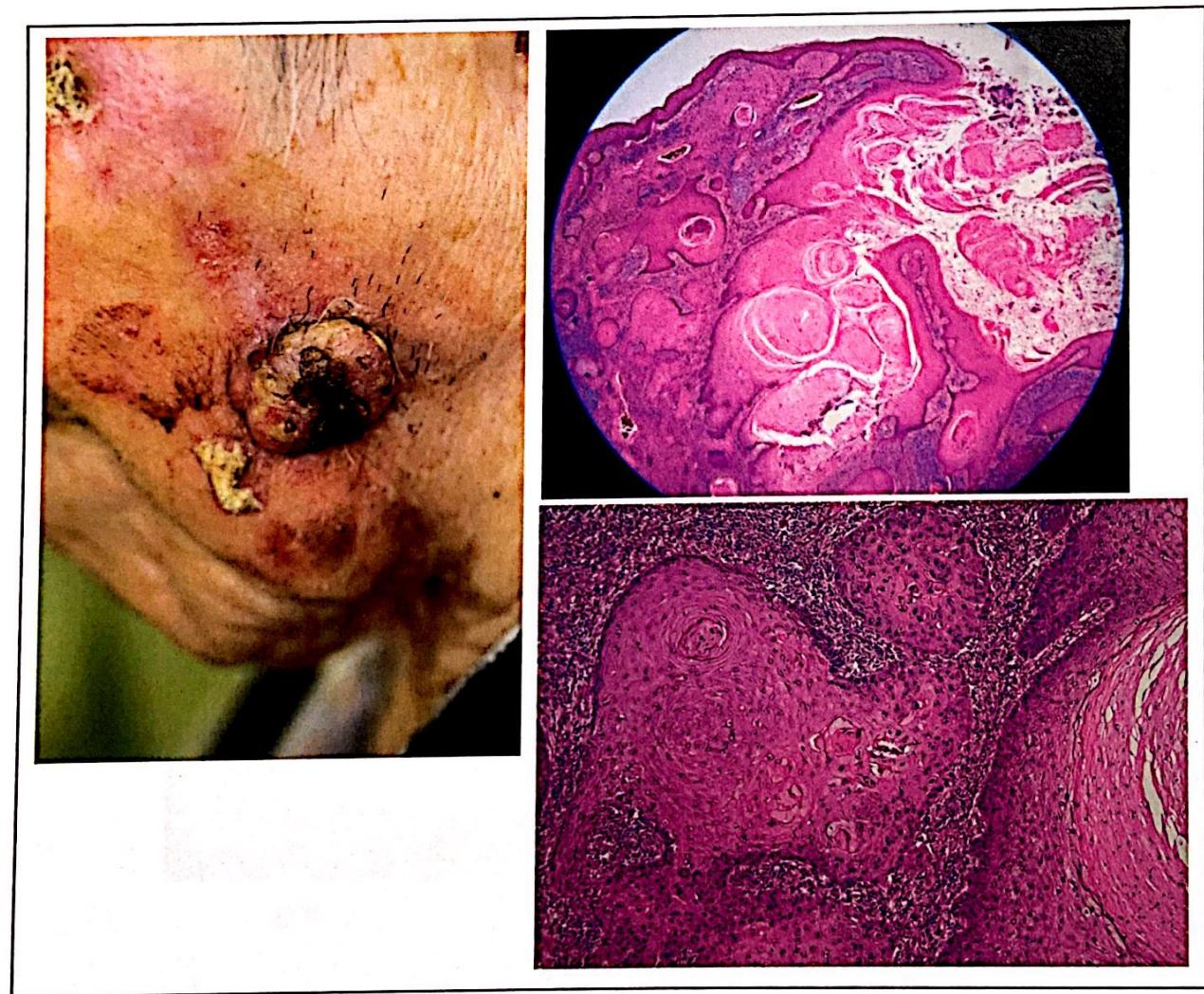

設問 62



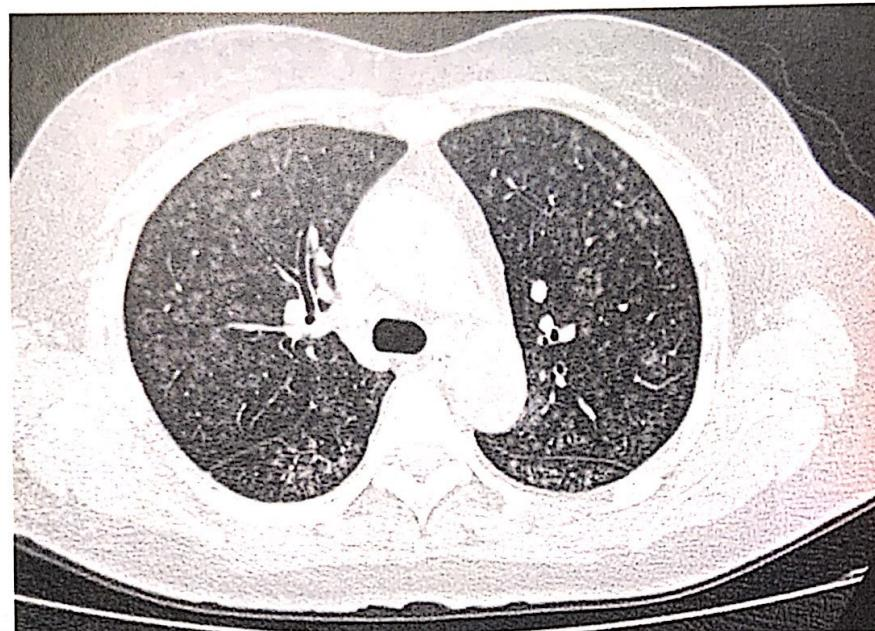

設問 63



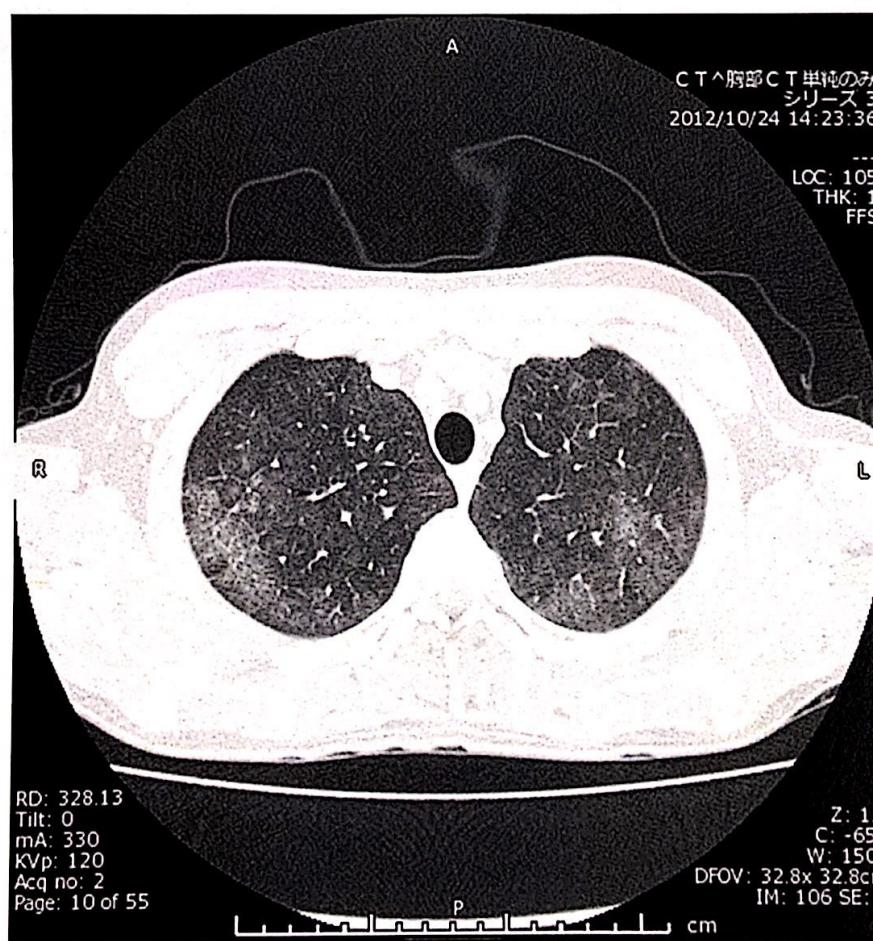

設問 67



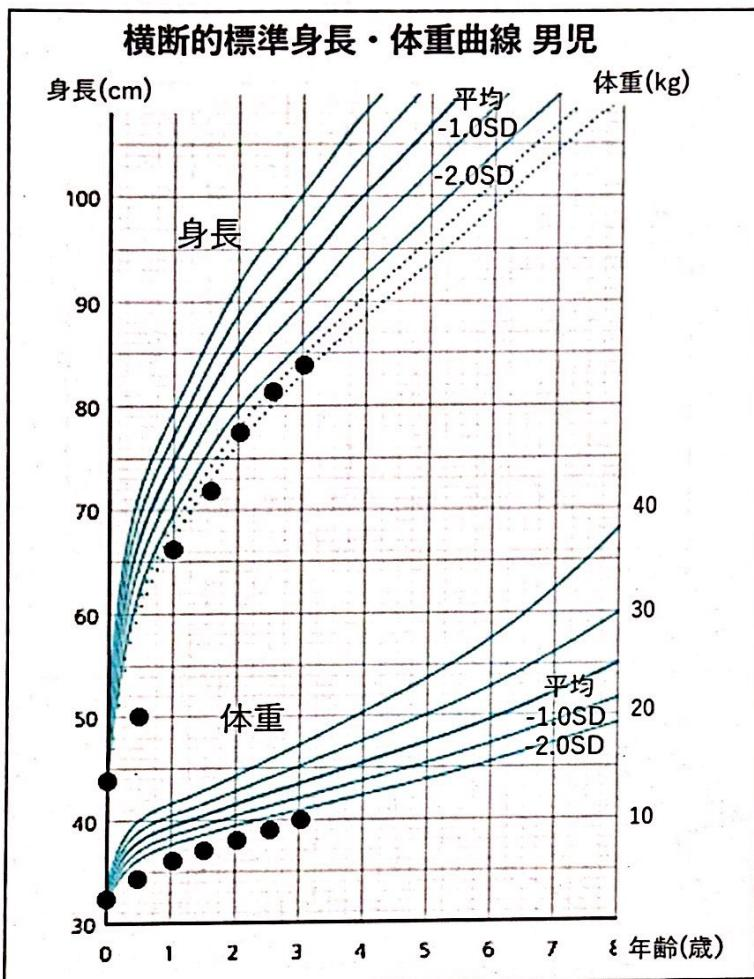

設問 69



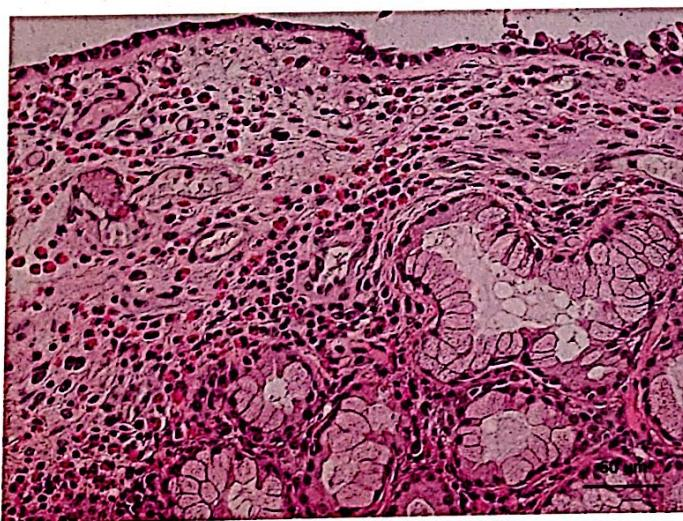

設問 72



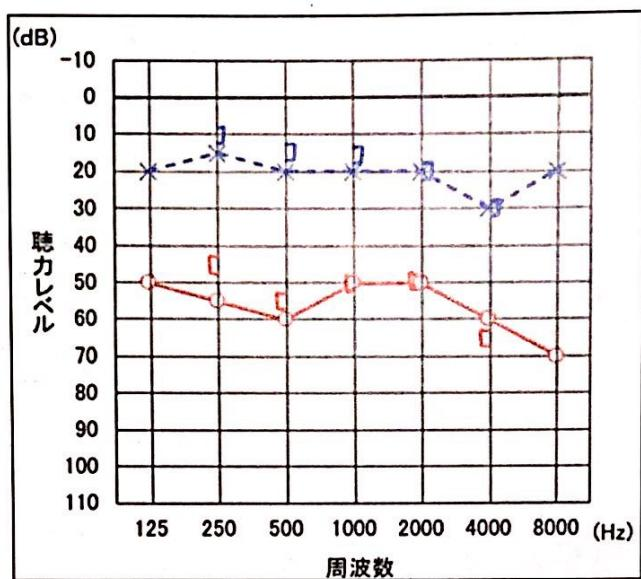

設問 73



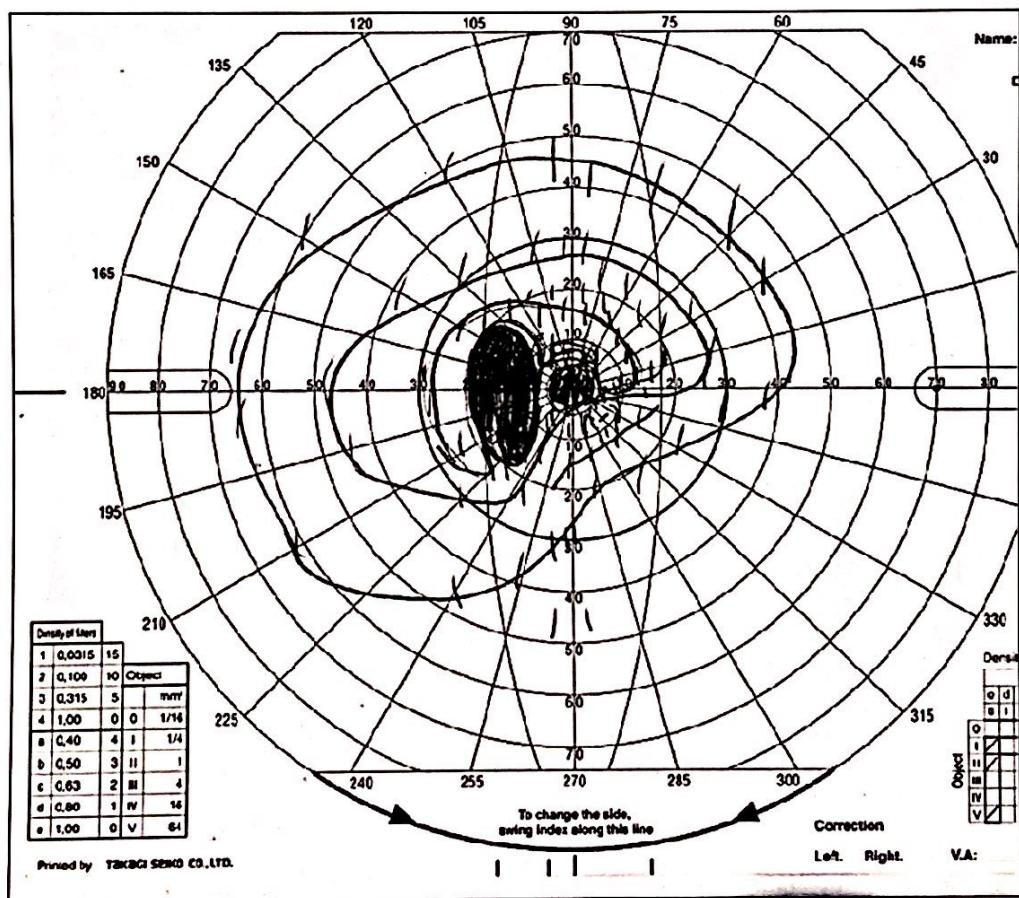

設問 74