Epithelial



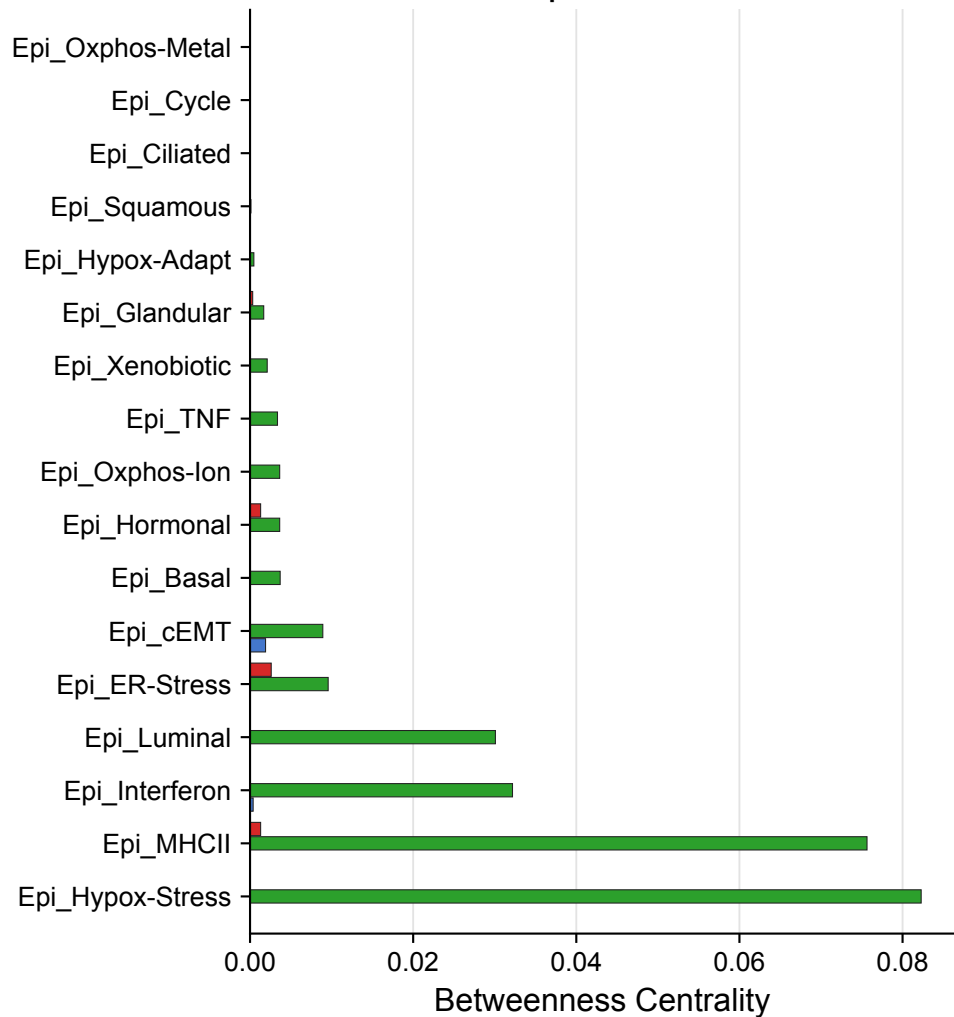

T cell



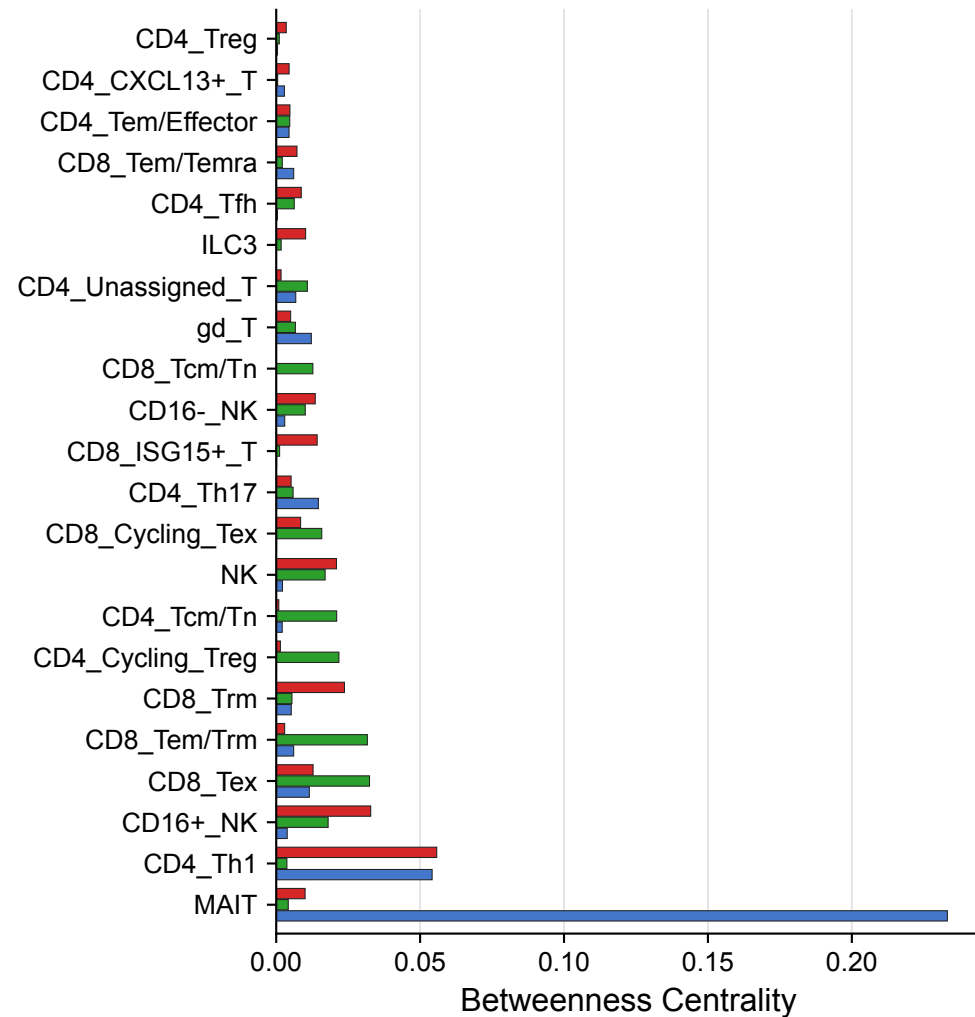

B cell



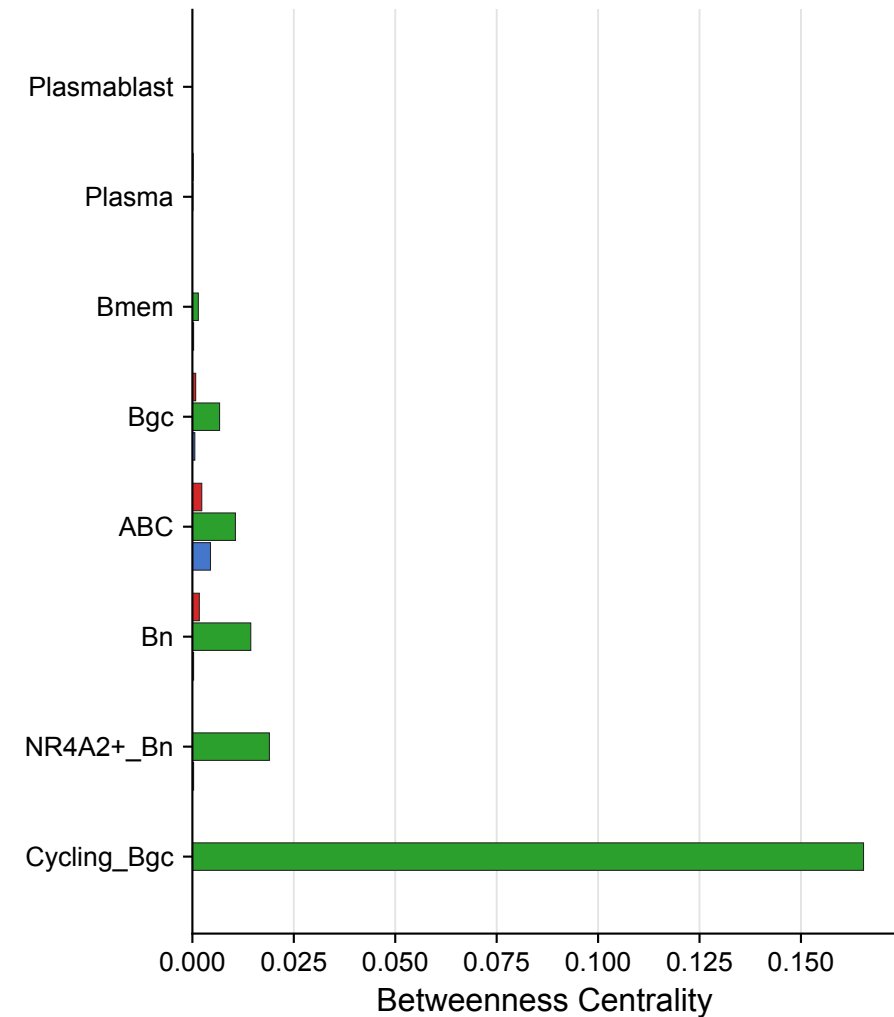

Myeloid



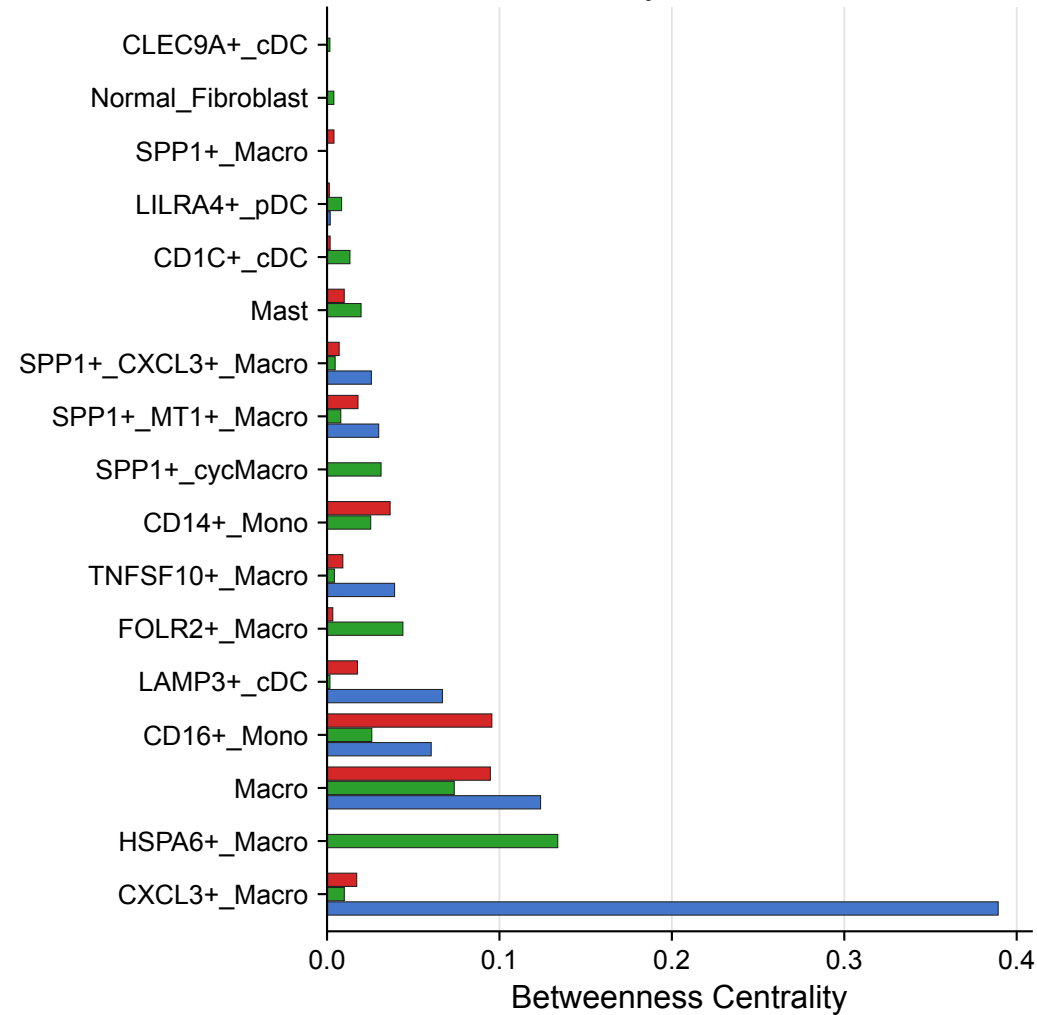

Endothelial



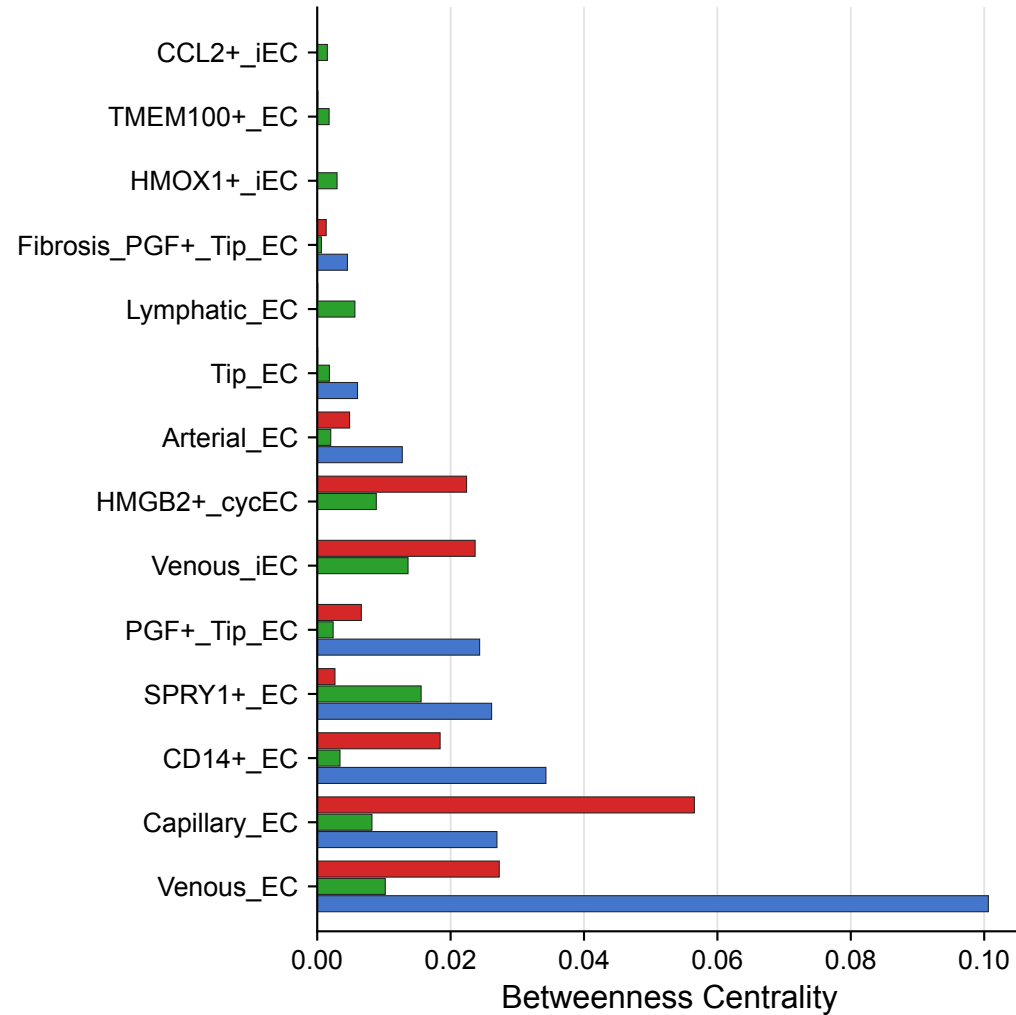

Fibroblast



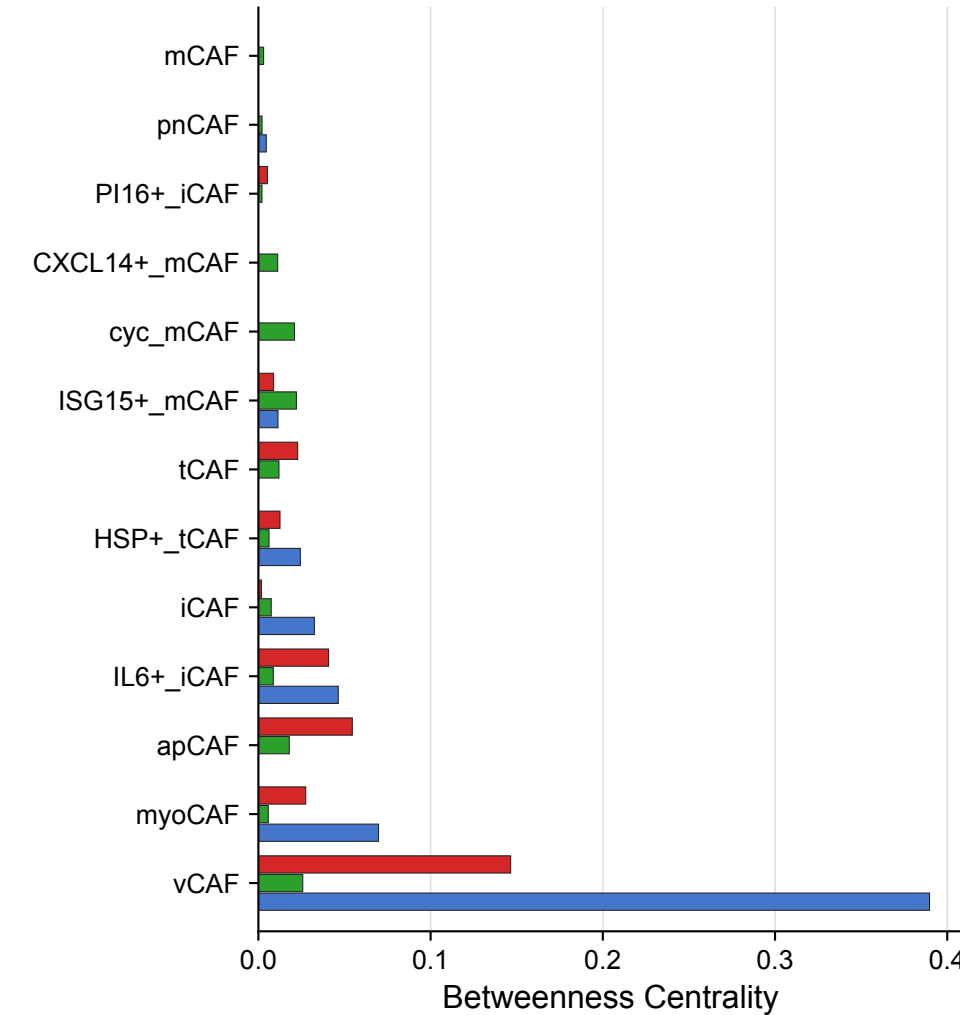

Mural



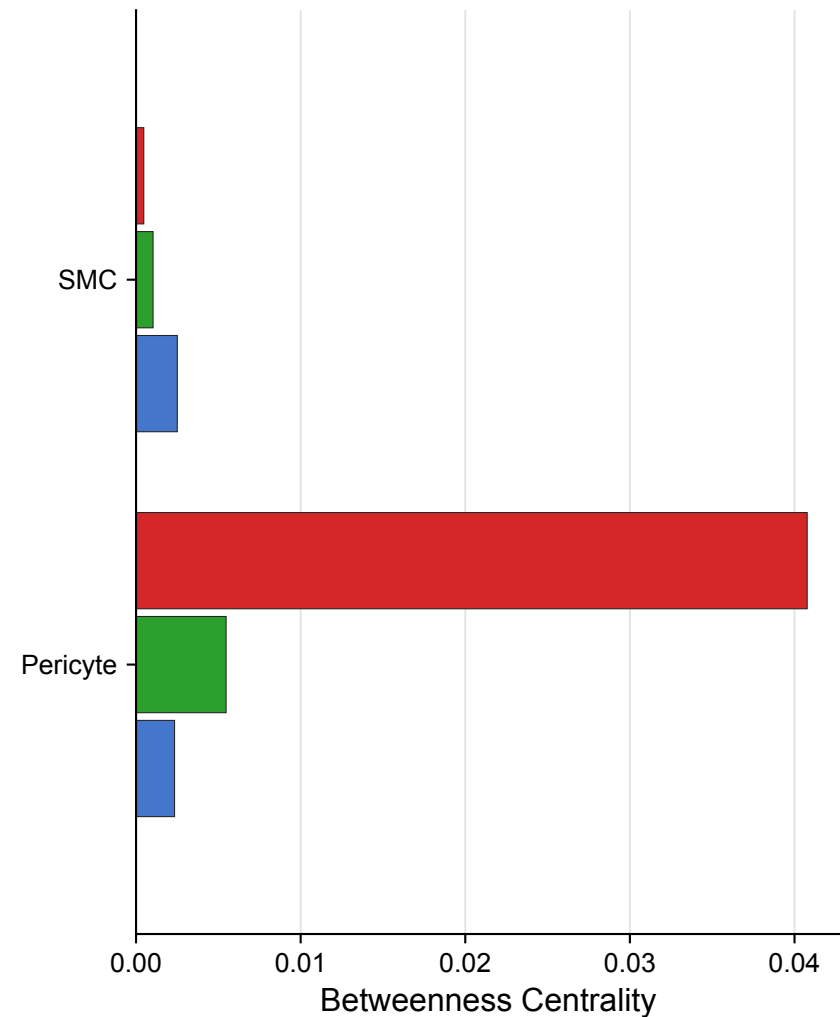

■ Malignant
■ Boundary
■ Normal