Actinic Keratoses



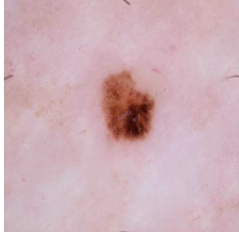

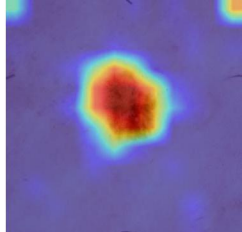

Basal Cell Carcinoma



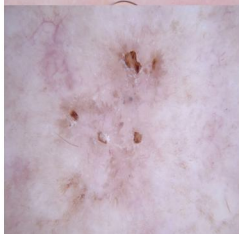

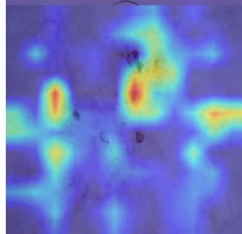

Benign Keratosis



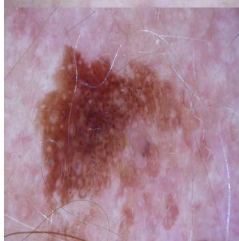

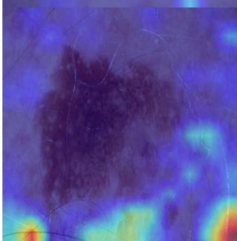

Dermatofibroma



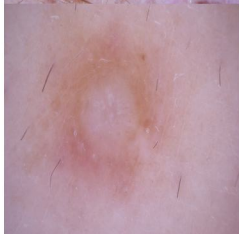

Melanoma



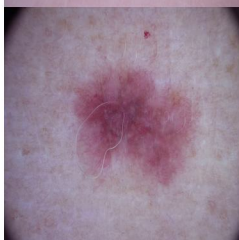

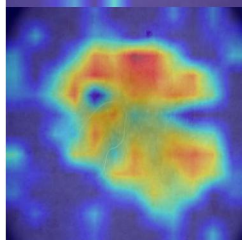

Melanocytic Nevus



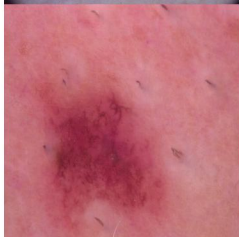

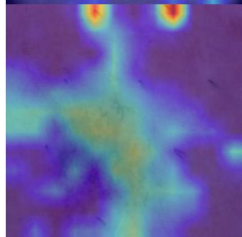

Vascular Lesions



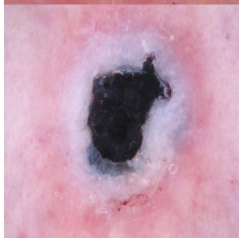

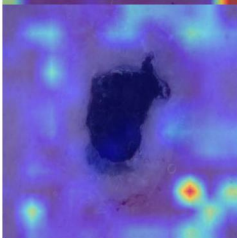

Origin

Grad-CAM
(MPSA)Grad-CAM
(Ours)