Actinic Keratoses



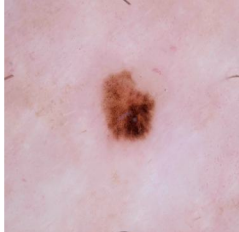

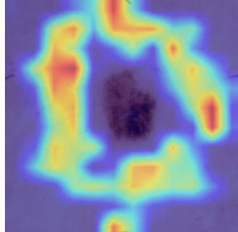

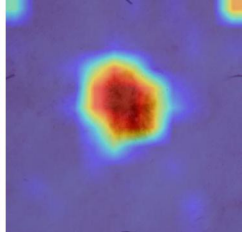

Basal Cell Carcinoma



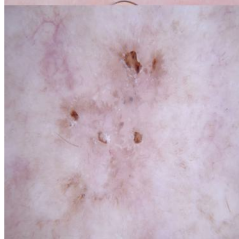

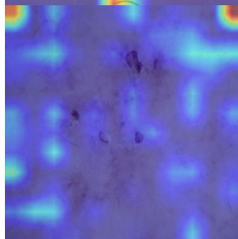

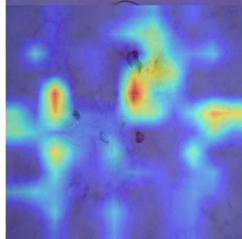

Benign Keratosis



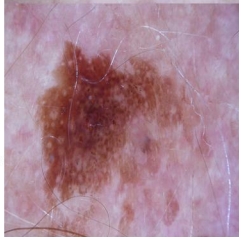

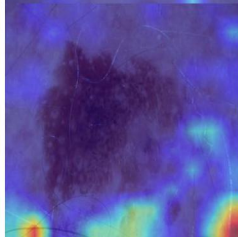

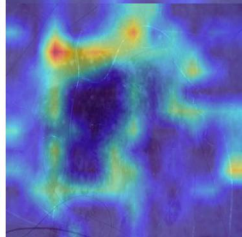

Dermatofibroma



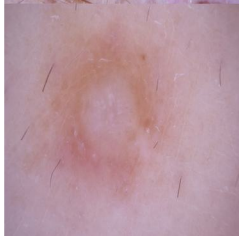

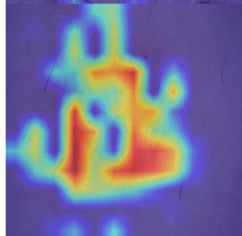

Melanoma



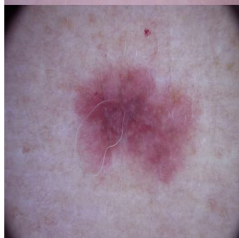

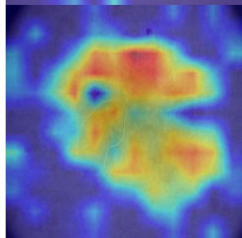

Melanocytic Nevus



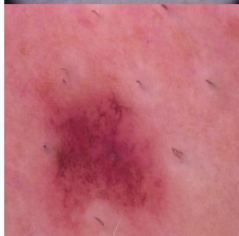

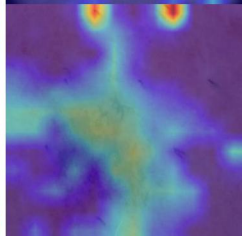

Vascular Lesions



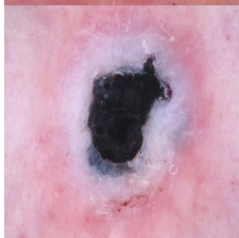

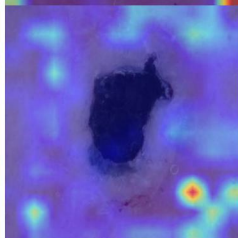

Origin

Grad-CAM
(MPSA)Grad-CAM
(Ours)