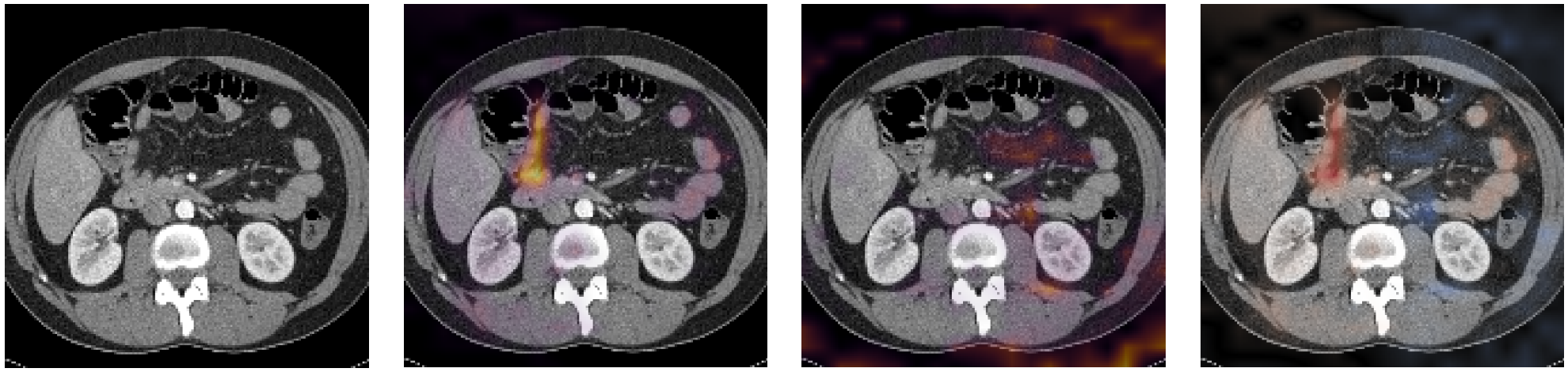
CT · WL 40 / WW 400

Predicted-class CAM
Reference-label discrepancy

Recorded-class CAM

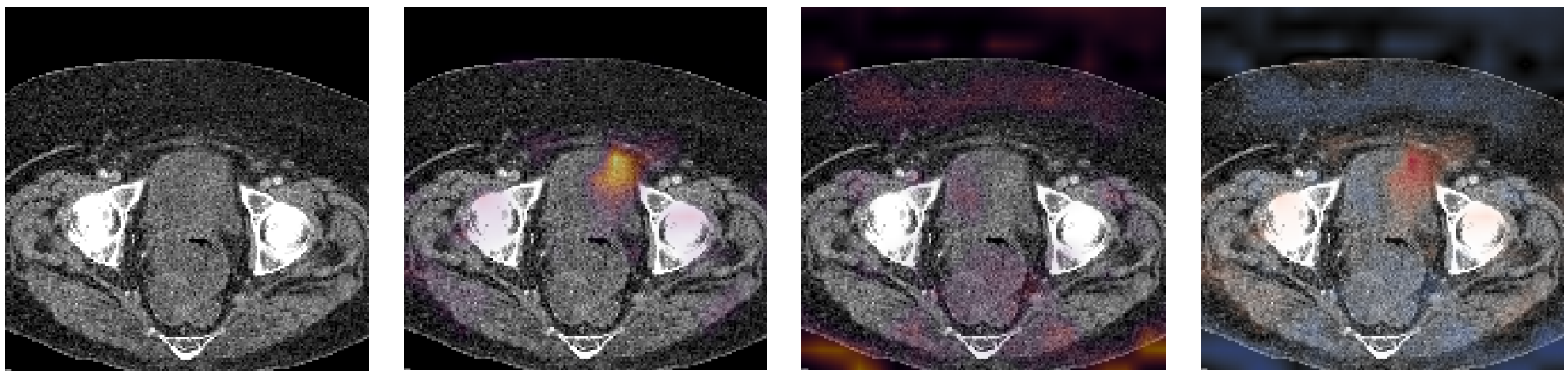
CAM contrast

R01
Recorded: Normal
Predicted: Appendicitis
p=0.999
Axial z=109



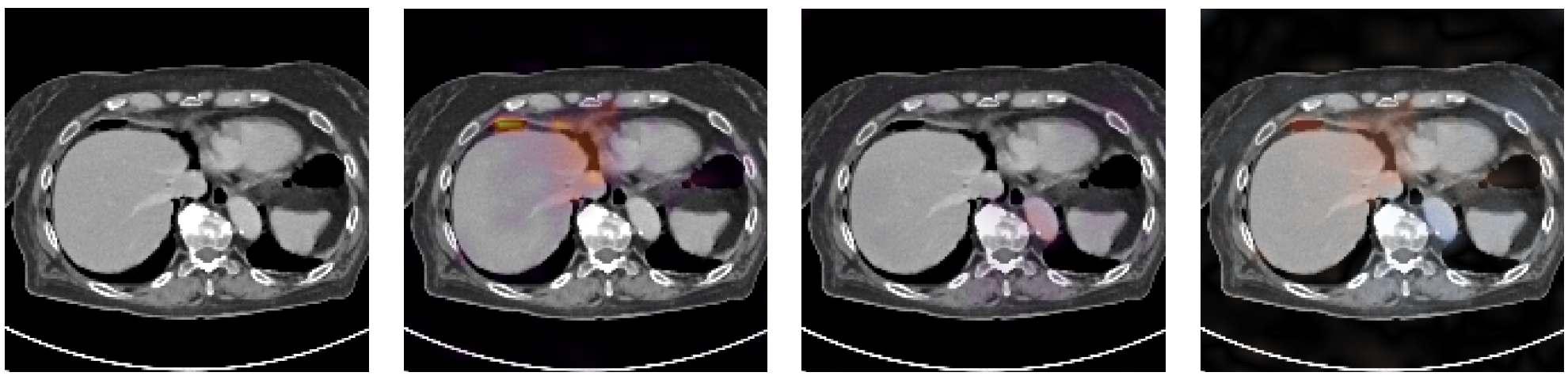
Confirmed model error

R13
Recorded: Normal
Predicted: Sigmoid
p=0.792
Axial z=9



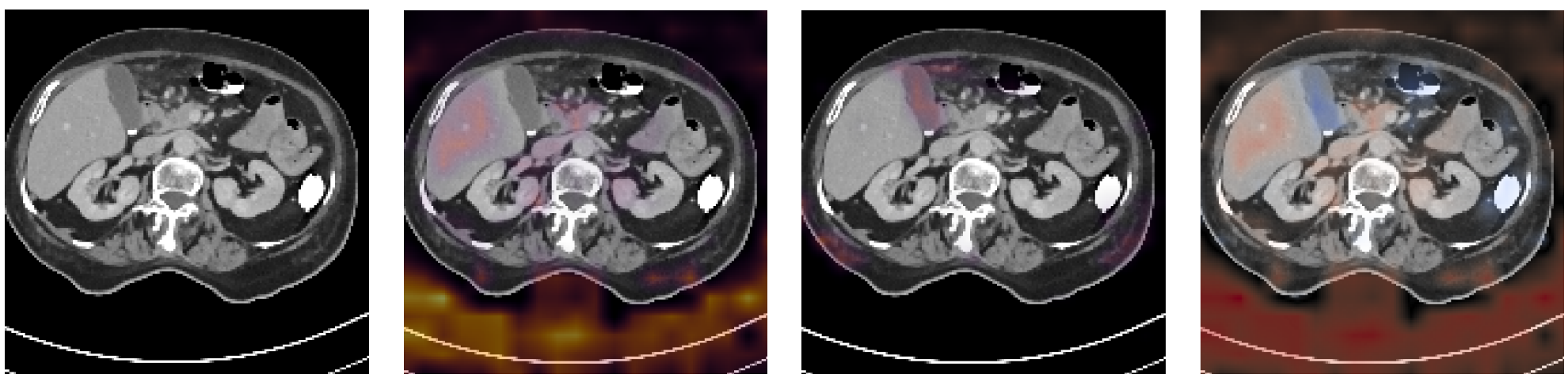
Overlapping target diagnoses

R08
Recorded: Sigmoid
Predicted: Perforation
p=0.893
Axial z=151



Confirmed model error

R14
Recorded: Perforation
Predicted: Normal
p=0.770
Axial z=126



Model-space LPS · 2 mm voxels · positive CAMs scaled independently 0–1
Contrast: blue = recorded class, red = predicted class. Planes at predicted-map maximum; no lesion annotation.