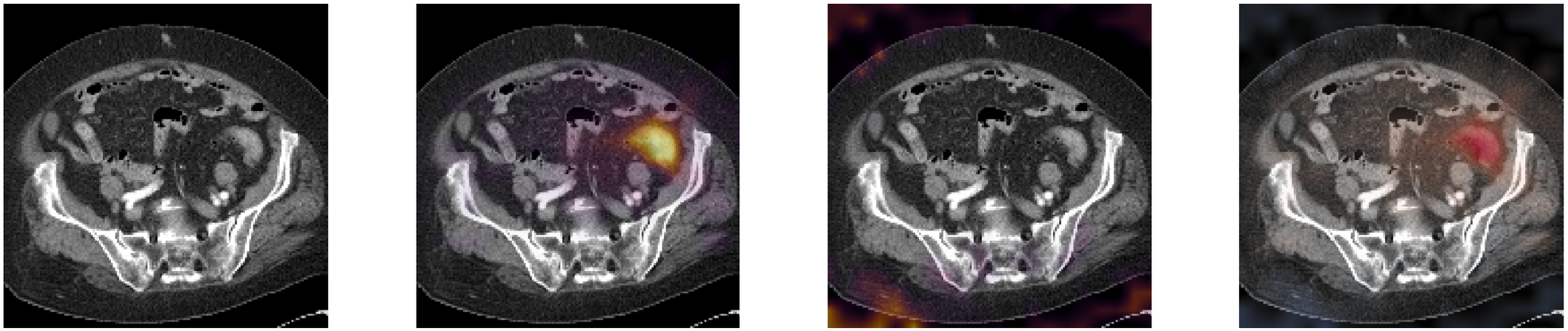
R18 · Recorded: Normal · Predicted: Sigmoid
p(predicted)=0.559 · p(recorded)=0.426 · Reference-label discrepancy

CT · WL 40 / WW 400
Axial · model index 50

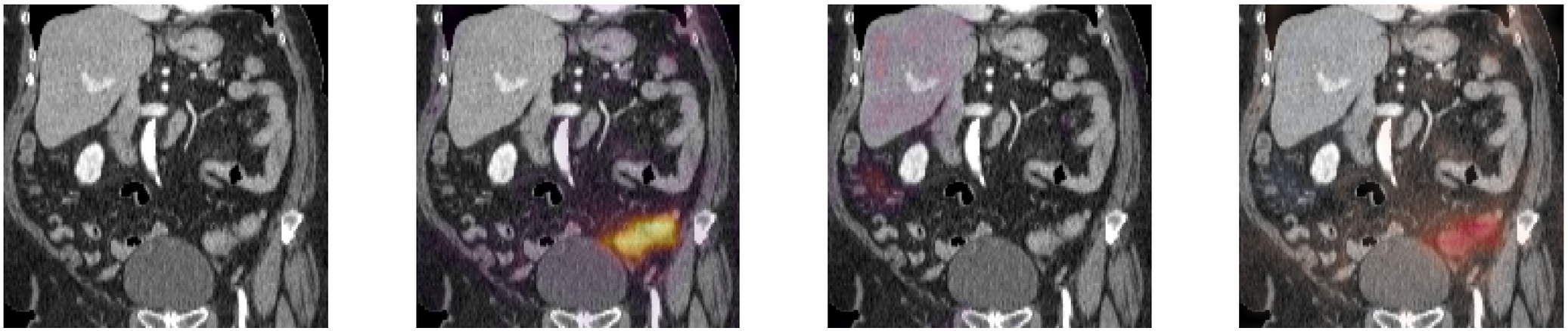
Predicted-class CAM

Recorded-class CAM

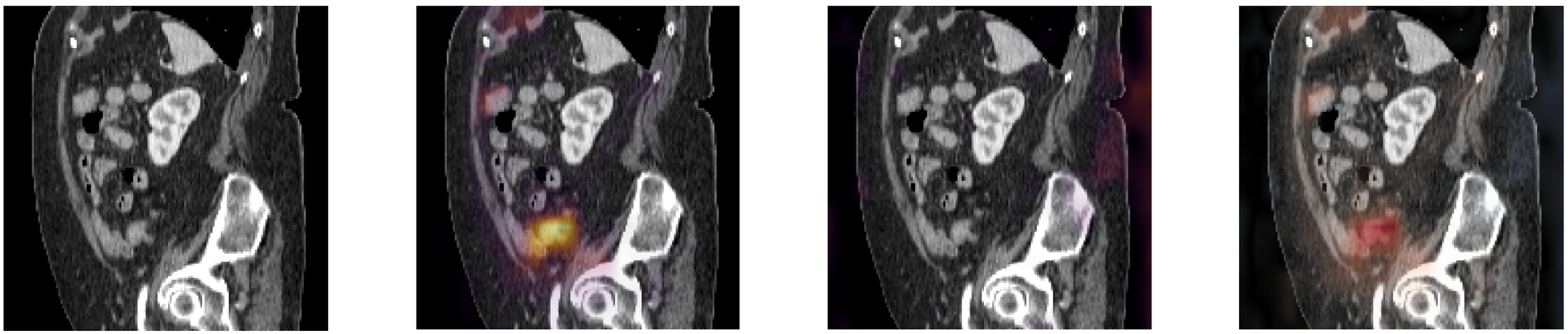
Signed CAM contrast



Coronal · model index 67



Sagittal · model index 117



LPS model space · 2 mm voxels · 16 mm native map grid · planes at predicted-map maximum
Positive scales independent: 0 (transparent) to 1 (yellow). Contrast: blue recorded / red predicted.
Cropped input and qualitative maps; no validated lesion localization.